

Axial (+3) Image



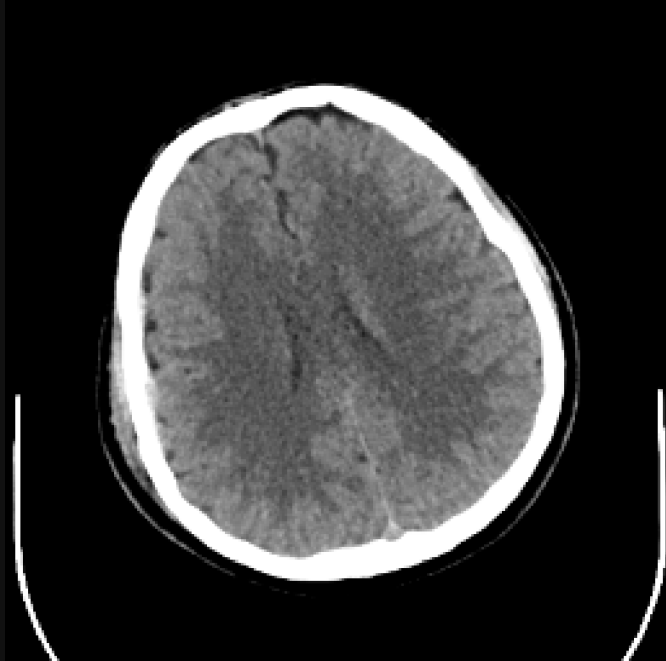

Axial (+3) Ground Truth



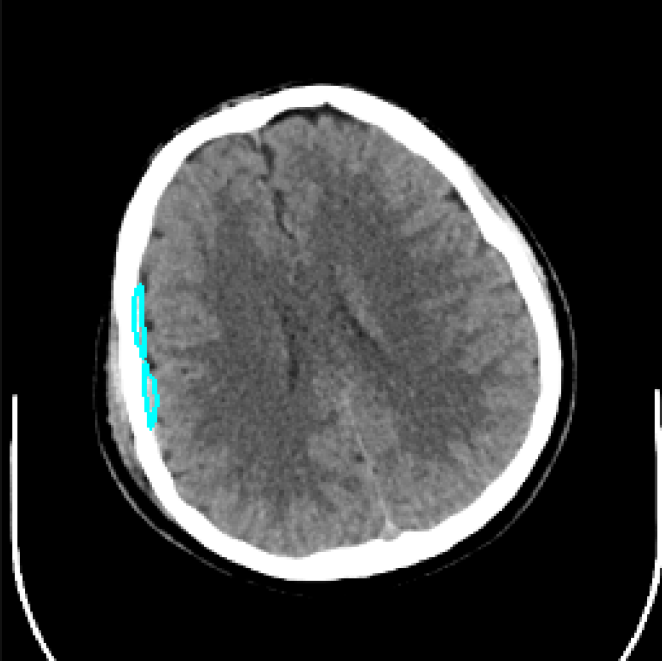

Axial (+3) Eval Composite



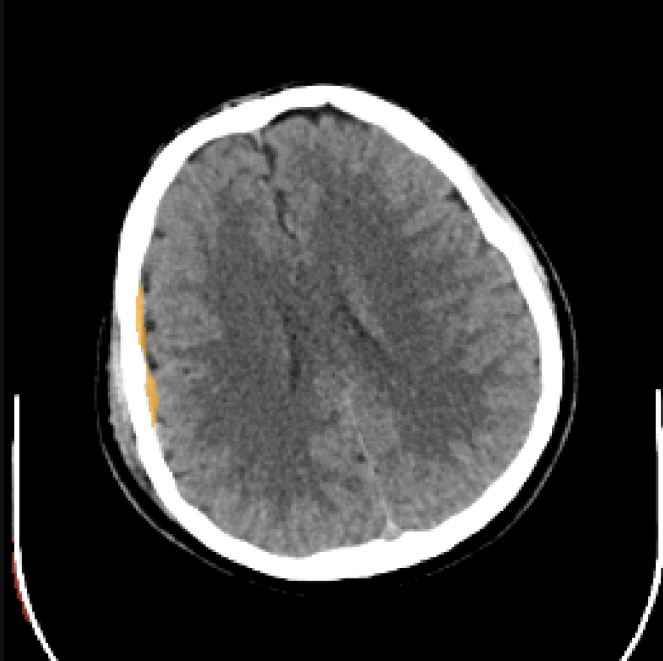

Patient: PHYSIO_0028
Dice: 0.0000 | IoU: 0.0000
Prec: 0.0000 | Rec: 0.0000 | Spec: 0.9998
TP:0 FP:721 FN:940 TN:4192643

GT Vol: 3.76 mL | Pred Vol: 2.88 mL
RVD: -23.3%
HD95: 111.05 mm | ASSD: 81.94 mm

Lesions GT/Pred: 1/5
Lesion Sens/Prec: 0.00/0.00

Optimal Thresh: 0.30 (Dice 0.0000)

Diagnosis:
Severe under-segmentation; missed significant hemorrhage volume.
Boundary distance is large (HD95=111.0mm), indicating localized regions of poor boundary agreement even where bulk overlap looks fine.

False Positive
False Negative
Ground Truth

Axial (Center) Image



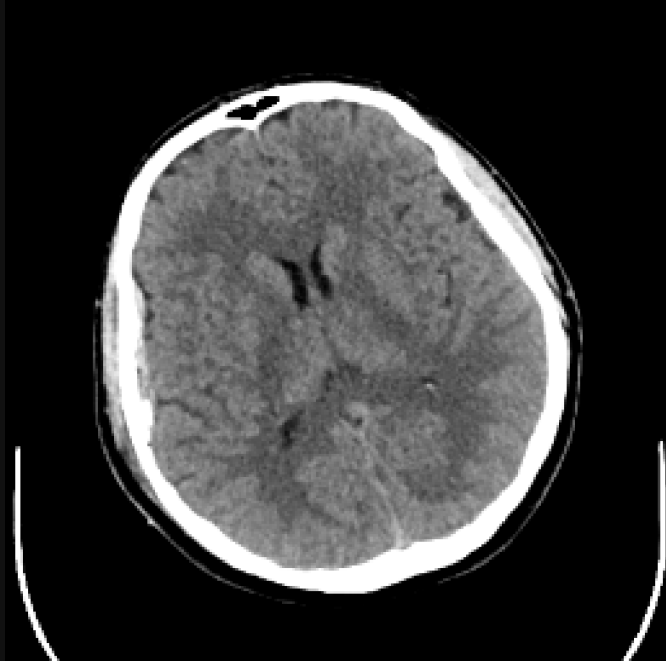

Axial (Center) Ground Truth



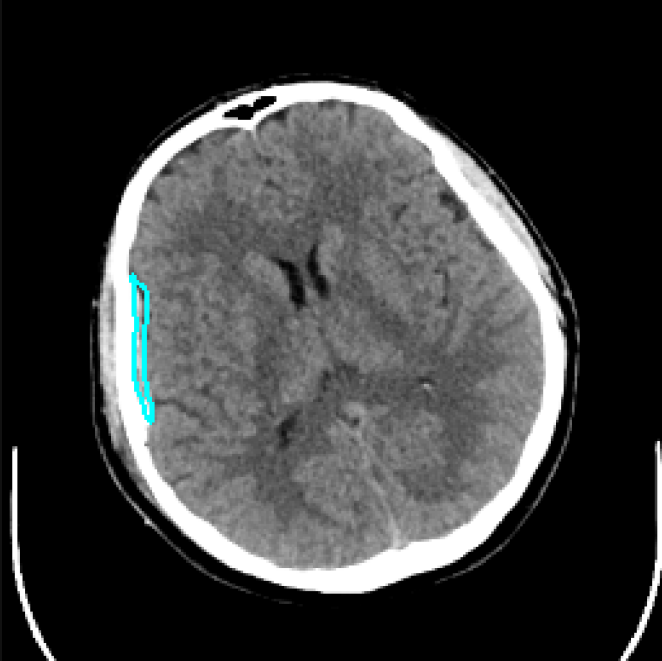

Axial (Center) Eval Composite



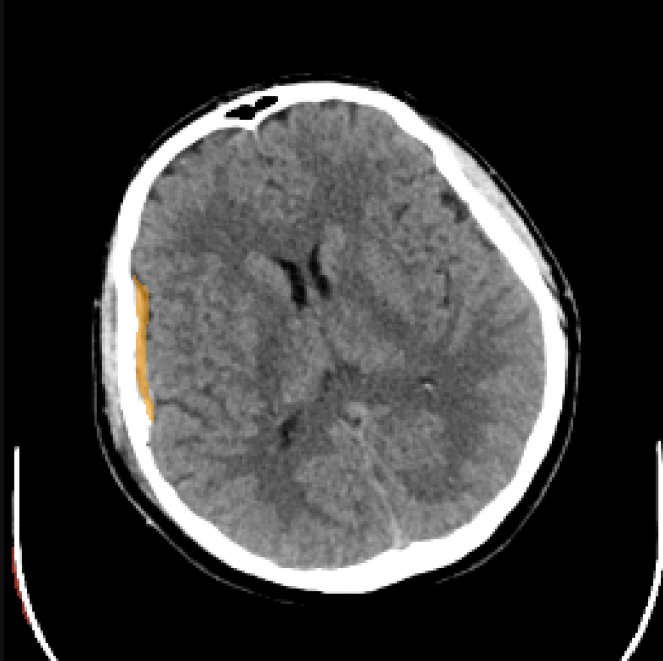

Axial (-3) Image



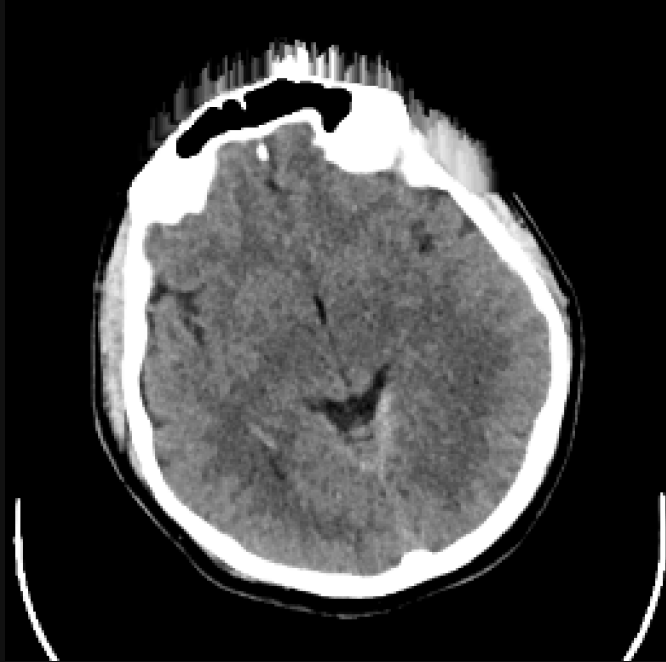

Axial (-3) Ground Truth



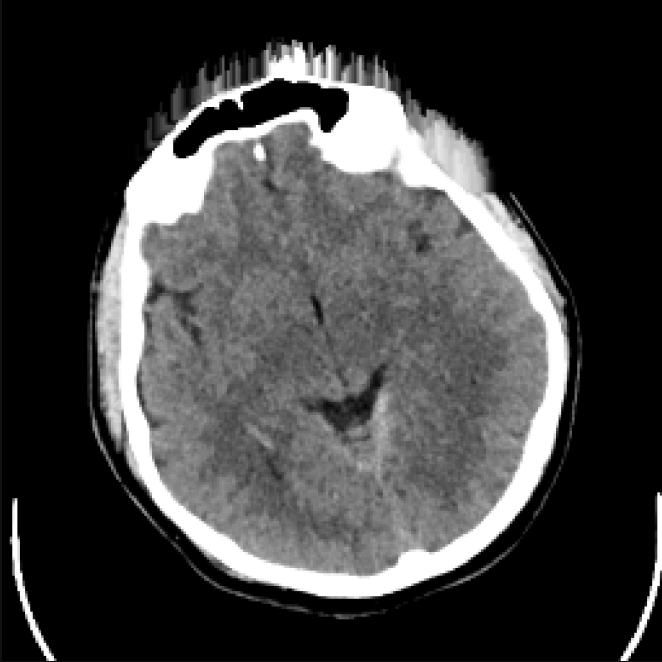

Axial (-3) Eval Composite

