

Axial (+3) Image



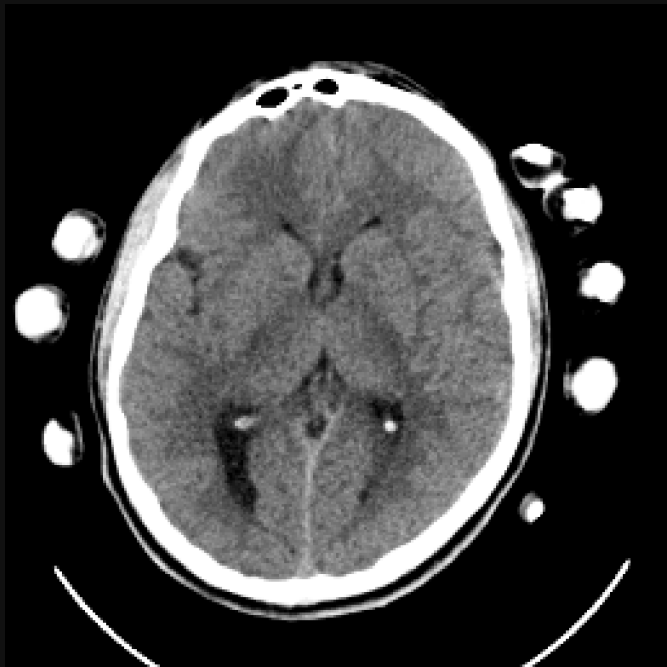

Axial (+3) Ground Truth



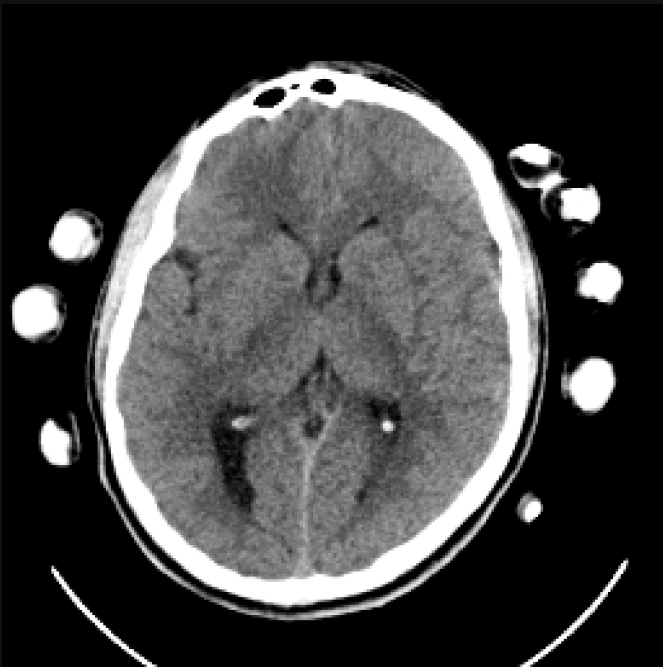

Axial (+3) Eval Composite



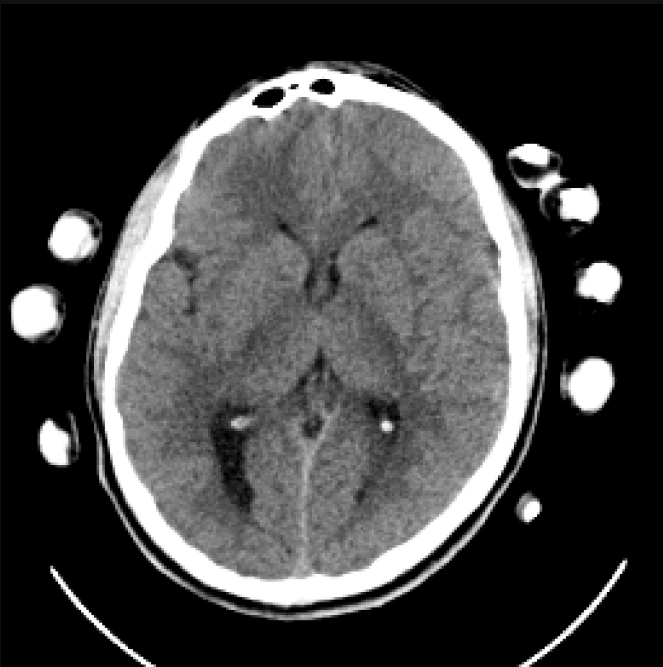

Patient: PHYSIO_0029
Dice: 0.0000 | IoU: 0.0000
Prec: 0.0000 | Rec: 0.0000 | Spec: 0.9993
TP:0 FP:2904 FN:1004 TN:4190396

GT Vol: 4.02 mL | Pred Vol: 11.62 mL
RVD: +189.2%
HD95: 96.03 mm | ASSD: 77.38 mm

Lesions GT/Pred: 1/5
Lesion Sens/Prec: 0.00/0.00

Optimal Thresh: 0.30 (Dice 0.0000)

Diagnosis:
Severe over-segmentation; spurious false-positive clusters present.
Boundary distance is large (HD95=96.0mm), indicating localized regions of
severe false-positive segmentation even where bulk overlap looks fine.

True Positive
False Positive
False Negative
Ground Truth

Axial (Center) Image



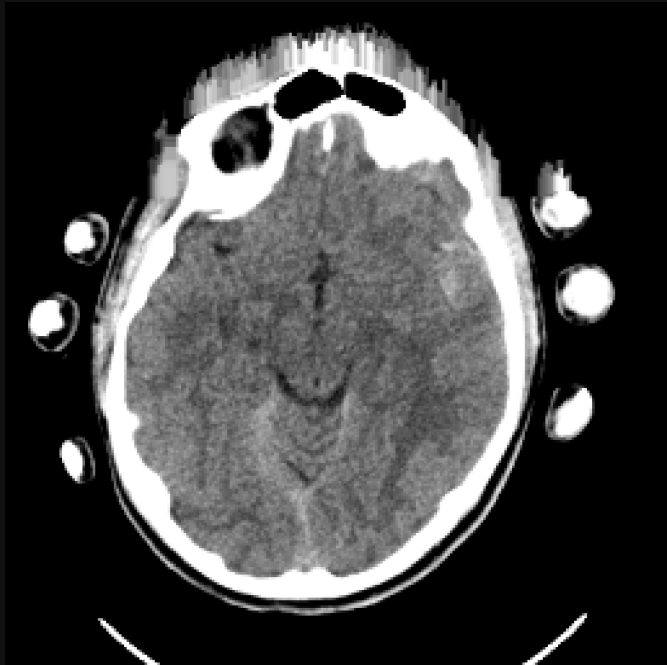

Axial (Center) Ground Truth



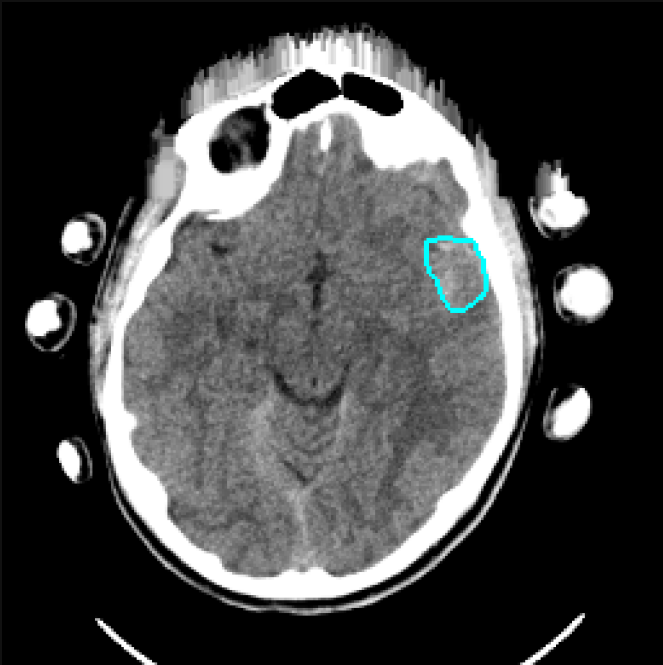

Axial (Center) Eval Composite



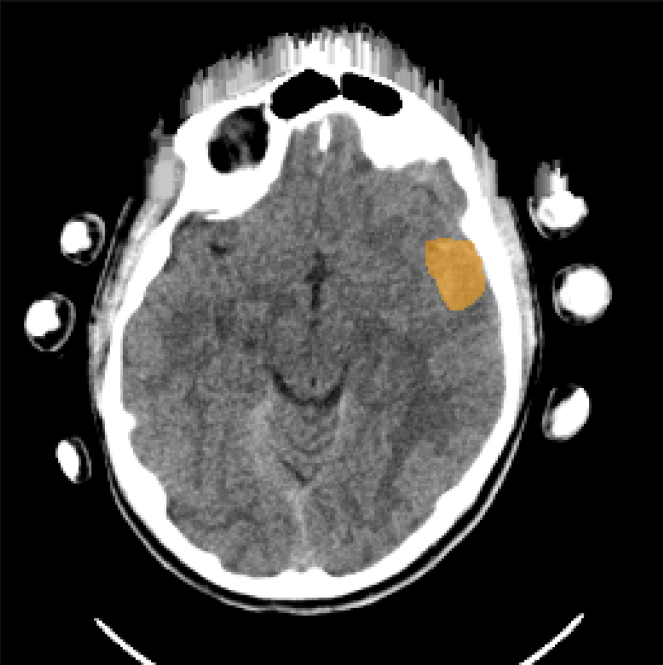

Axial (-3) Image



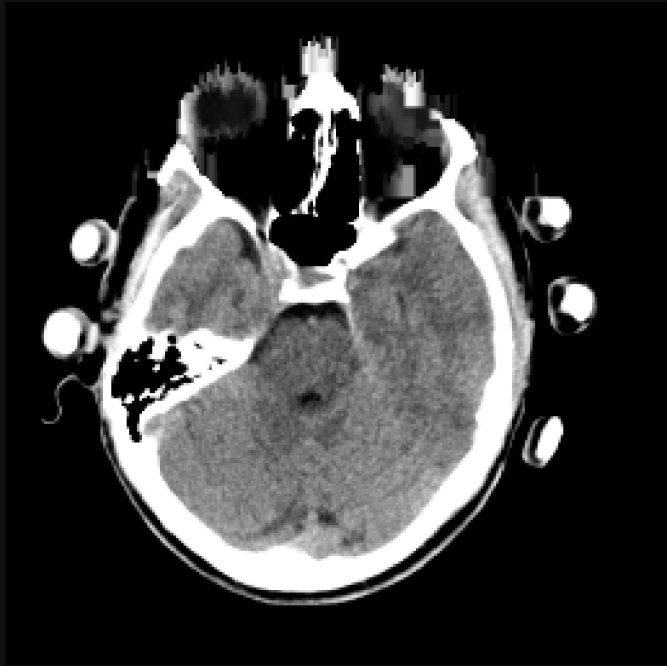

Axial (-3) Ground Truth



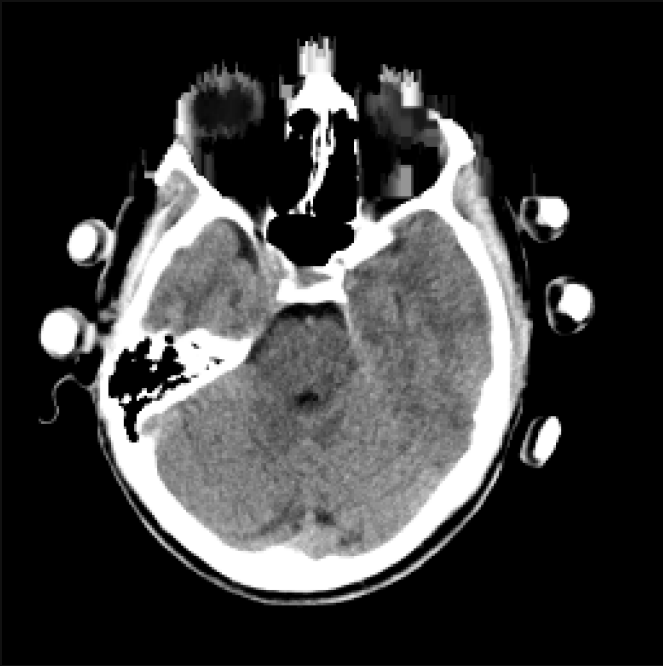

Axial (-3) Eval Composite

