Axial (+3) Image



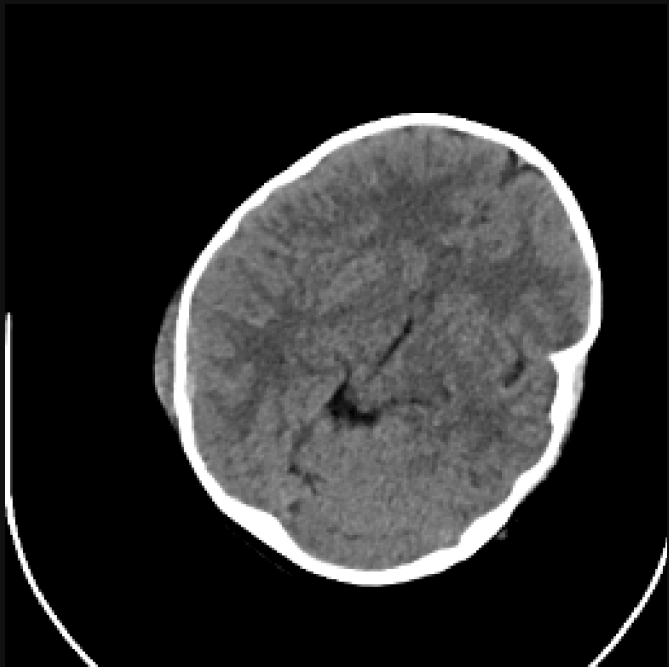

Axial (+3) Ground Truth



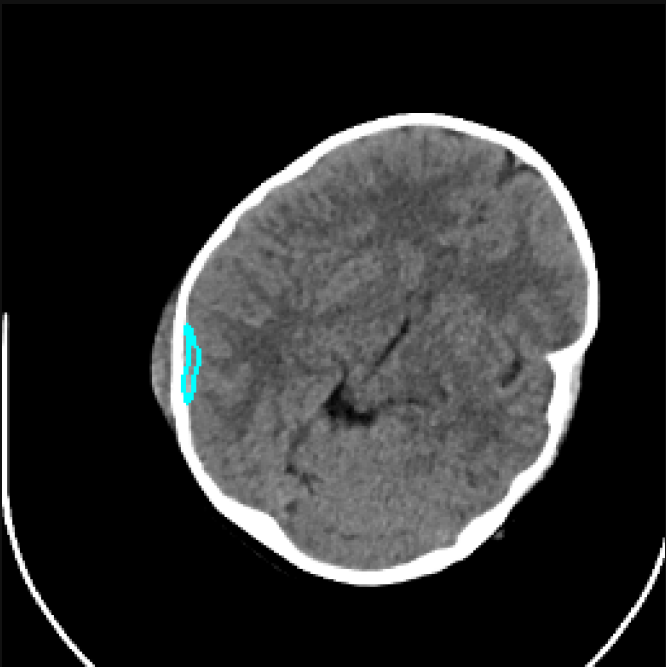

Axial (+3) Eval Composite



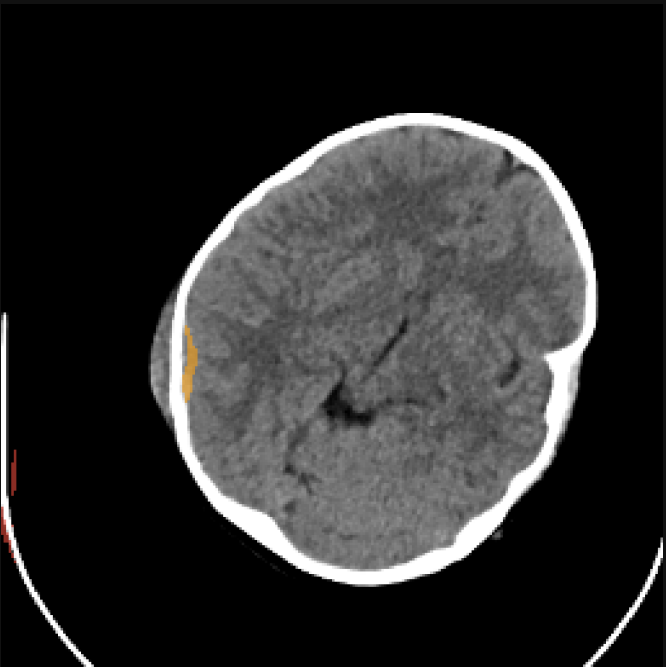

Patient: PHYSIO_0031
Dice: 0.0000 | IoU: 0.0000
Prec: 0.0000 | Rec: 0.0000 | Spec: 0.9990
TP:0 FP:4010 FN:842 TN:4189452

GT Vol: 3.11 mL | Pred Vol: 14.81 mL
RVD: +376.2%
HD95: 109.05 mm | ASSD: 86.83 mm

Lesions GT/Pred: 1/11
Lesion Sens/Prec: 0.00/0.00

Optimal Thresh: 0.30 (Dice 0.0000)

Diagnosis:
Severe over-segmentation; spurious false-positive clusters present.
Boundary distance is large (HD95=109.1mm), indicating localized regions of poor boundary agreement even where bulk overlap looks fine.

Legend:
False Positive
False Negative
Ground Truth

Axial (Center) Image



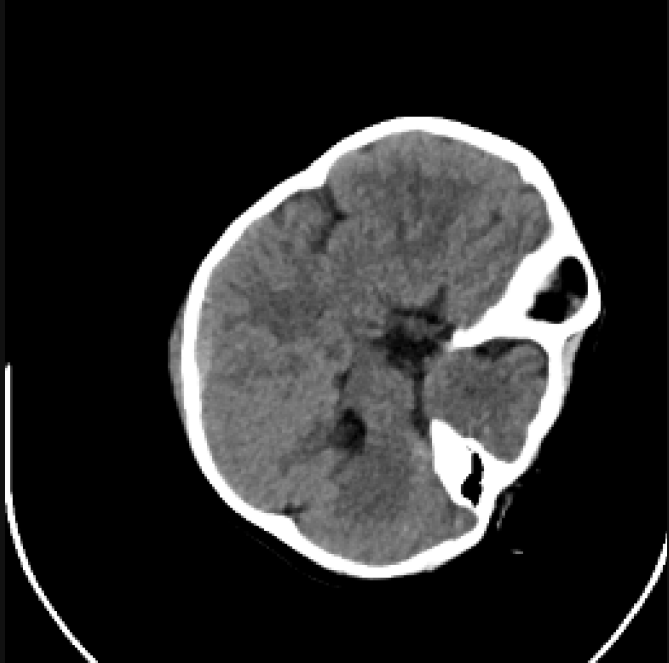

Axial (Center) Ground Truth



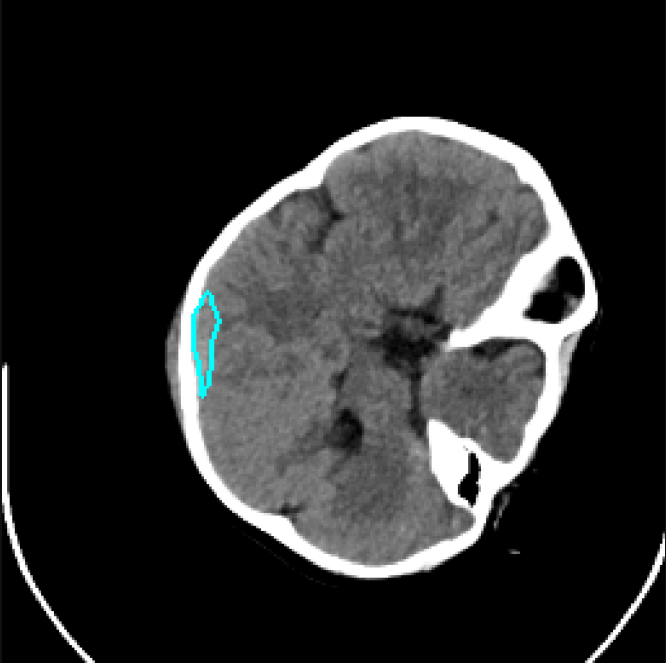

Axial (Center) Eval Composite



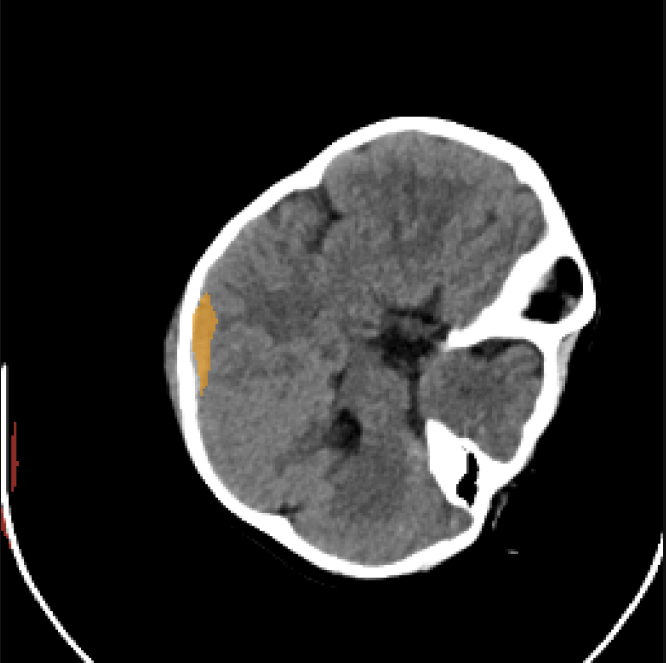

Axial (-3) Image



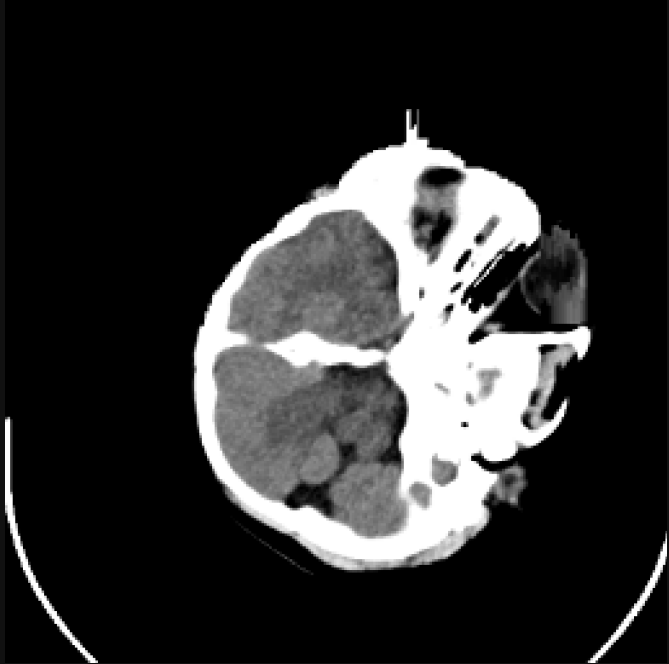

Axial (-3) Ground Truth



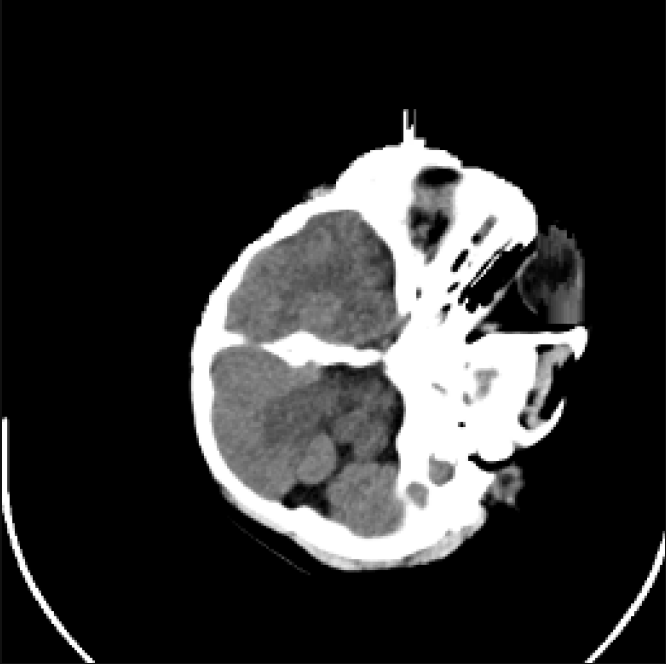

Axial (-3) Eval Composite

