Axial (+3) Image



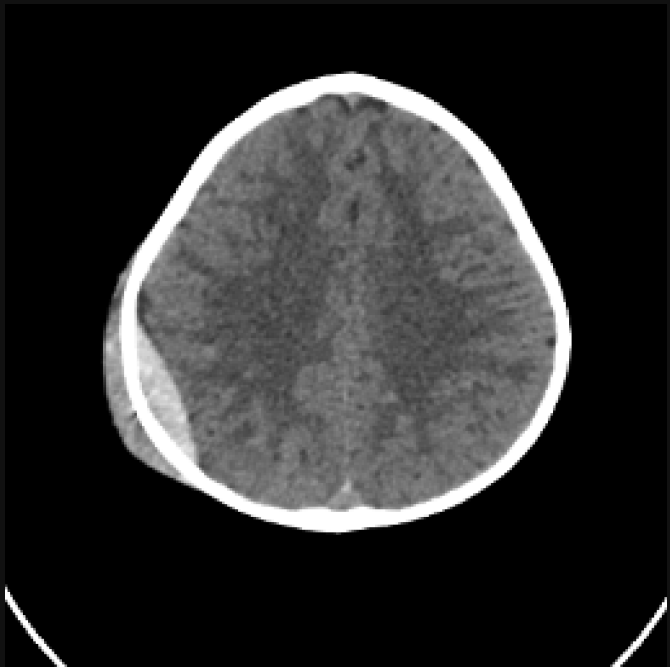

Axial (+3) Ground Truth



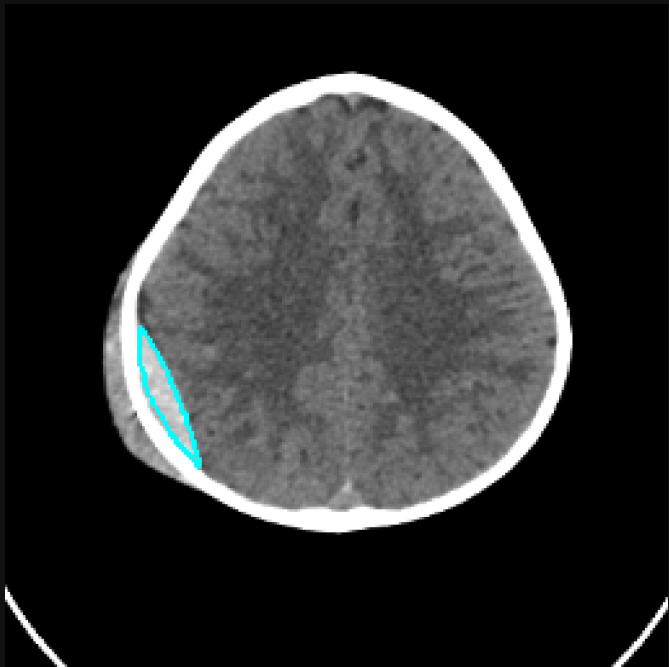

Axial (+3) Eval Composite



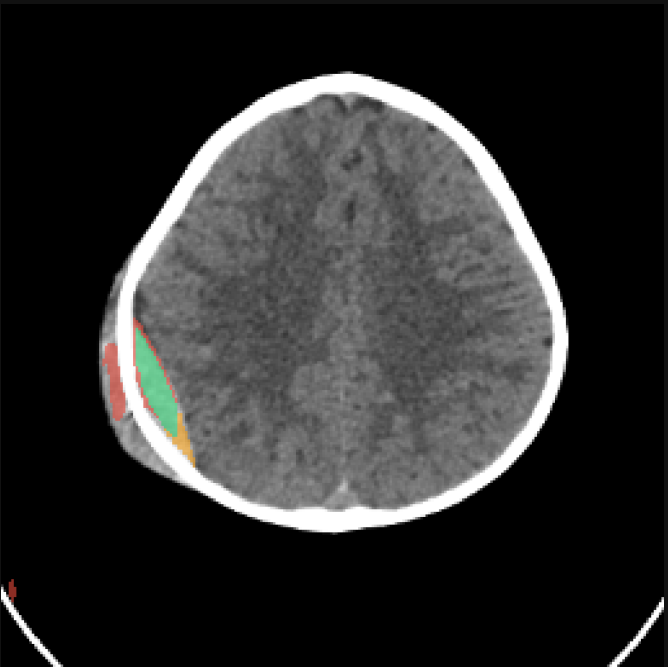

Patient: PHYSIO_0032
Dice: 0.6443 | IoU: 0.4752
Prec: 0.5122 | Rec: 0.8680 | Spec: 0.9991
TP:4143 FP:3945 FN:630 TN:4185586

GT Vol: 14.57 mL | Pred Vol: 24.68 mL
RVD: +69.5%
HD95: 79.12 mm | ASSD: 18.37 mm

Lesions GT/Pred: 1/5
Lesion Sens/Prec: 1.00/0.20

Optimal Thresh: 0.70 (Dice 0.6719)

Diagnosis:
Tendency toward over-segmentation and false-positive boundaries.
Boundary distance is large (HD95=79.1mm), indicating localized regions of
sub-optimal performance even where bulk overlap looks fine.

- True Positive
- False Positive
- False Negative
- Ground Truth

Axial (Center) Image



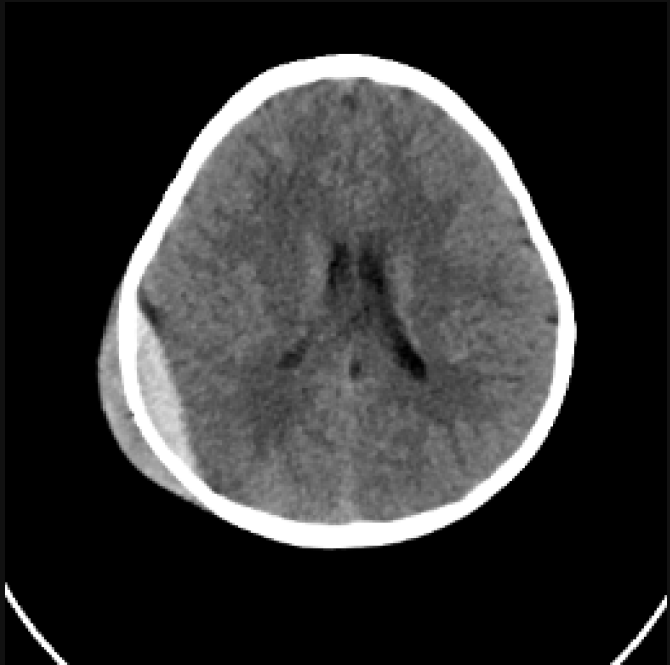

Axial (Center) Ground Truth



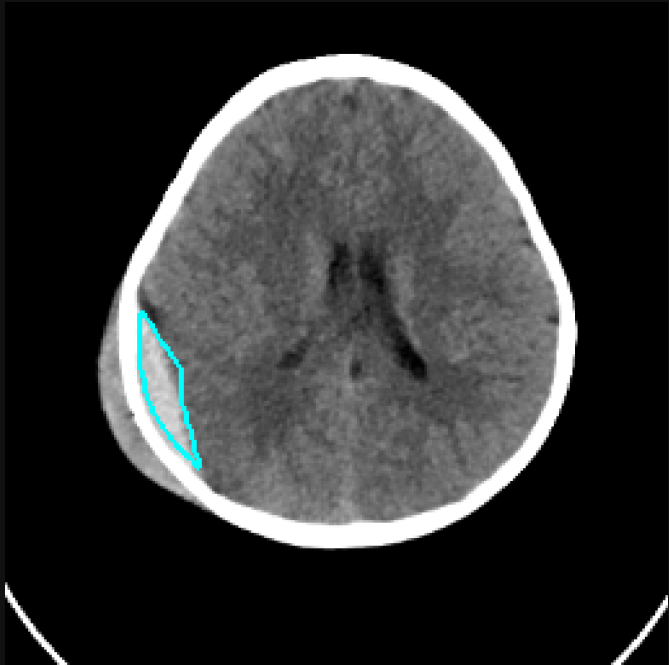

Axial (Center) Eval Composite



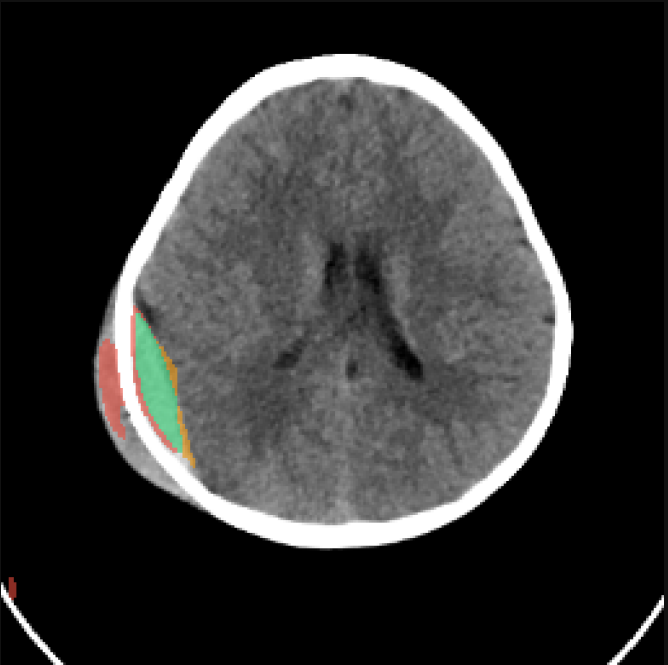

Axial (-3) Image



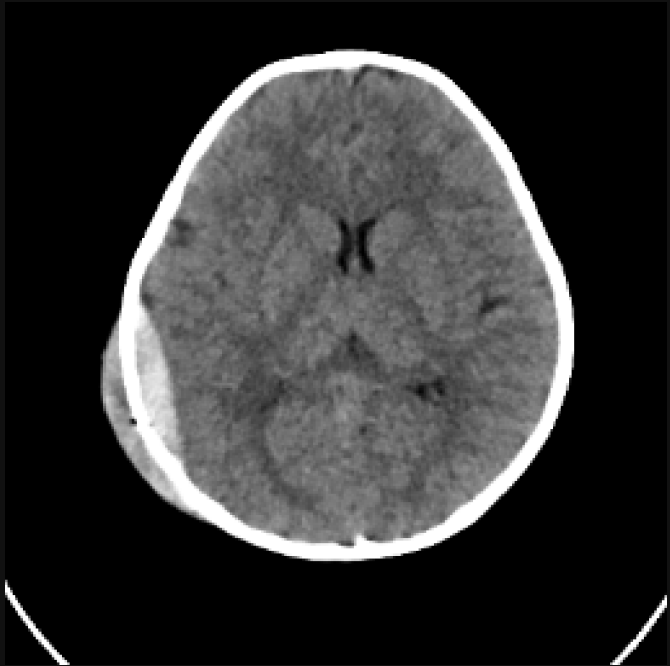

Axial (-3) Ground Truth



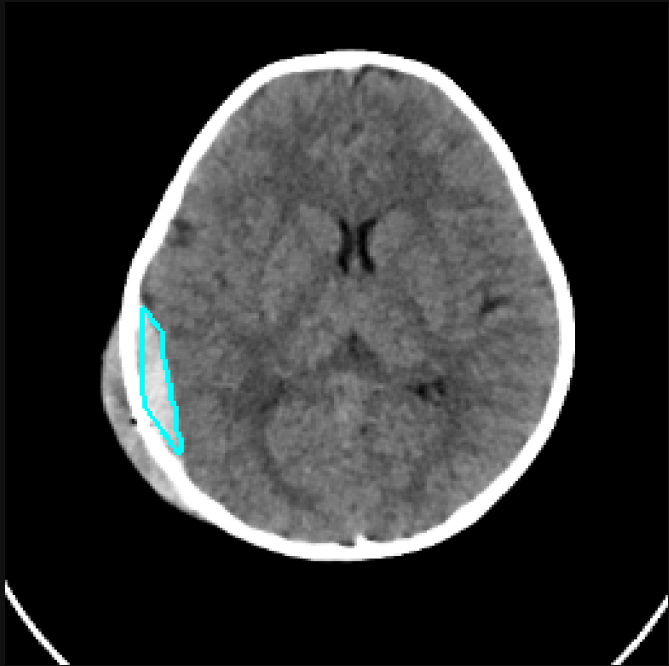

Axial (-3) Eval Composite

