

Axial (+3) Image



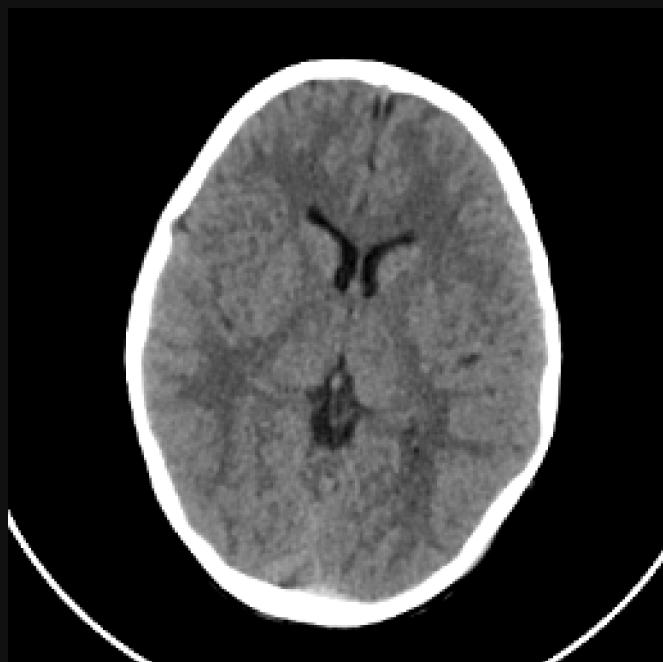

Axial (+3) Ground Truth



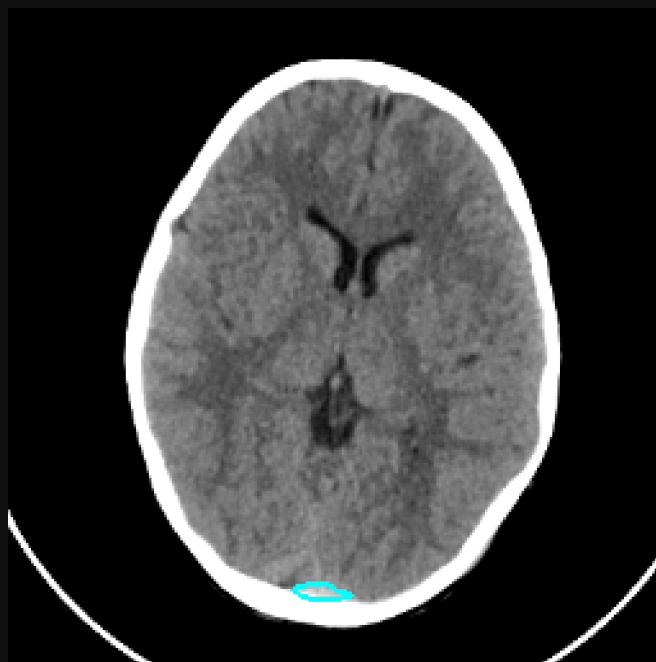

Axial (+3) Eval Composite



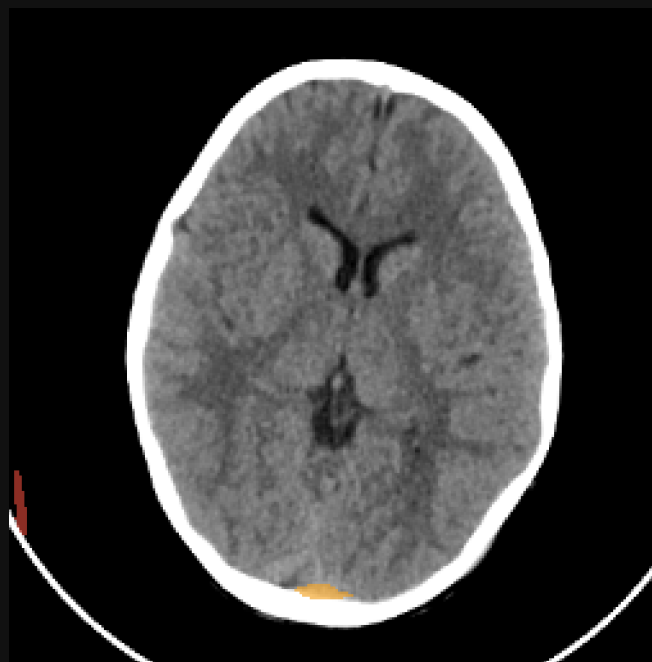

Patient: PHYSIO_0035
Dice: 0.0000 | IoU: 0.0000
Prec: 0.0000 | Rec: 0.0000 | Spec: 0.9994
TP:0 FP:2434 FN:793 TN:4191077

GT Vol: 2.42 mL | Pred Vol: 7.43 mL
RVD: +206.9%
HD95: 129.69 mm | ASSD: 88.74 mm

Lesions GT/Pred: 2/2
Lesion Sens/Prec: 0.00/0.00

Optimal Thresh: 0.30 (Dice 0.0000)

Diagnosis:
Severe over-segmentation; spurious false-positive clusters present.
Main force-positive missed 2 of 2 distinct hemorrhage foci entirely, despite
contrast-level overlap on the detected ones. Boundary distance is
large (HD95 = 129.7mm), indicating localized regions of substantial
disagreement even where bulk overlap looks fine.

Axial (Center) Image



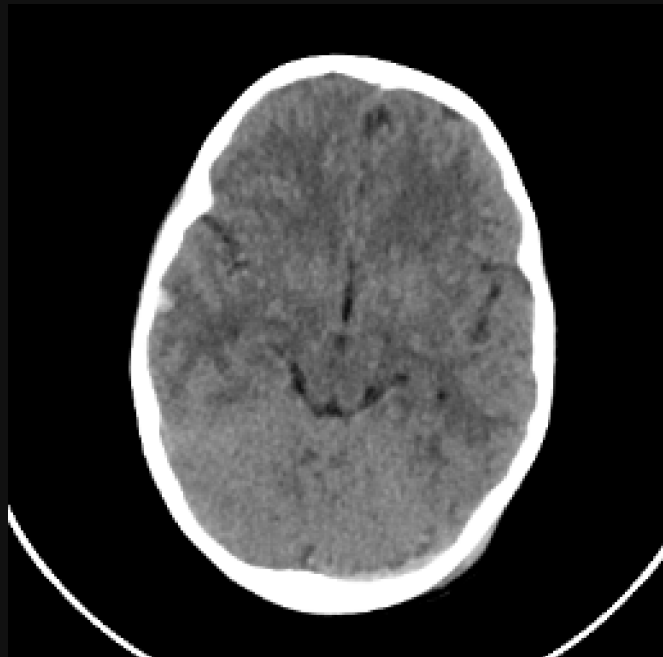

Axial (Center) Ground Truth



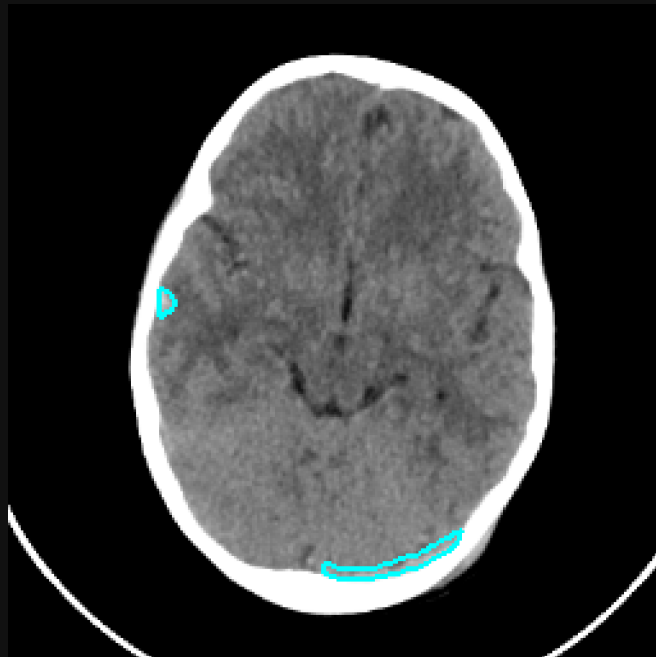

Axial (Center) Eval Composite



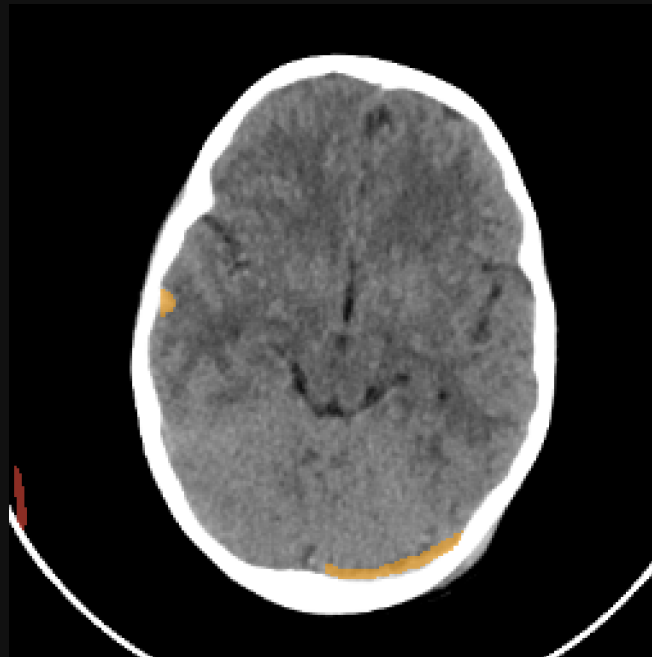

Axial (-3) Image



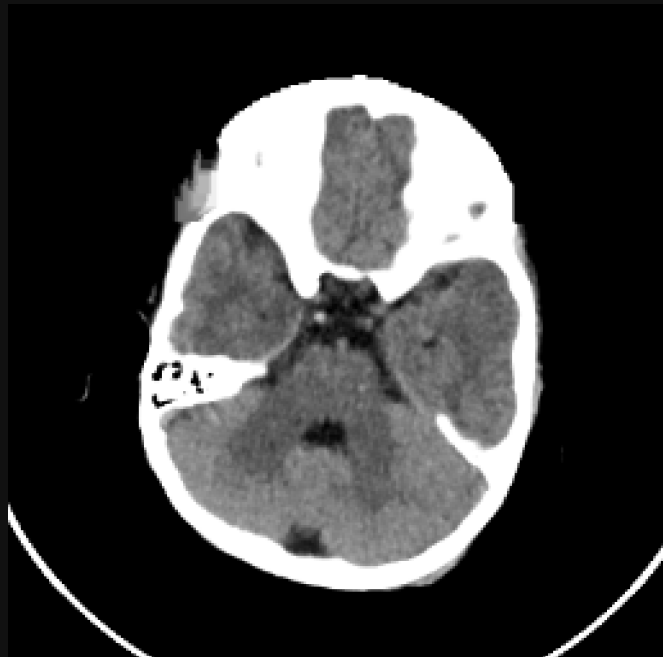

Axial (-3) Ground Truth



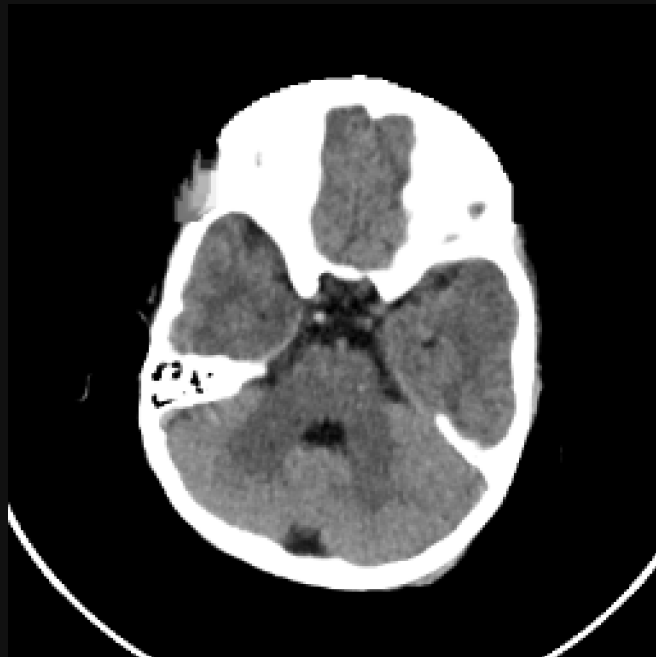

Axial (-3) Eval Composite

