Axial (+3) Image



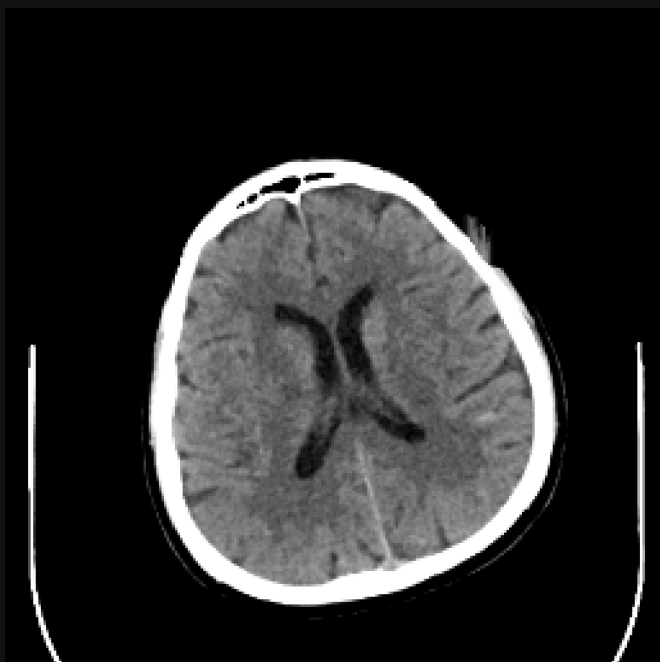

Axial (+3) Ground Truth



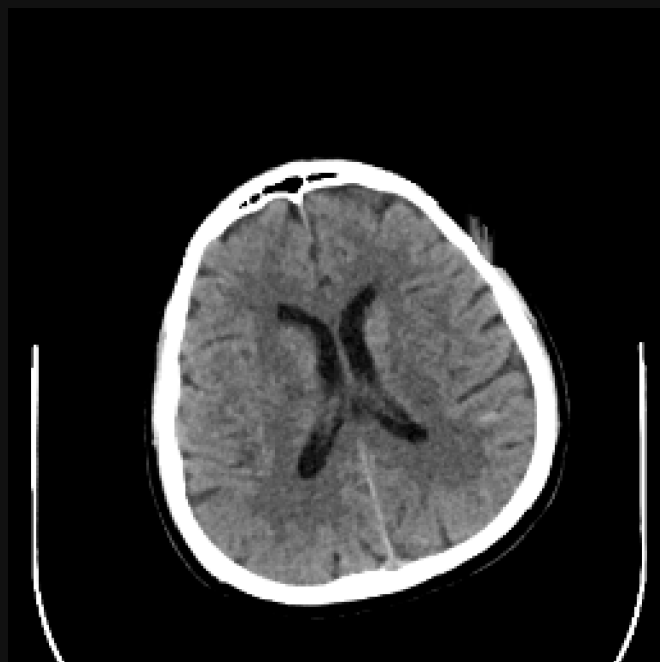

Axial (+3) Eval Composite



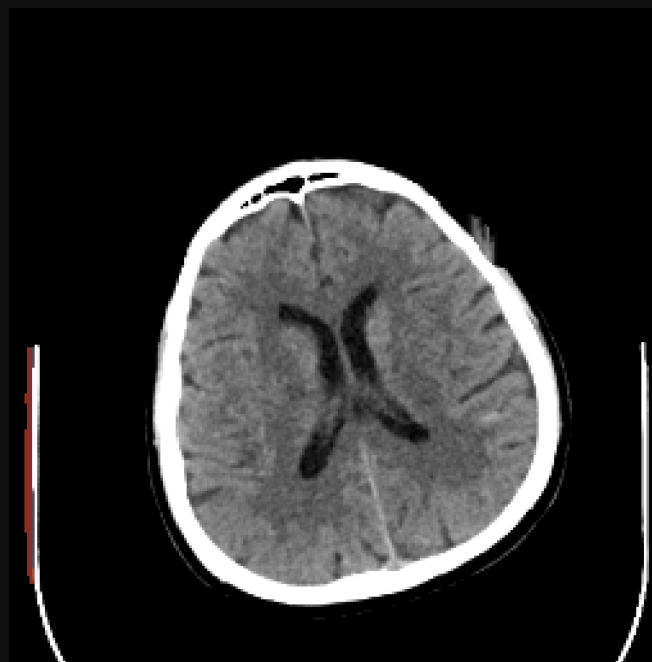

Patient: PHYSIO_0036
Dice: 0.0000 | IoU: 0.0000
Prec: 0.0000 | Rec: 0.0000 | Spec: 0.9984
TP:0 FP:6545 FN:1475 TN:4186284

GT Vol: 6.48 mL | Pred Vol: 28.76 mL
RVD: +343.7%
HD95: 141.29 mm | ASSD: 108.91 mm

Lesions GT/Pred: 2/3
Lesion Sens/Prec: 0.00/0.00

Optimal Thresh: 0.30 (Dice 0.0000)

Diagnosis:
Severe over-segmentation; spurious false-positive clusters present.
Main force-positive missed 2 of 2 distinct hemorrhage foci entirely, despite
contrast-level overlap on the detected ones. Boundary distance is
large (HD95=141.3mm), indicating localized regions of substantial
disagreement even where bulk overlap looks fine.

Axial (Center) Image



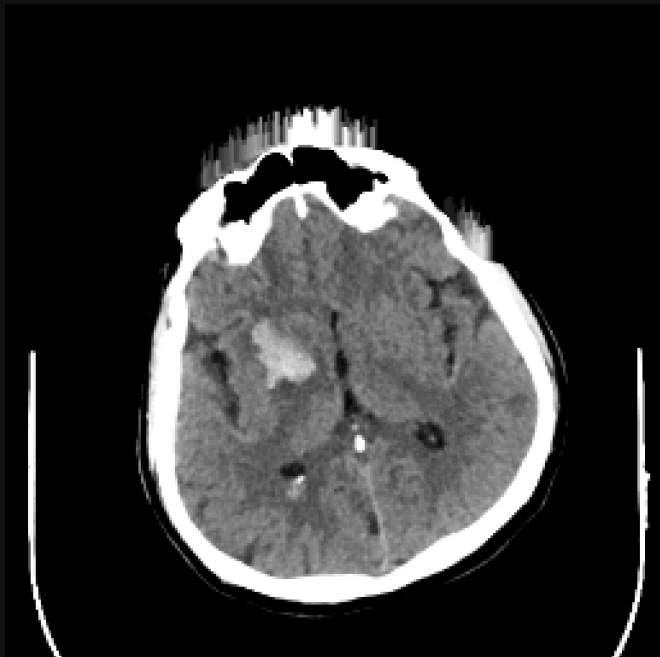

Axial (Center) Ground Truth



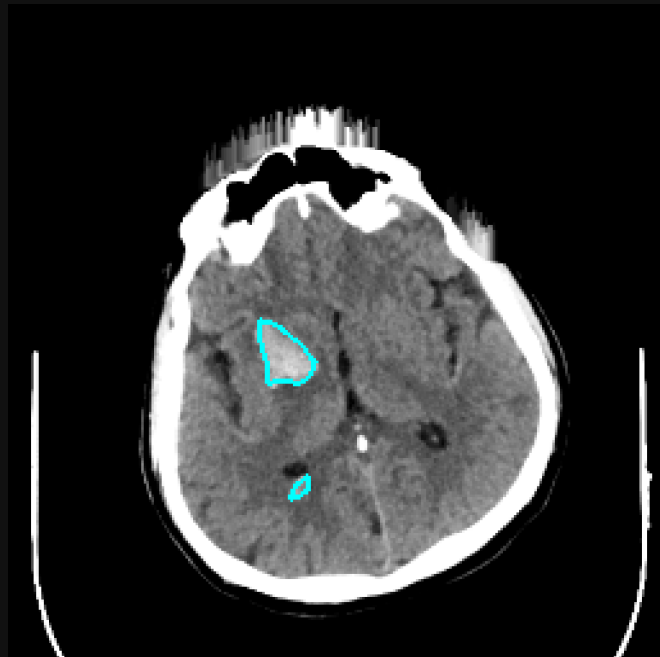

Axial (Center) Eval Composite



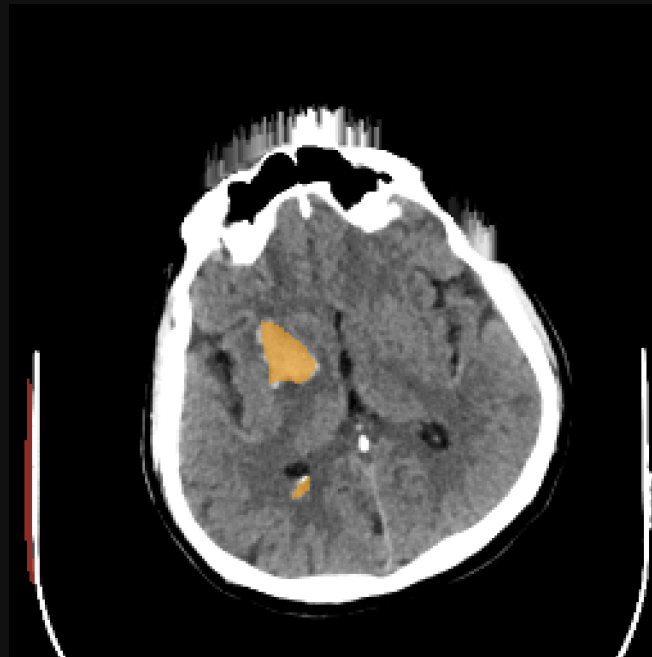

Axial (-3) Image



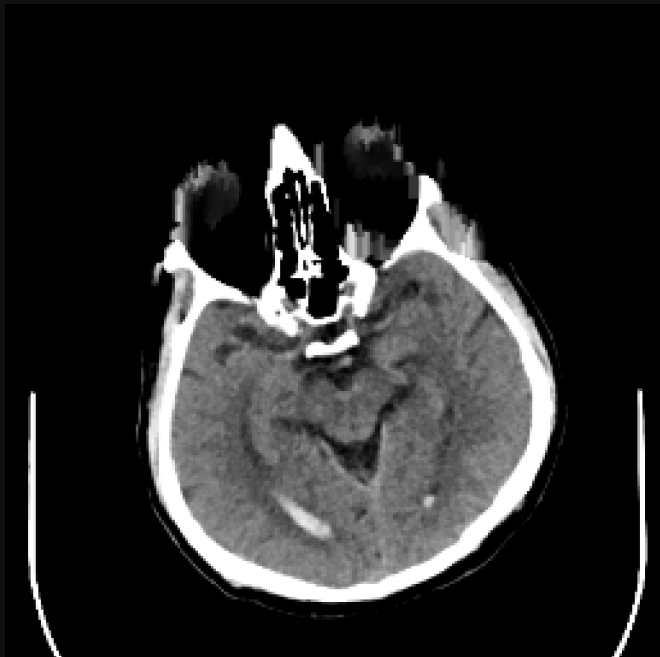

Axial (-3) Ground Truth



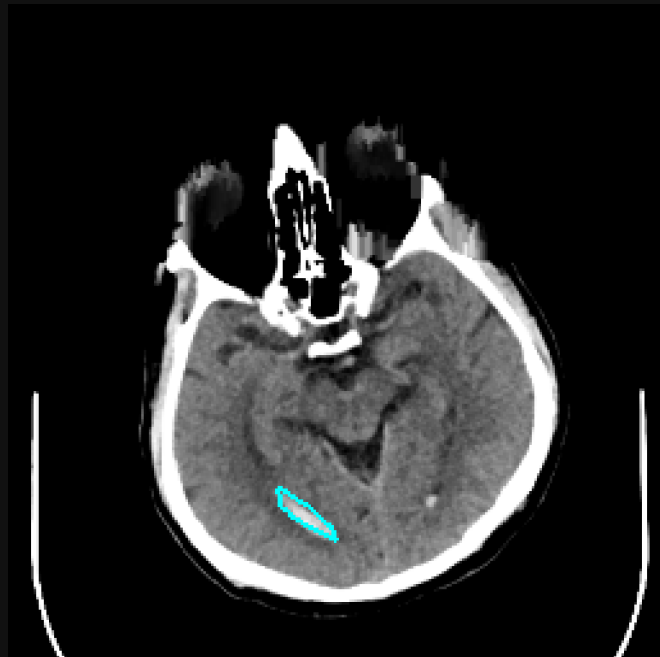

Axial (-3) Eval Composite

