

Axial (+3) Image



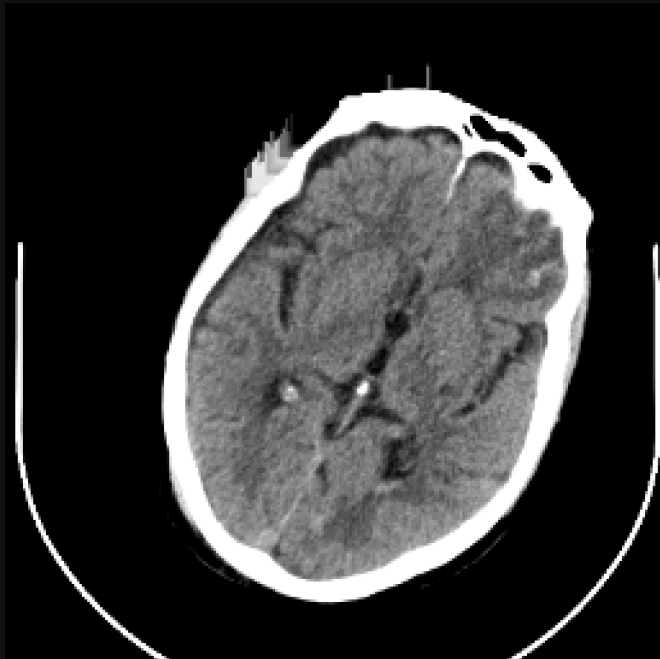

Axial (+3) Ground Truth



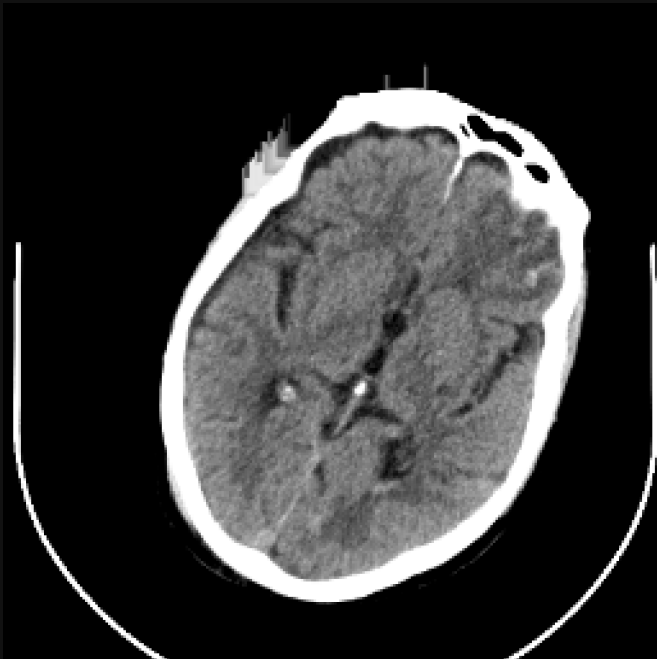

Axial (+3) Eval Composite



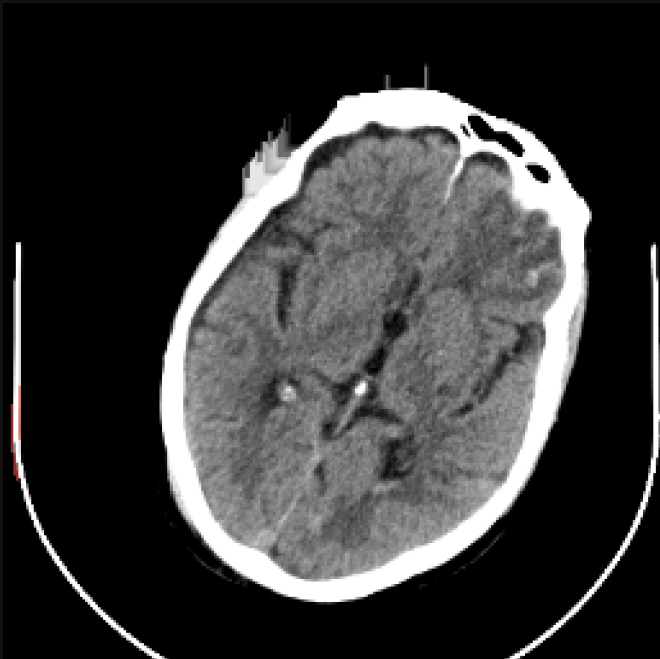

Patient: PHYSIO_0037
Dice: 0.0000 | IoU: 0.0000
Prec: 0.0000 | Rec: 0.0000 | Spec: 0.9997
TP:0 FP:1153 FN:2249 TN:4190902

GT Vol: 9.00 mL | Pred Vol: 4.61 mL
RVD: -48.7%
HD95: 179.17 mm | ASSD: 110.09 mm

Lesions GT/Pred: 9/10
Lesion Sens/Prec: 0.00/0.00

Optimal Thresh: 0.30 (Dice 0.0000)

Diagnosis:
Severe under-segmentation; missed significant hemorrhage volume.
Multi-focal case: missed 9 of 9 distinct hemorrhage foci entirely, despite
distant pixel-level overlap on the detected ones. Boundary distance is
large (HD95=179.2mm), indicating localized regions of substantial
disagreement even where bulk overlap looks fine.

Legend:
True Positive
False Positive
False Negative
Ground Truth

Axial (Center) Image



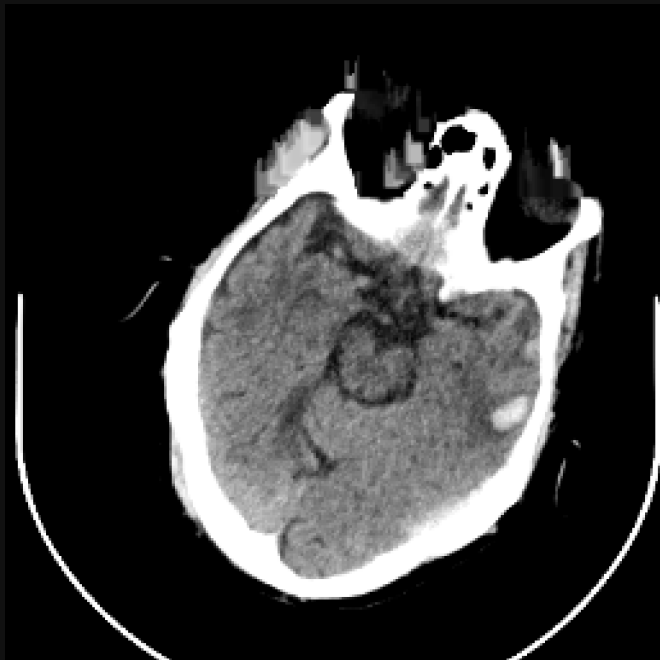

Axial (Center) Ground Truth



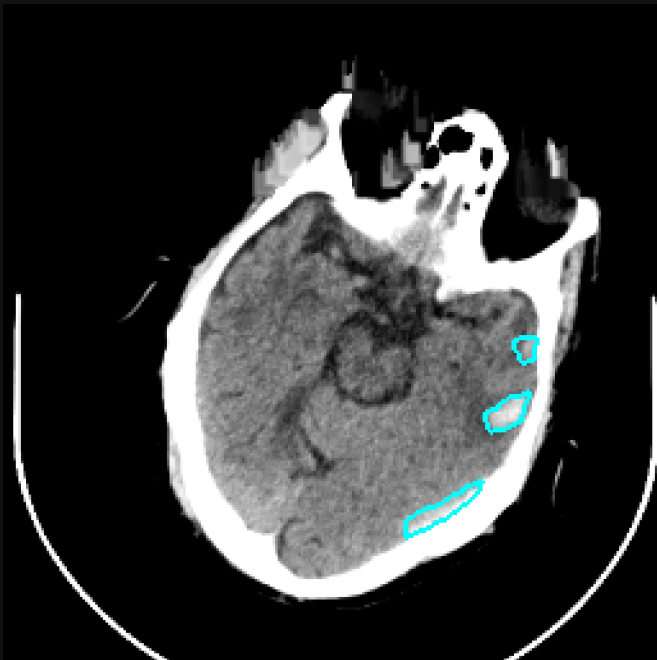

Axial (Center) Eval Composite



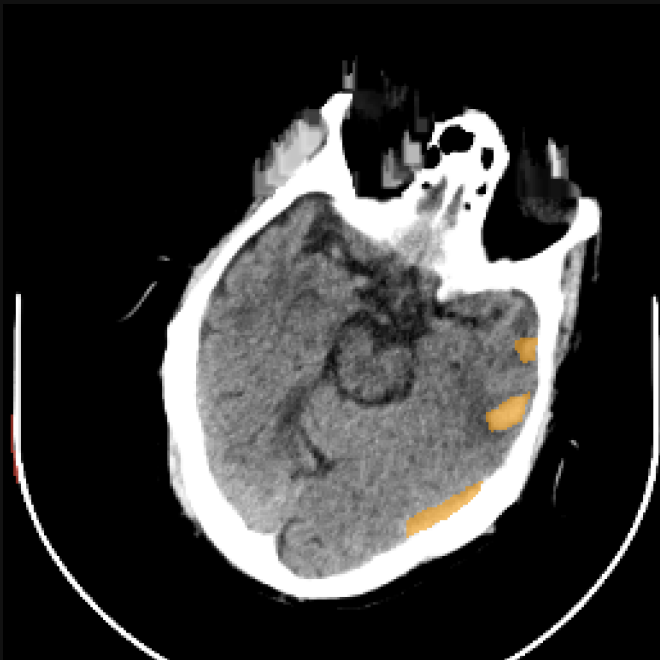

Axial (-3) Image



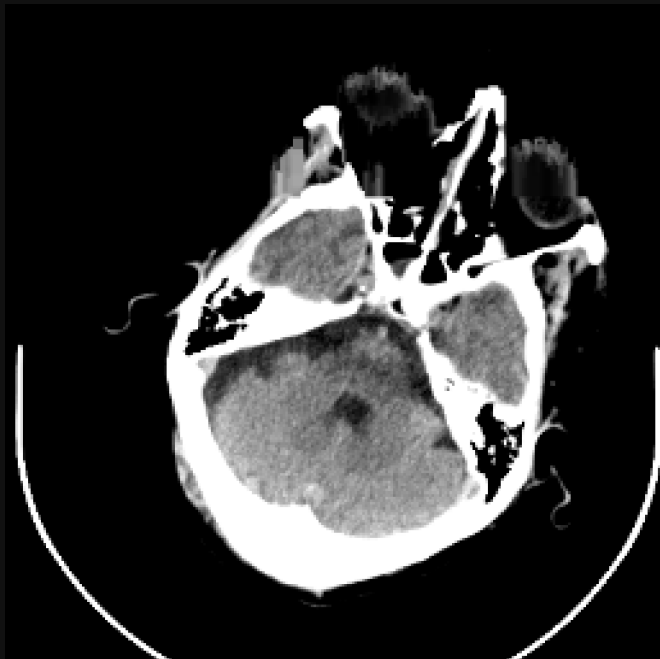

Axial (-3) Ground Truth



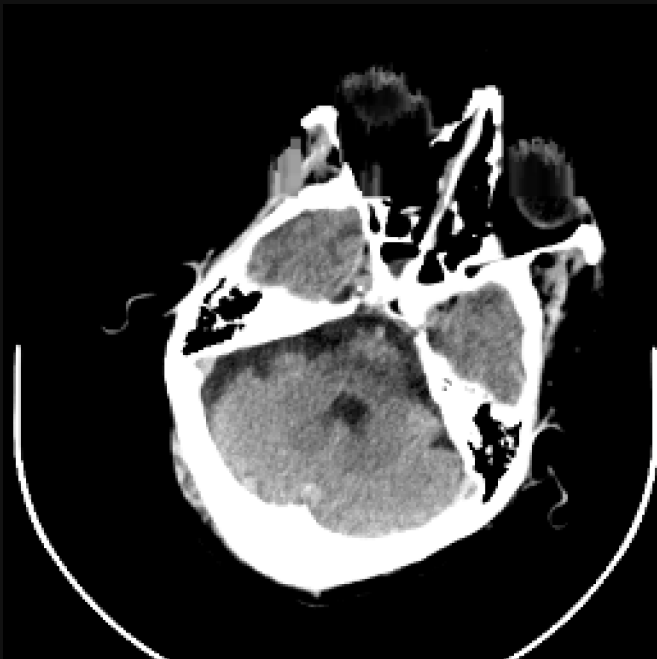

Axial (-3) Eval Composite

