

Axial (+3) Image



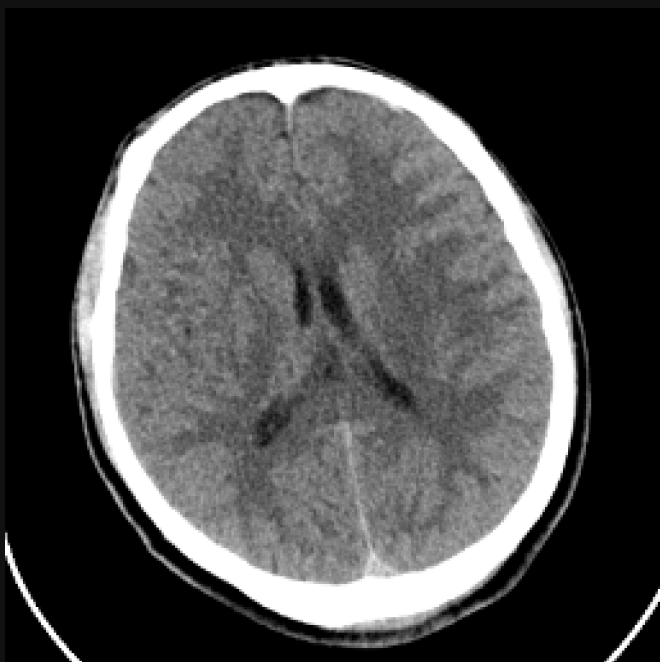

Axial (+3) Ground Truth



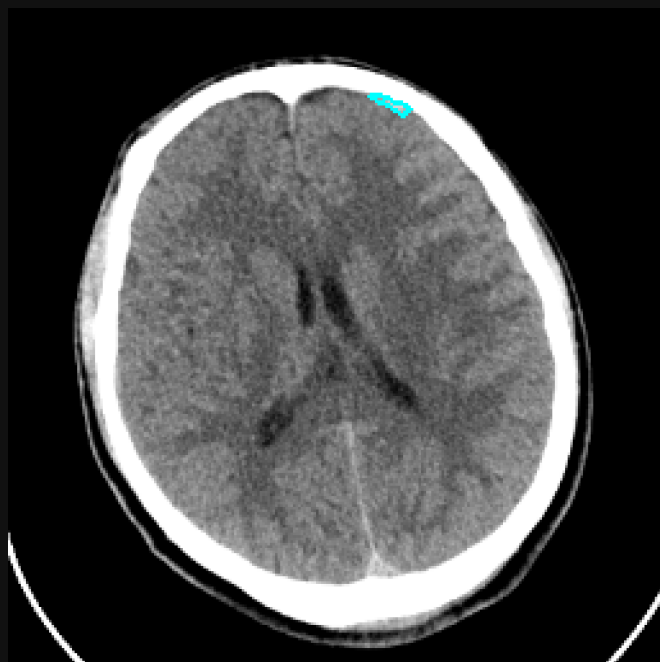

Axial (+3) Eval Composite



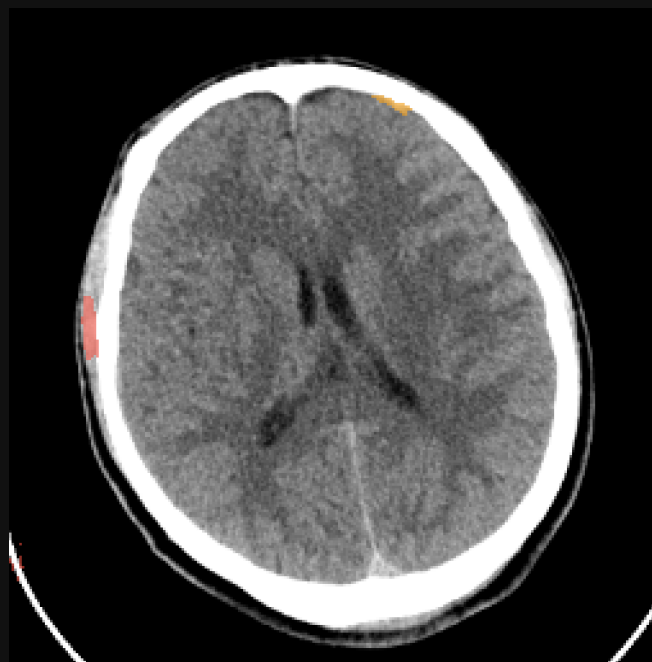

Patient: PHYSIO_0038
Dice: 0.0000 | IoU: 0.0000
Prec: 0.0000 | Rec: 0.0000 | Spec: 0.9989
TP:0 FP:4719 FN:335 TN:4189250

GT Vol: 1.13 mL | Pred Vol: 15.88 mL
RVD: +1308.7%
HD95: 181.65 mm | ASSD: 114.28 mm

Lesions GT/Pred: 2/11
Lesion Sens/Prec: 0.00/0.00

Optimal Thresh: 0.30 (Dice 0.0000)

Diagnosis:
Severe over-segmentation; spurious false-positive clusters present.
Major focal case: missed 2 of 2 distinct hemorrhage foci entirely, despite moderate-to-heavy overlap on the detected ones. Boundary distance is large (HD95 = 181.7mm), indicating localized regions of substantial disagreement even where bulk overlap looks fine.

Axial (Center) Image



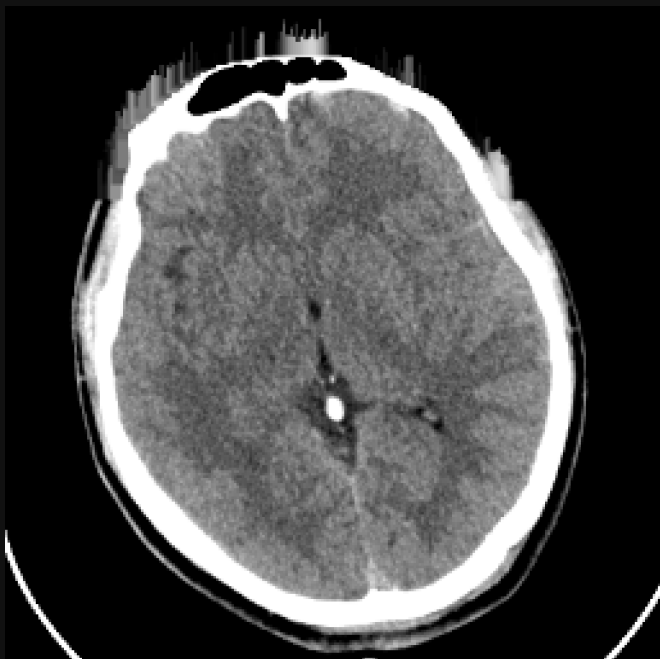

Axial (Center) Ground Truth



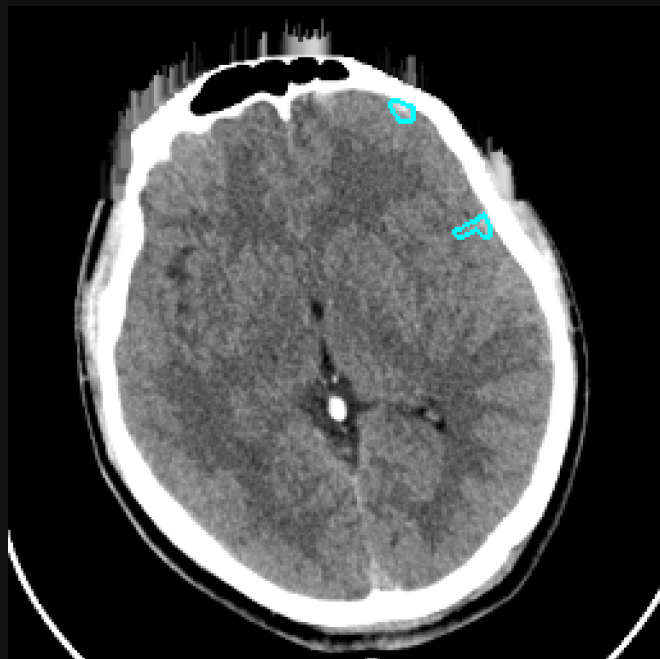

Axial (Center) Eval Composite



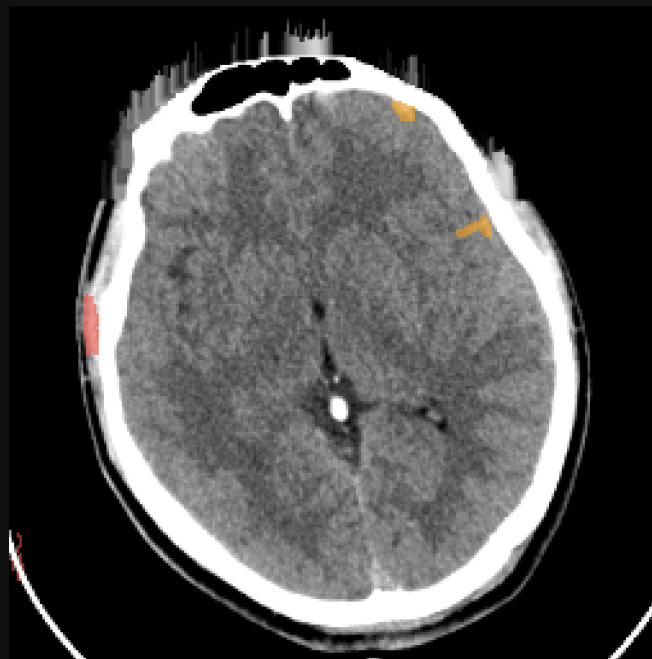

Axial (-3) Image



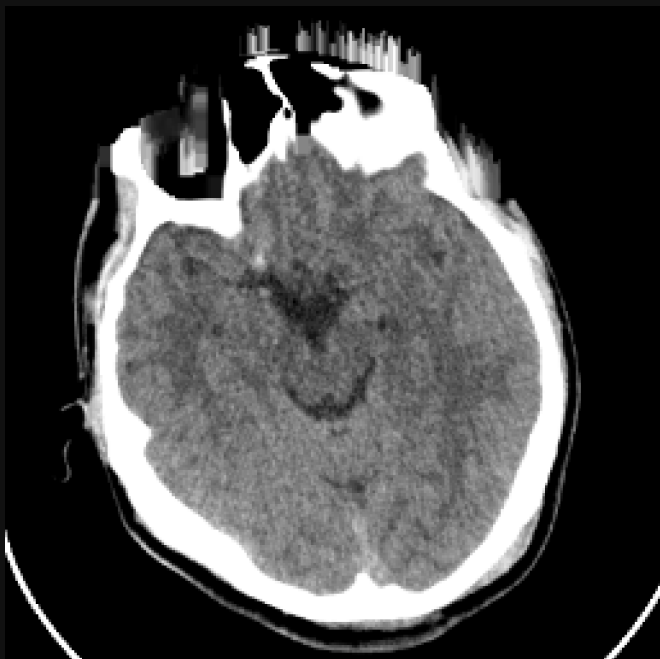

Axial (-3) Ground Truth



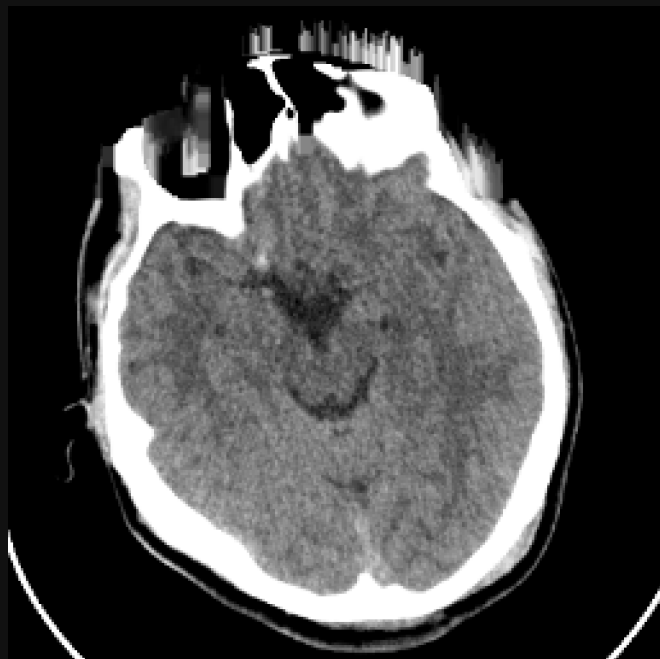

Axial (-3) Eval Composite

