Axial (+3) Image



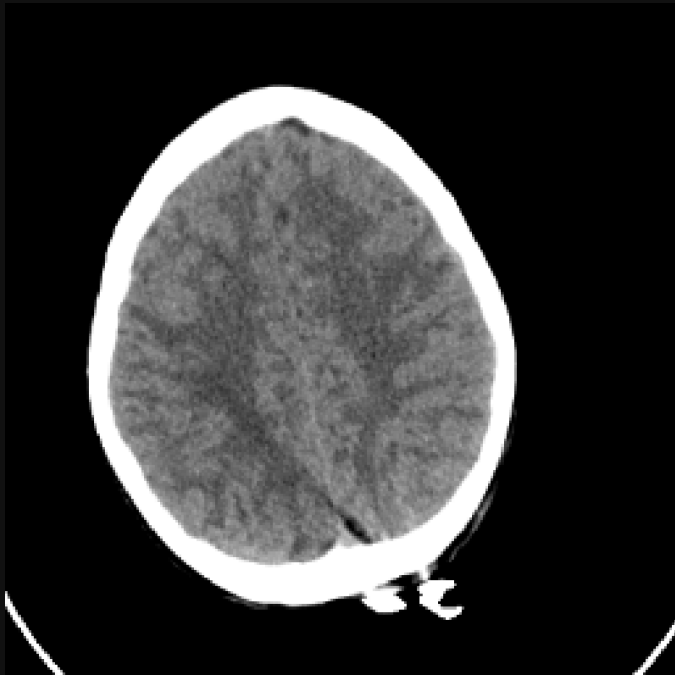

Axial (+3) Ground Truth



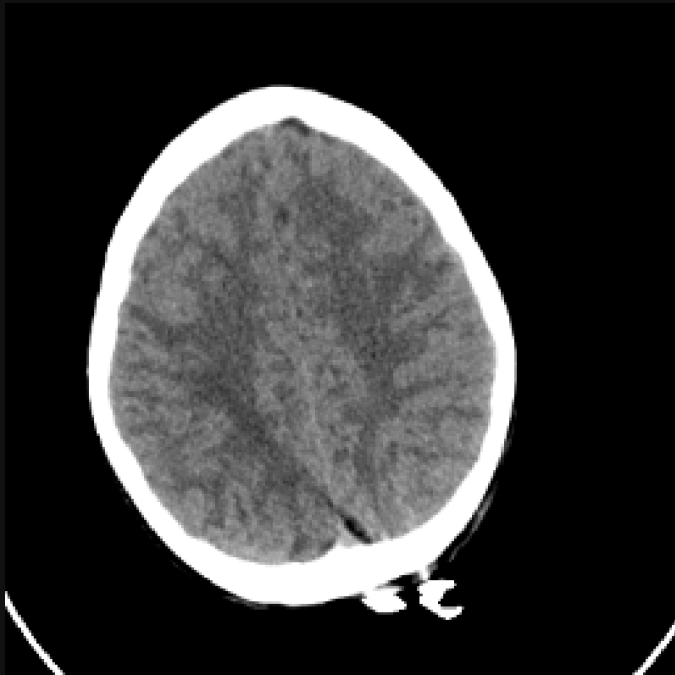

Axial (+3) Eval Composite



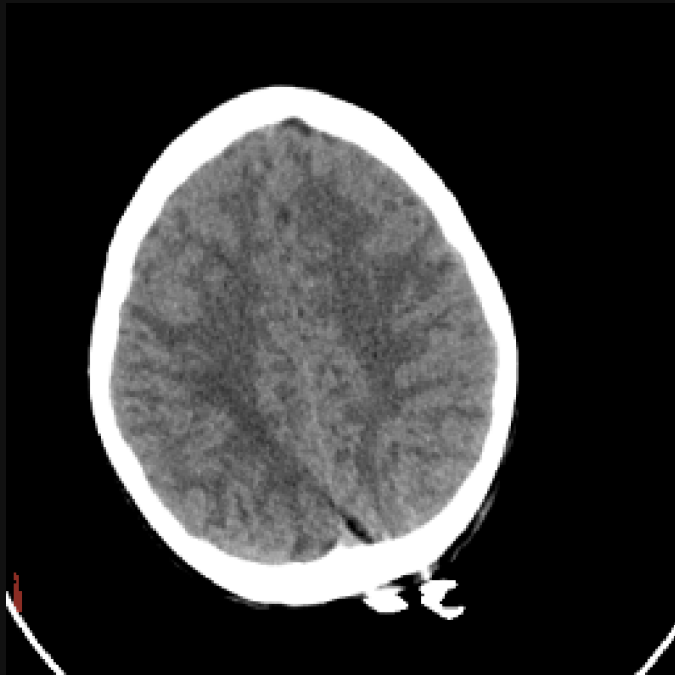

Patient: PHYSIO\_0040  
Dice: nan | IoU: nan  
Prec: 0.0000 | Rec: nan | Spec: 0.9997  
TP:0 FP:1295 FN:0 TN:4193009

GT Vol: 0.00 mL | Pred Vol: 3.95 mL  
RVD: +nan%  
HD95: nan mm | ASSD: nan mm

Lesions GT/Pred: 0/5  
Lesion Sens/Prec: nan/0.00

Optimal Thresh: 0.30 (Dice 0.0000)

Diagnosis:  
Severe over-segmentation; spurious false-positive clusters present.

True Positive  
False Positive  
False Negative  
Ground Truth

Axial (Center) Image



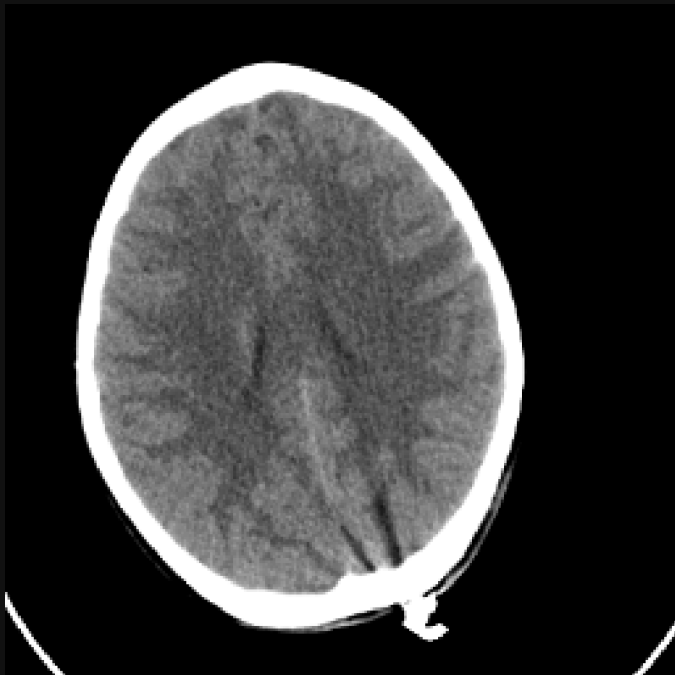

Axial (Center) Ground Truth



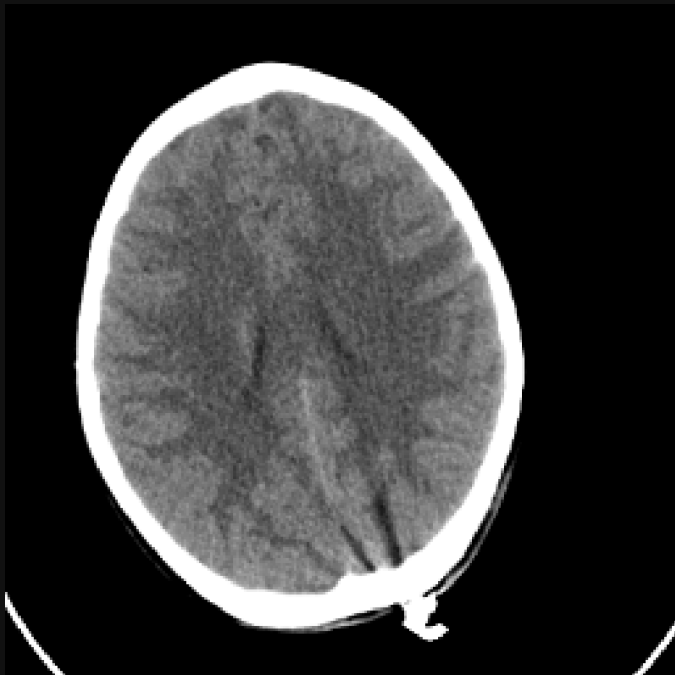

Axial (Center) Eval Composite



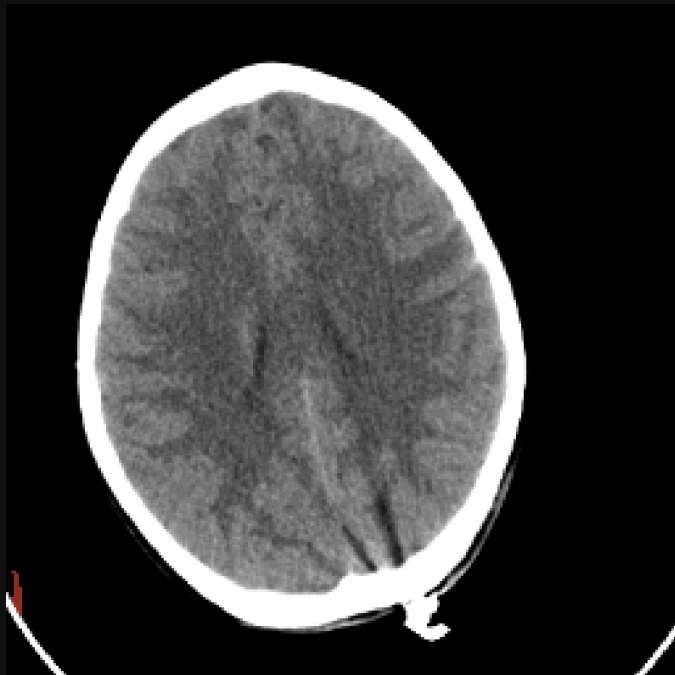

Axial (-3) Image



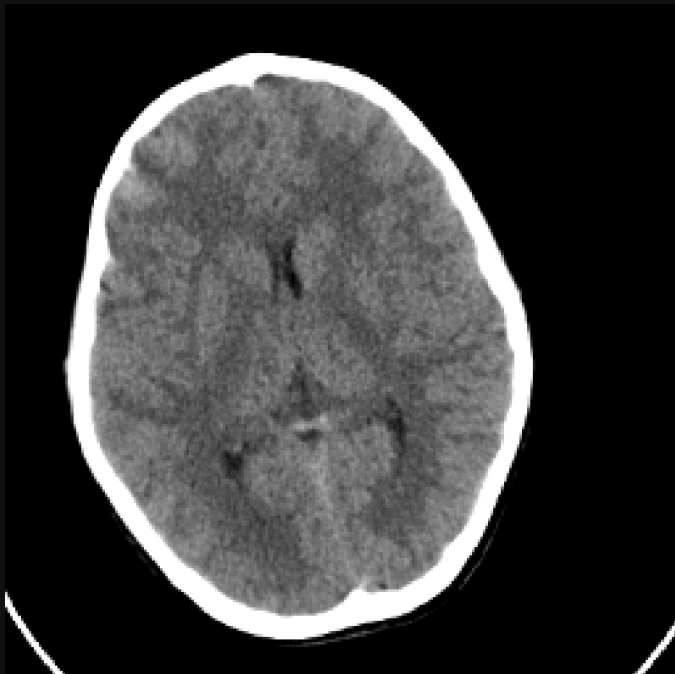

Axial (-3) Ground Truth



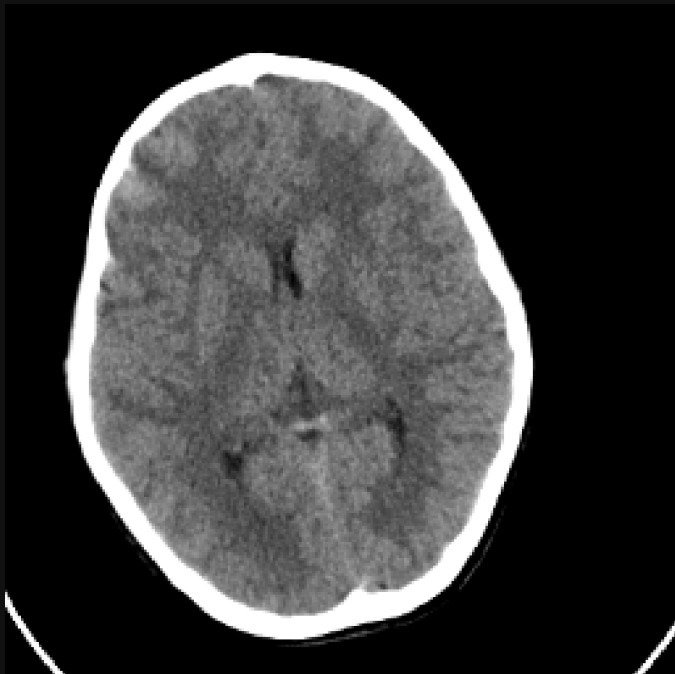

Axial (-3) Eval Composite

