Axial (+3) Image



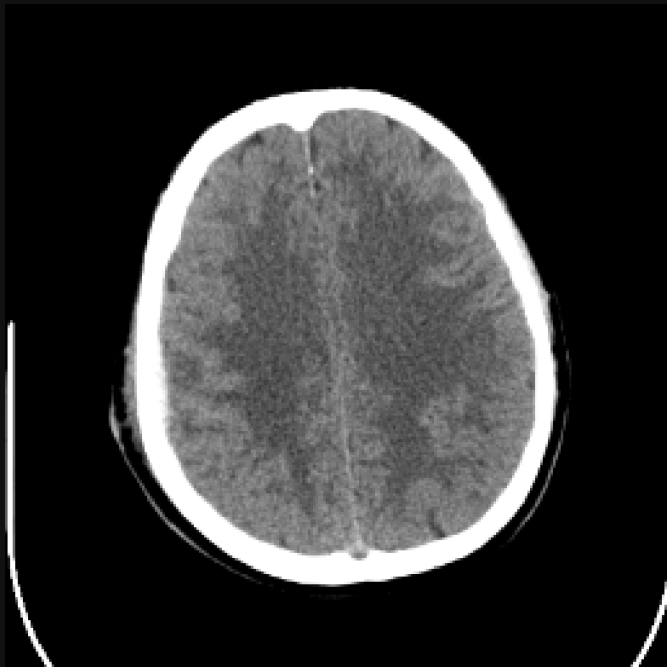

Axial (+3) Ground Truth



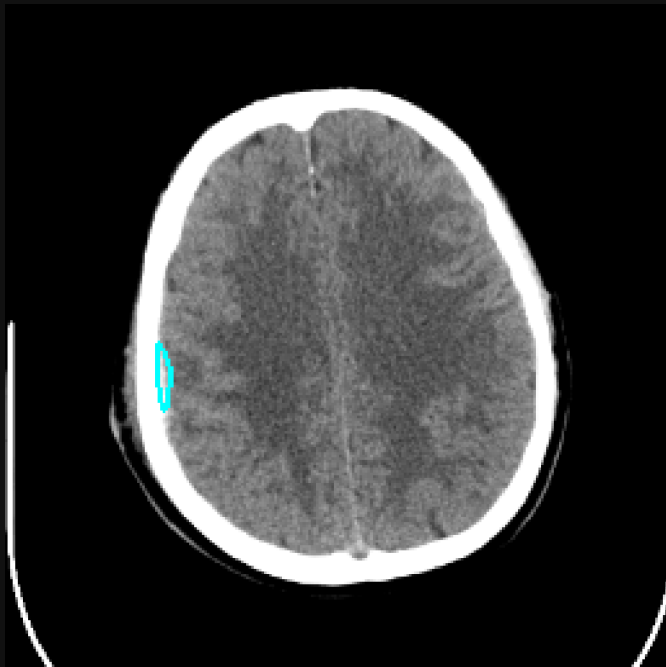

Axial (+3) Eval Composite



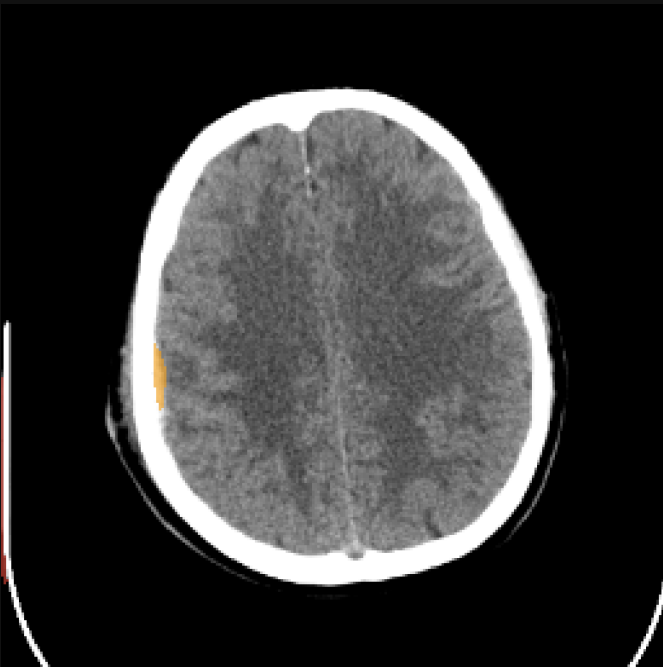

Patient: PHYSIO_0042
Dice: 0.0000 | IoU: 0.0000
Prec: 0.0000 | Rec: 0.0000 | Spec: 0.9996
TP:0 FP:1654 FN:1713 TN:4190937

GT Vol: 6.44 mL | Pred Vol: 6.22 mL
RVD: -3.4%
HD95: 81.71 mm | ASSD: 63.37 mm

Lesions GT/Pred: 1/3
Lesion Sens/Prec: 0.00/0.00

Optimal Thresh: 0.30 (Dice 0.0000)

Diagnosis:
Severe under-segmentation; missed significant hemorrhage volume.
Boundary distance is large (HD95=81.7mm), indicating localized regions of
severe under-segment even where bulk overlap looks fine.

- True Positive
- False Positive
- False Negative
- Ground Truth

Axial (Center) Image



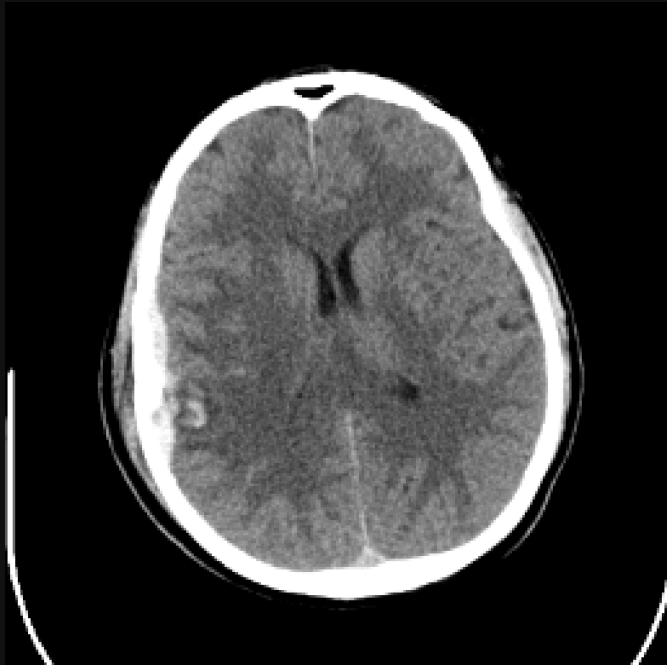

Axial (Center) Ground Truth



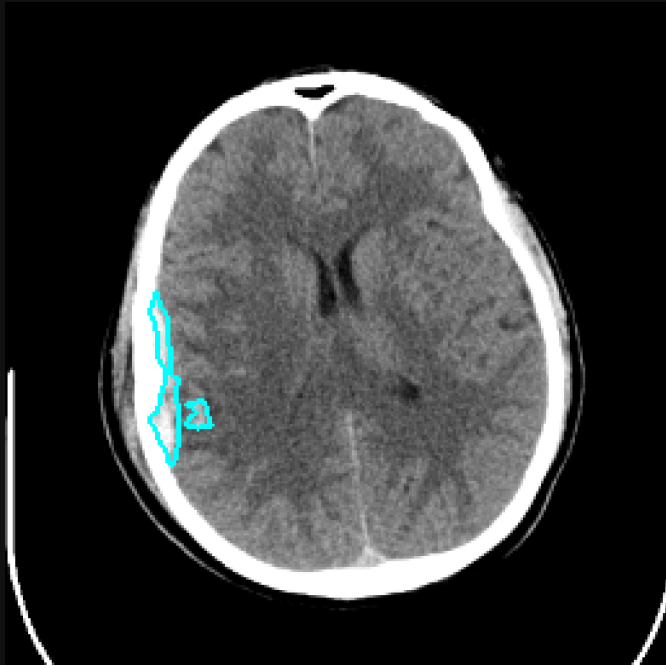

Axial (Center) Eval Composite



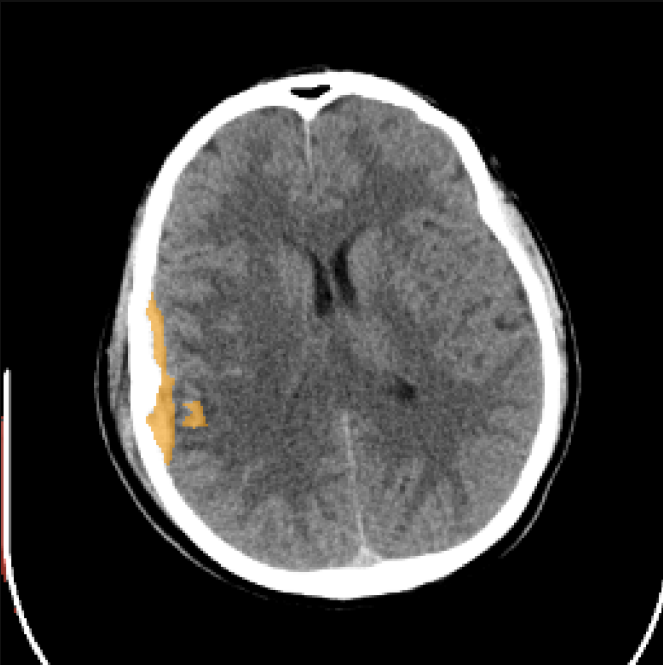

Axial (-3) Image



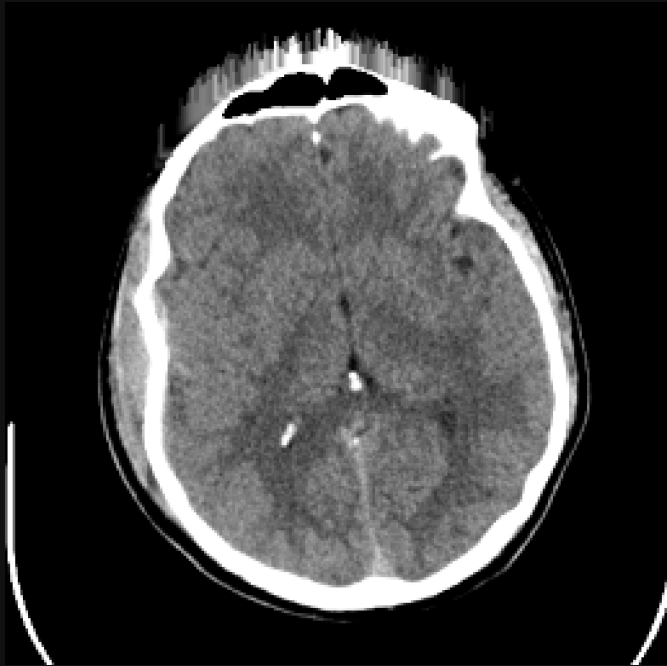

Axial (-3) Ground Truth



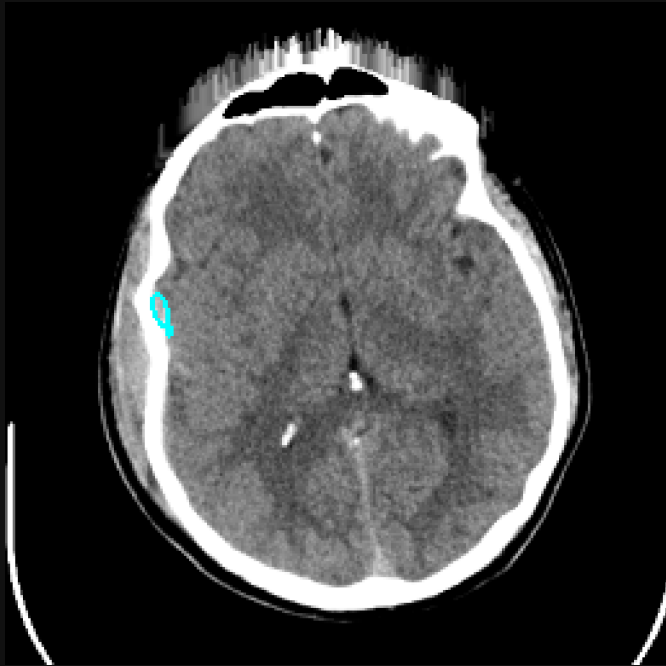

Axial (-3) Eval Composite

