

Axial (+3) Image



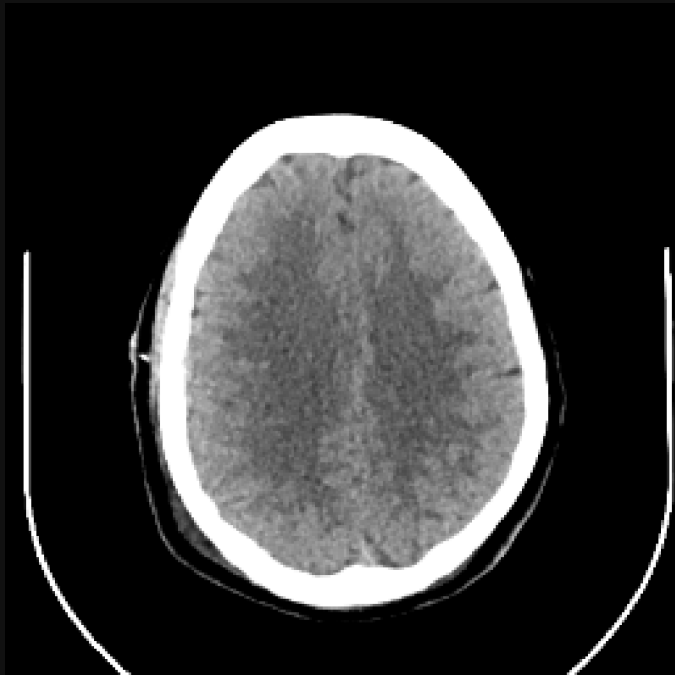

Axial (+3) Ground Truth



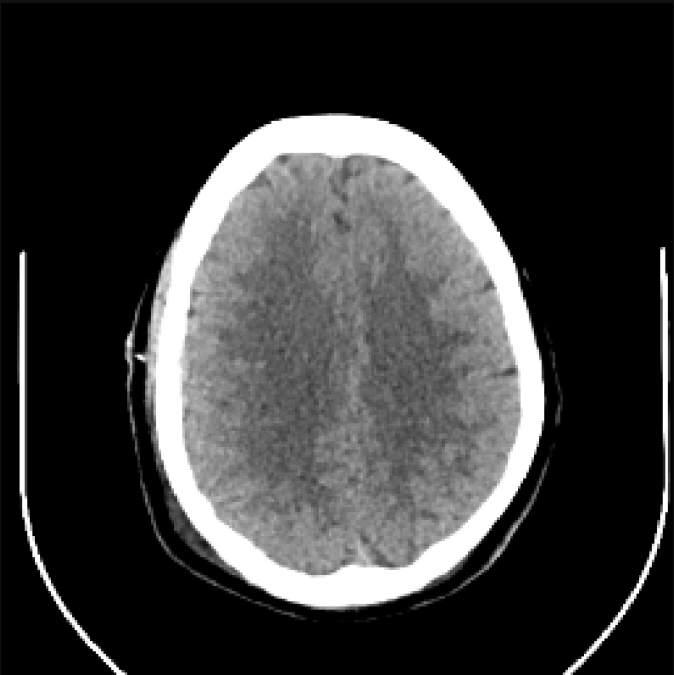

Axial (+3) Eval Composite



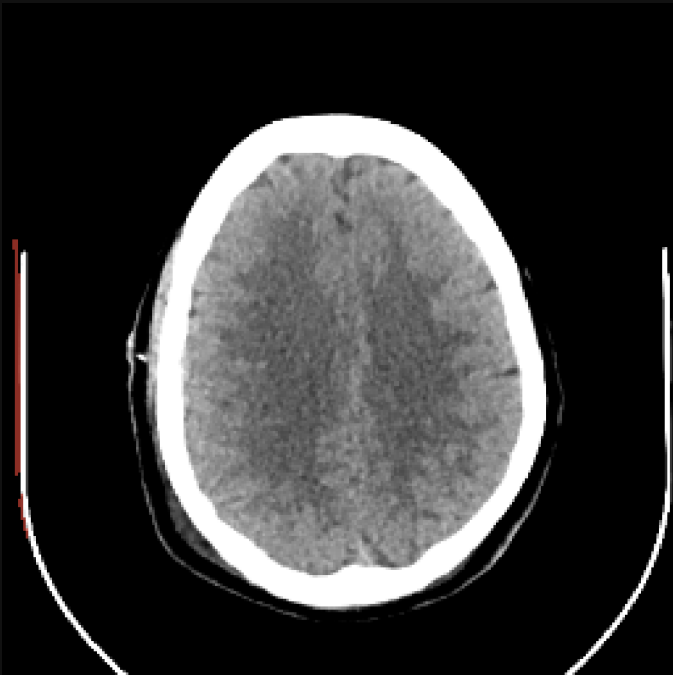

Patient: PHYSIO_0055
Dice: nan | IoU: nan
Prec: 0.0000 | Rec: nan | Spec: 0.9985
TP:0 FP:6118 FN:0 TN:4188186

GT Vol: 0.00 mL | Pred Vol: 25.12 mL
RVD: +nan%
HD95: nan mm | ASSD: nan mm

Lesions GT/Pred: 0/3
Lesion Sens/Prec: nan/0.00

Optimal Thresh: 0.30 (Dice 0.0000)

Diagnosis:
Severe over-segmentation; spurious false-positive clusters present.

True Positive
False Positive
False Negative
Ground Truth

Axial (Center) Image



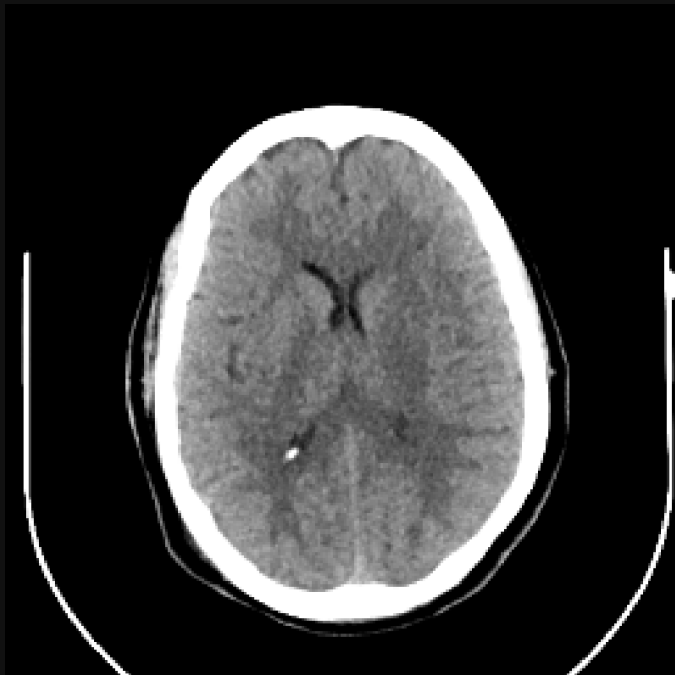

Axial (Center) Ground Truth



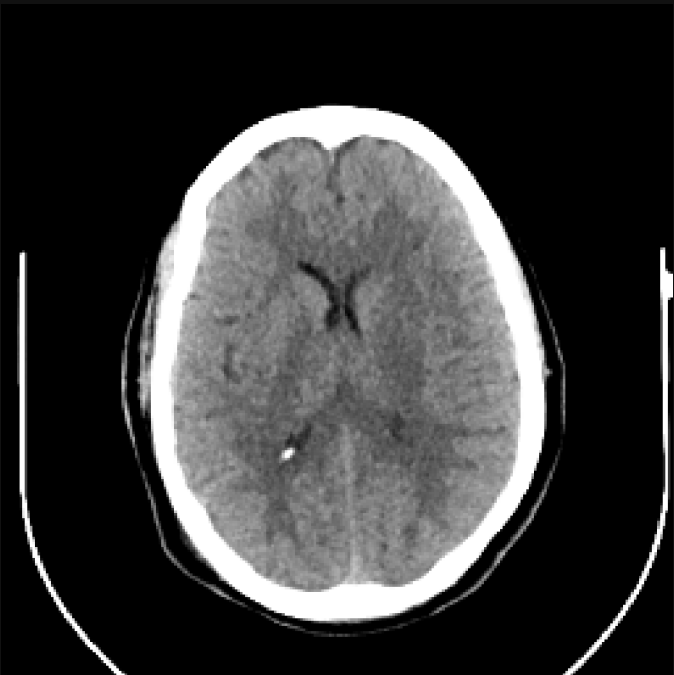

Axial (Center) Eval Composite



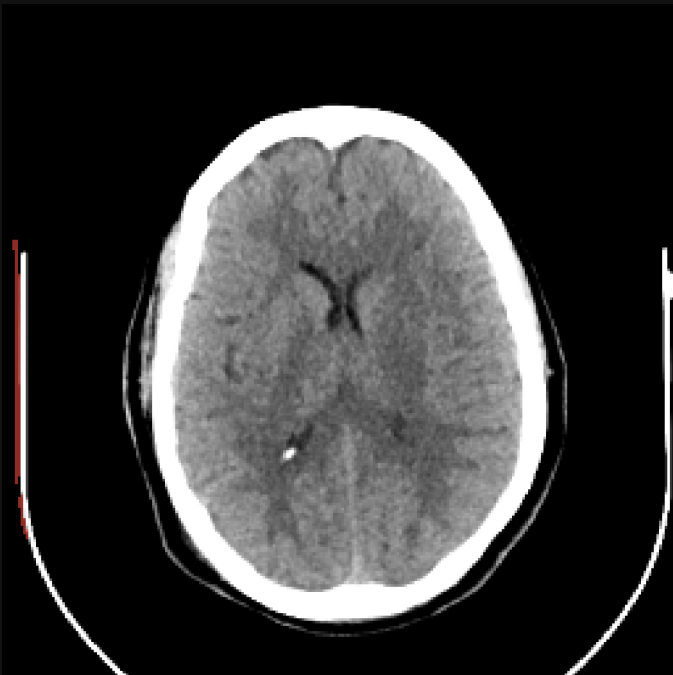

Axial (-3) Image



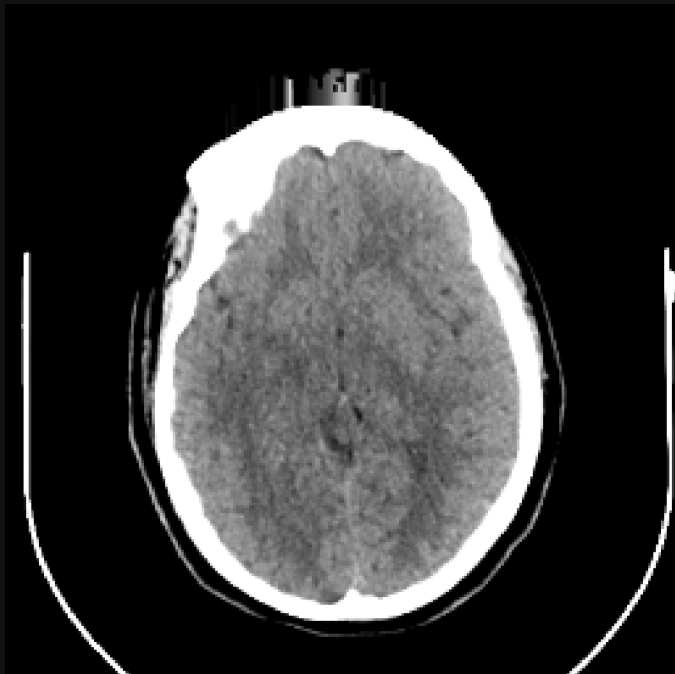

Axial (-3) Ground Truth



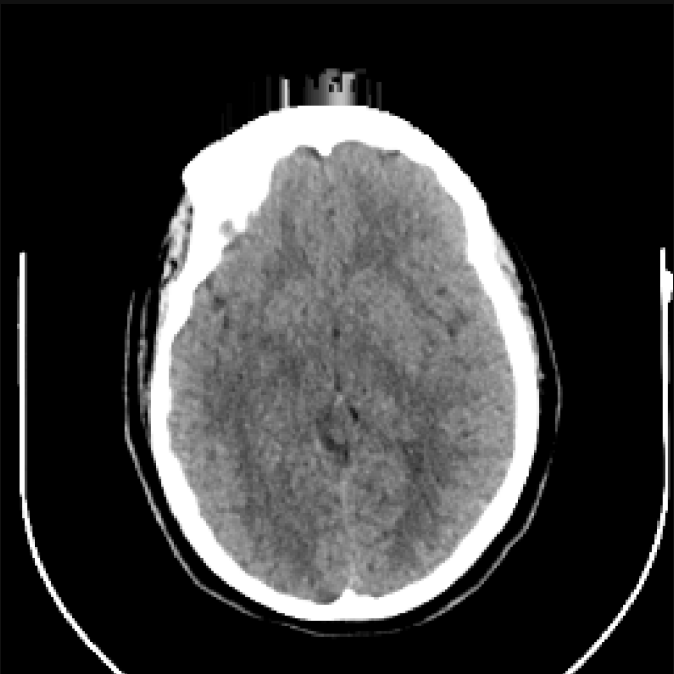

Axial (-3) Eval Composite

