

Axial (+3) Image



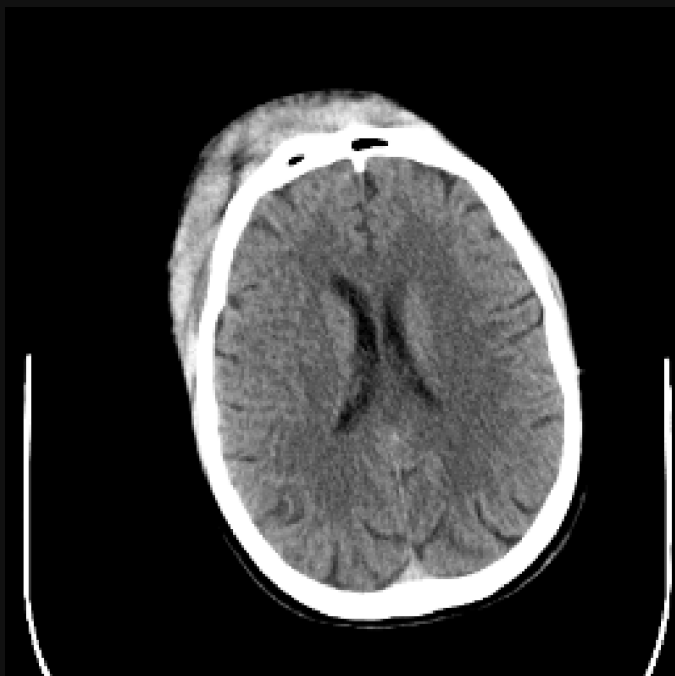

Axial (+3) Ground Truth



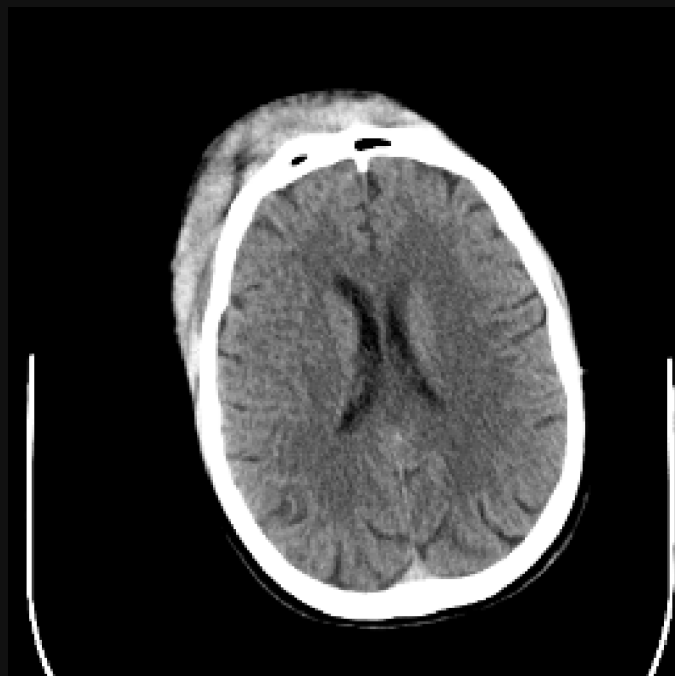

Axial (+3) Eval Composite



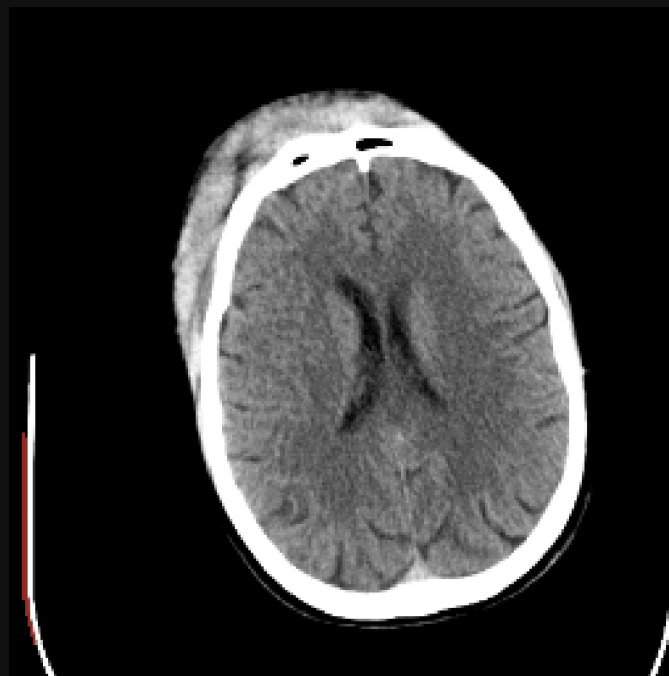

Patient: PHYSIO\_0061  
 Dice: nan | IoU: nan  
 Prec: 0.0000 | Rec: nan | Spec: 0.9986  
 TP:0 FP:5777 FN:0 TN:4188527

GT Vol: 0.00 mL | Pred Vol: 23.93 mL  
 RVD: +nan%  
 HD95: nan mm | ASSD: nan mm

Lesions GT/Pred: 0/2  
 Lesion Sens/Prec: nan/0.00

Optimal Thresh: 0.30 (Dice 0.0000)

Diagnosis:  
 Severe over-segmentation; spurious false-positive clusters present.

True Positive  
 False Positive  
 False Negative  
 Ground Truth

Axial (Center) Image



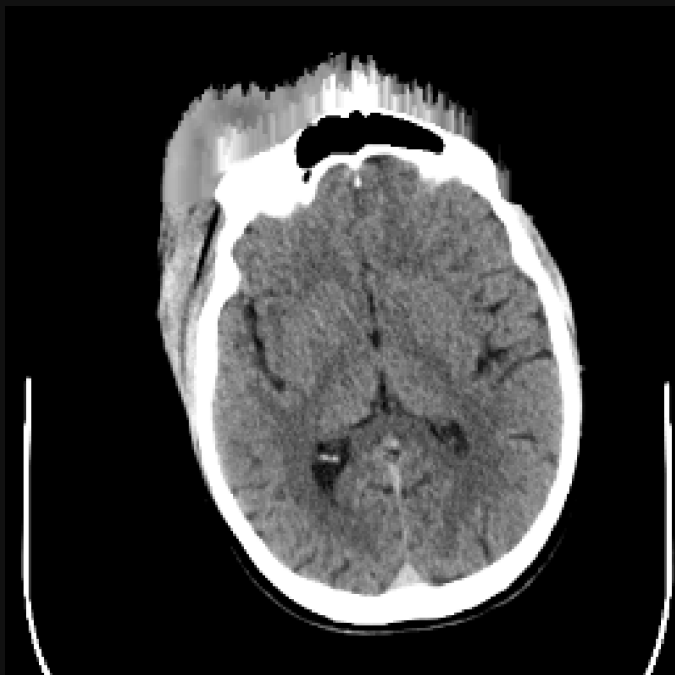

Axial (Center) Ground Truth



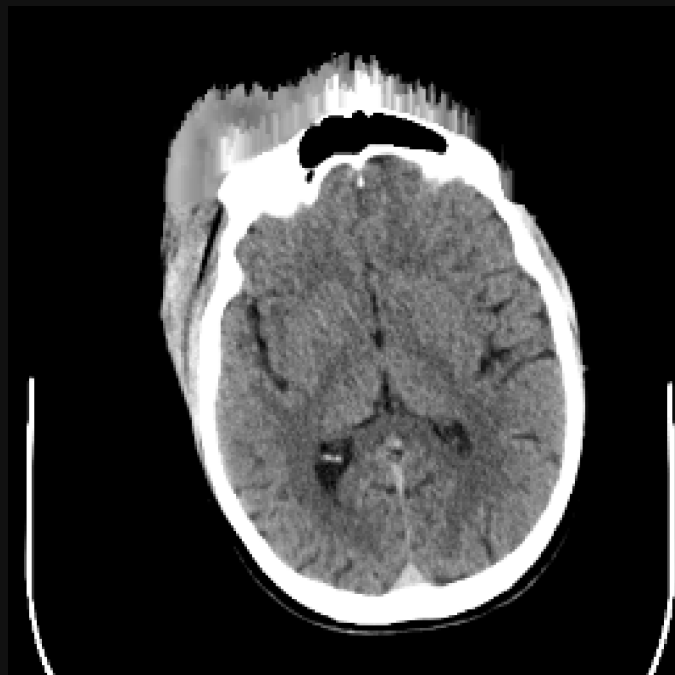

Axial (Center) Eval Composite



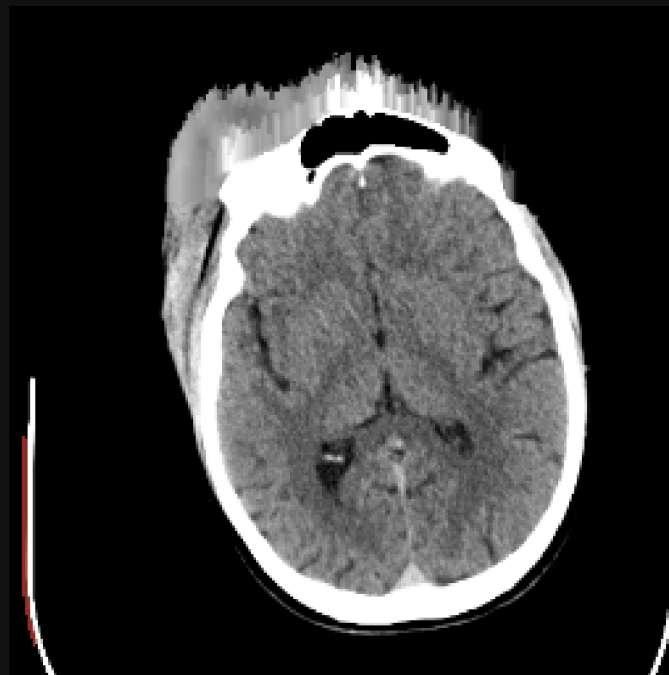

Axial (-3) Image



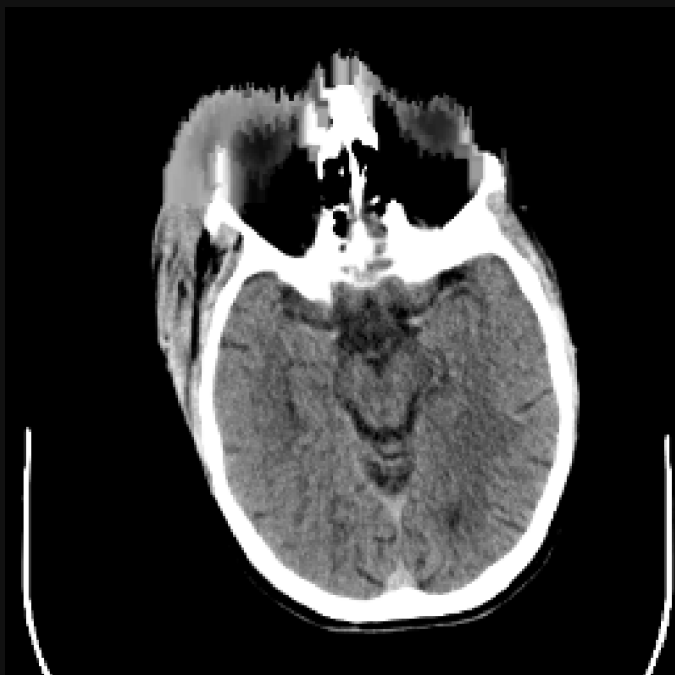

Axial (-3) Ground Truth



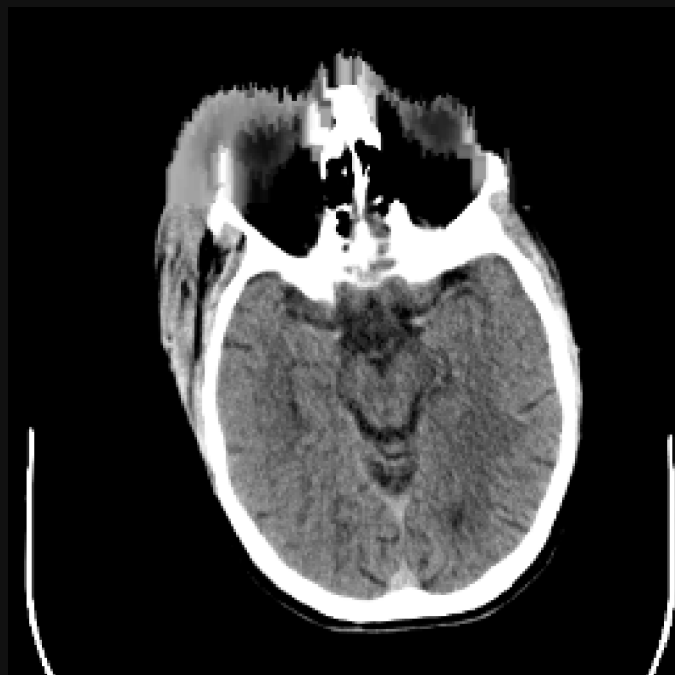

Axial (-3) Eval Composite

