Axial (+3) Image



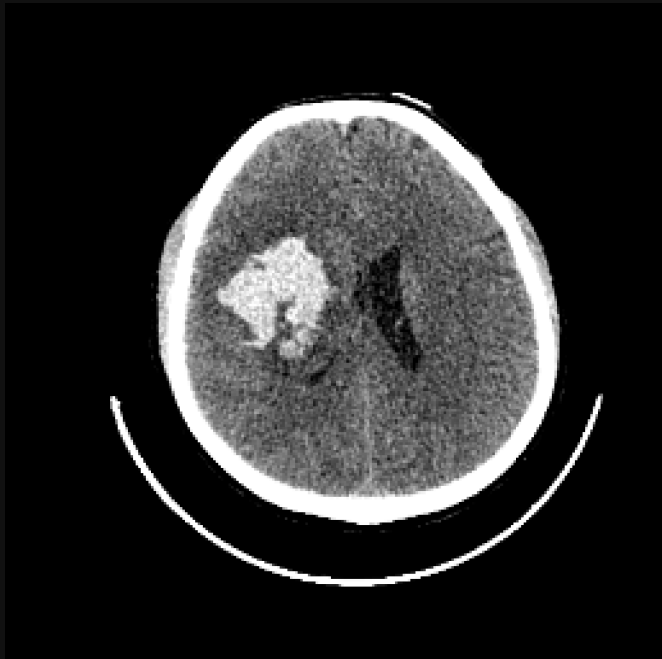

Axial (+3) Ground Truth



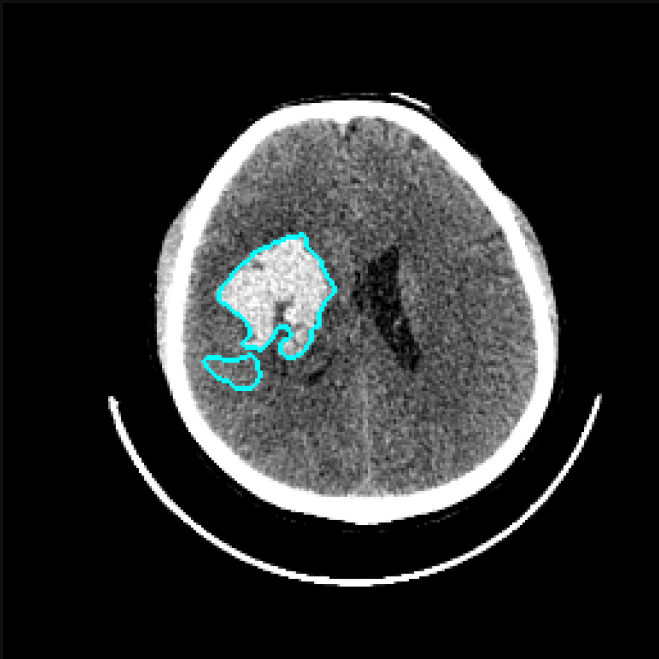

Axial (+3) Eval Composite



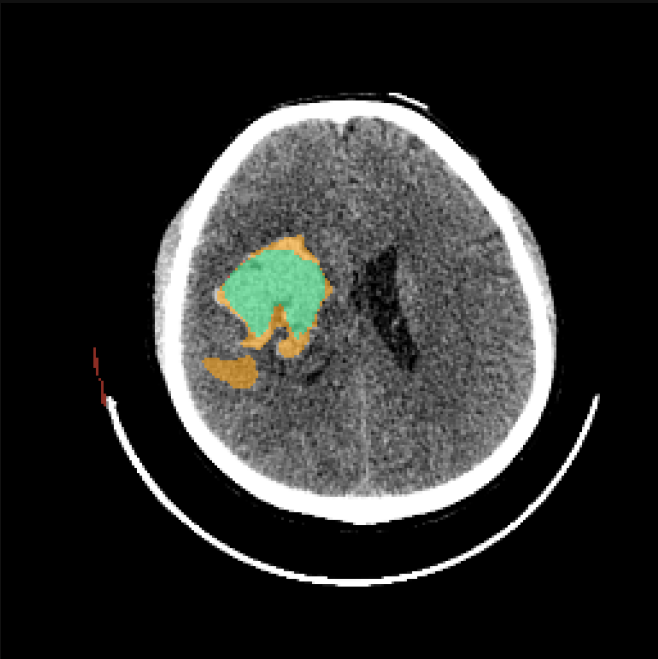

Patient: CQ500_0023
Dice: 0.7696 | IoU: 0.6255
Prec: 0.7920 | Rec: 0.7484 | Spec: 0.9995
TP:8381 FP:2201 FN:2817 TN:4180905

GT Vol: 53.40 mL | Pred Vol: 50.46 mL
RVD: -5.5%
HD95: 61.45 mm | ASSD: 14.00 mm

Lesions GT/Pred: 2/5
Lesion Sens/Prec: 0.50/0.20

Optimal Thresh: 0.70 (Dice 0.7758)

Diagnosis:
Moderate agreement with mixed boundary discrepancies. Multi-focal case:
missed 1 of 2 distinct hemorrhage foci entirely, despite decent voxel-level
c-
lap-
False Positive
False Negative
Ground Truth

Axial (Center) Image



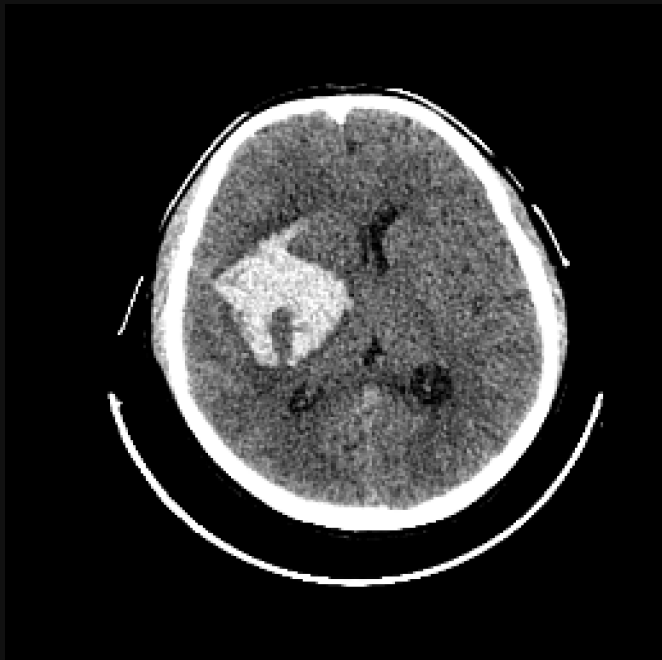

Axial (Center) Ground Truth



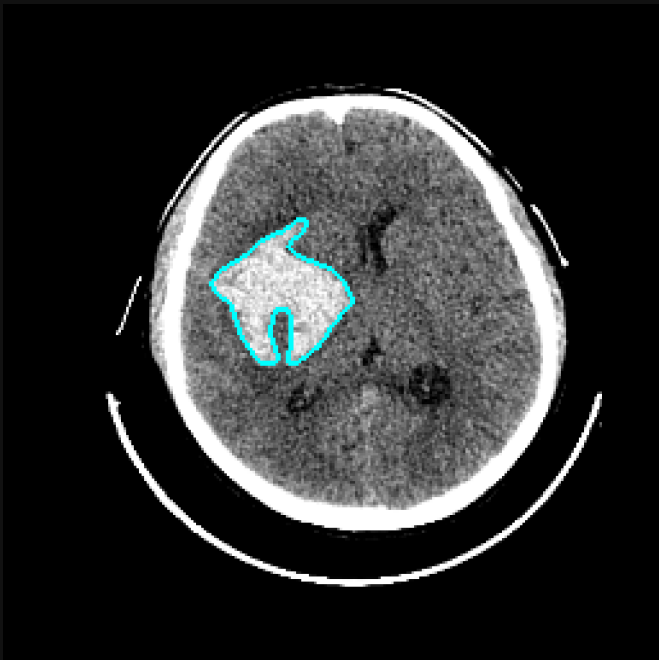

Axial (Center) Eval Composite



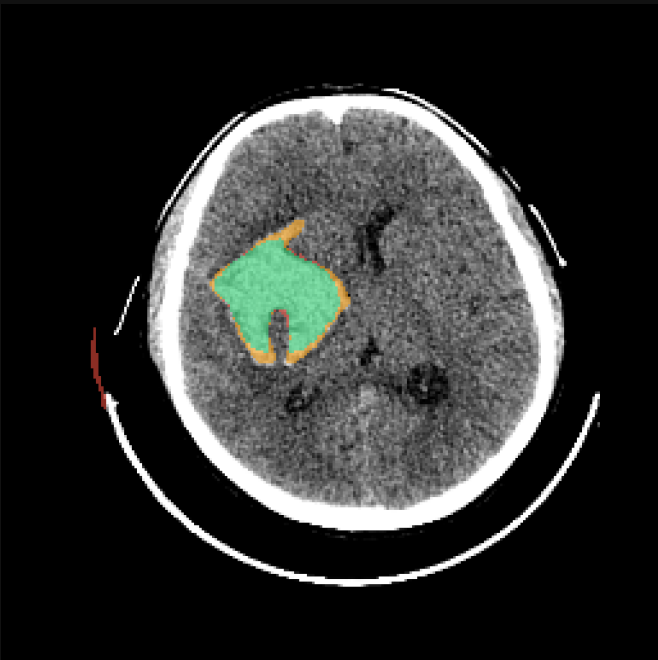

Axial (-3) Image



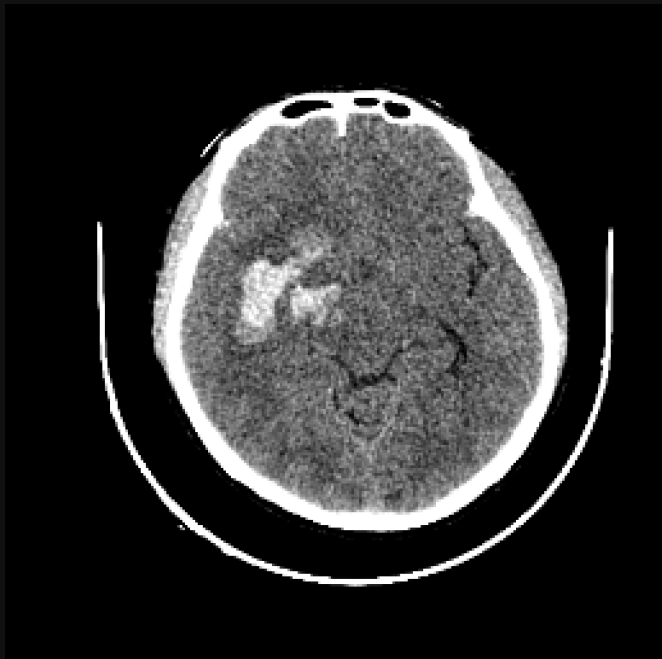

Axial (-3) Ground Truth



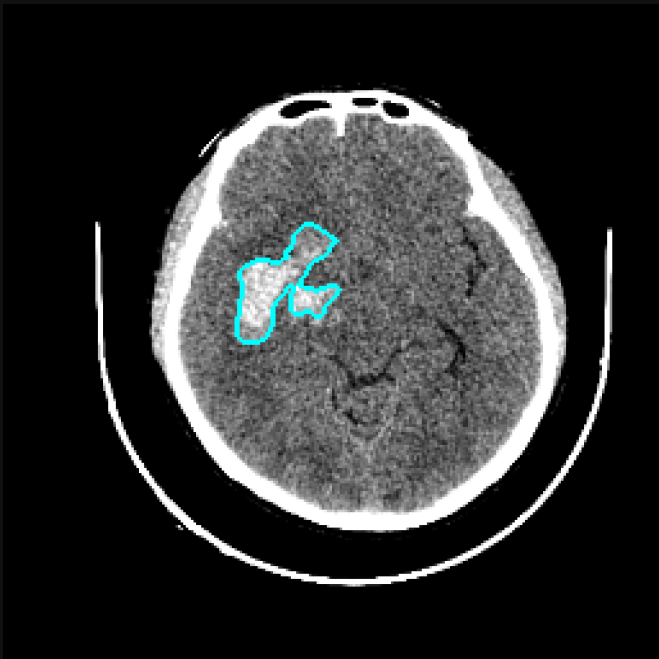

Axial (-3) Eval Composite

