Axial (+3) Image



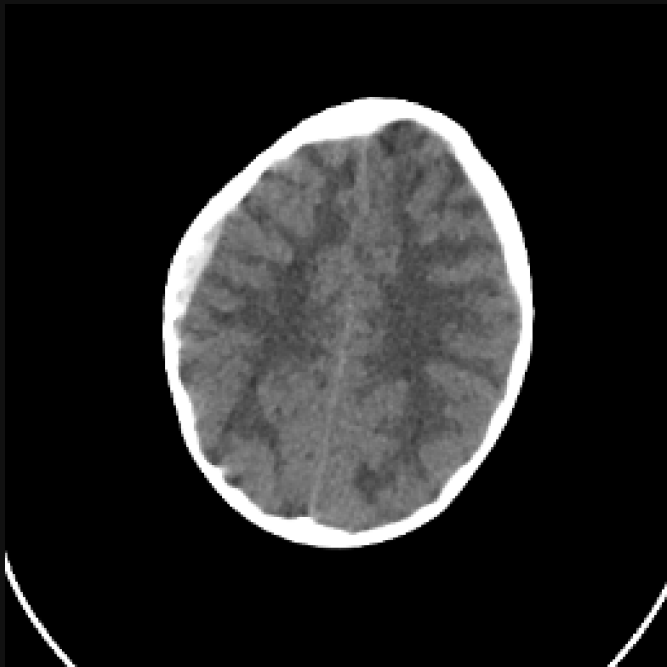

Axial (+3) Ground Truth



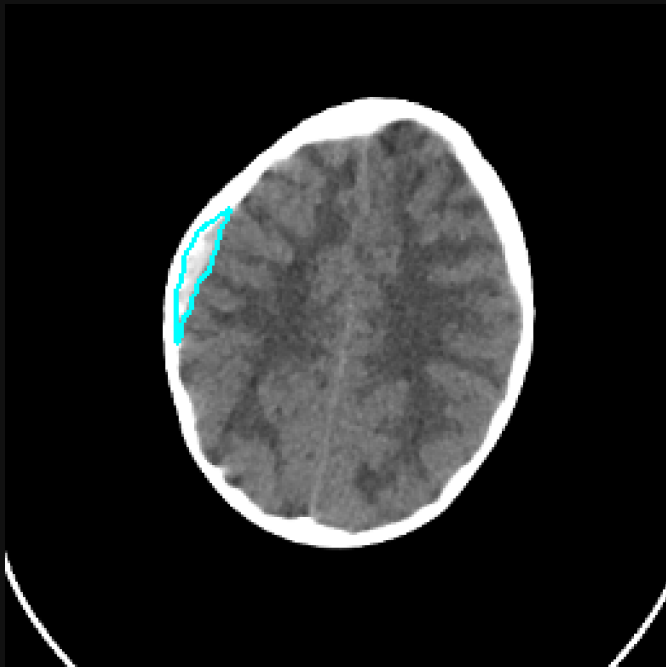

Axial (+3) Eval Composite



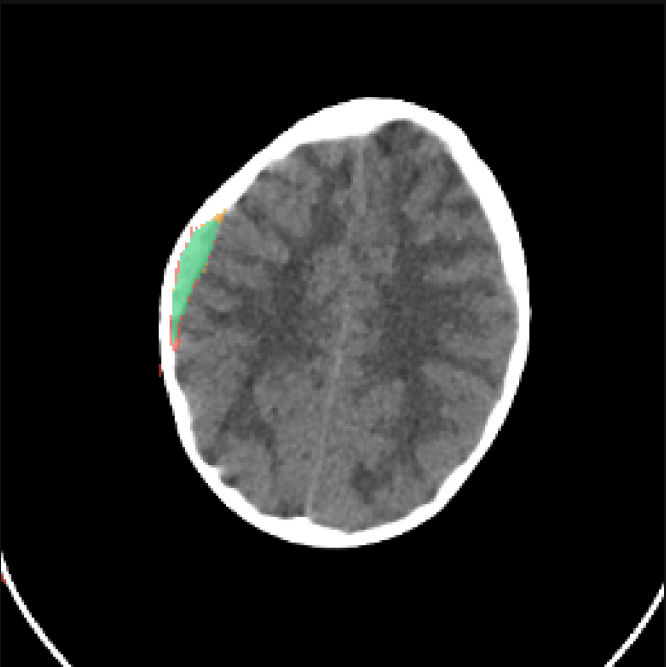

Patient: PHYSIO_0011
Dice: 0.7842 | IoU: 0.6450
Prec: 0.6952 | Rec: 0.8994 | Spec: 0.9996
TP:3923 FP:1720 FN:439 TN:4188222

GT Vol: 14.68 mL | Pred Vol: 18.99 mL
RVD: +29.4%
HD95: 30.75 mm | ASSD: 7.00 mm

Lesions GT/Pred: 1/4
Lesion Sens/Prec: 1.00/0.25

Optimal Thresh: 0.70 (Dice 0.8056)

Diagnosis:
Tendency toward over-segmentation and false-positive boundaries.
Boundary distance is large (HD95=30.7mm), indicating localized regions of
sub-optimal performance even where bulk overlap looks fine.

- True Positive
- False Positive
- False Negative
- Ground Truth

Axial (Center) Image



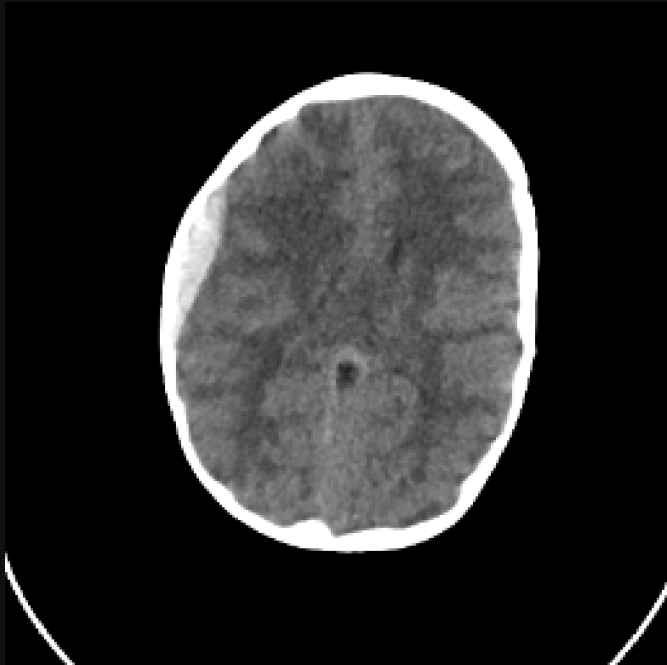

Axial (Center) Ground Truth



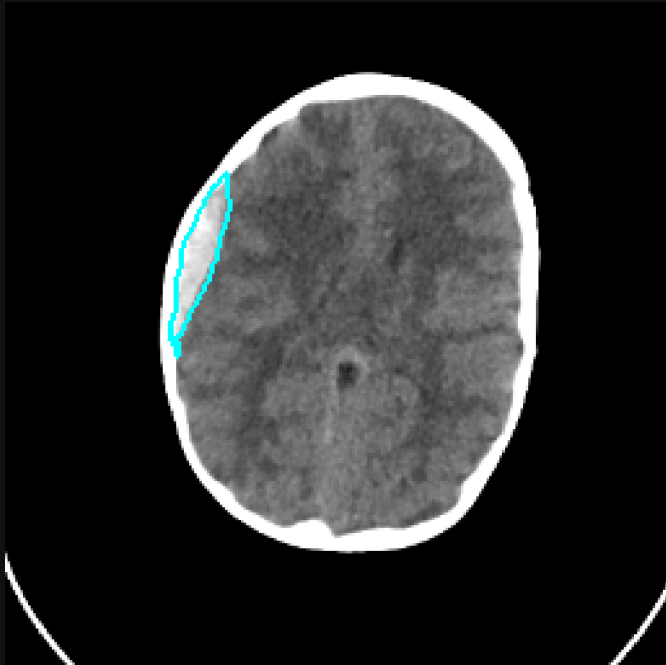

Axial (Center) Eval Composite



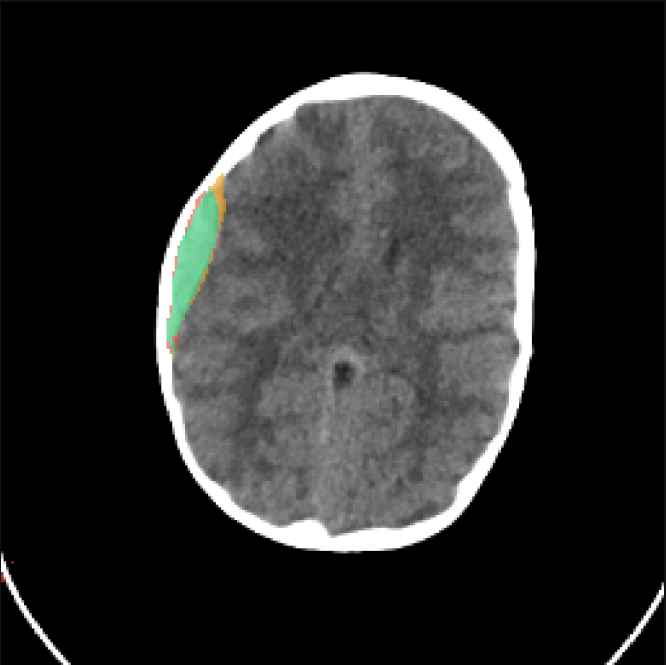

Axial (-3) Image



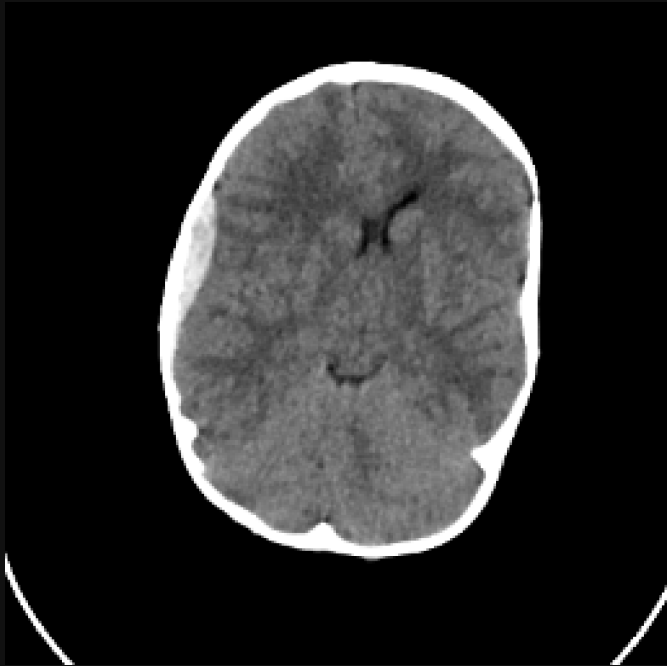

Axial (-3) Ground Truth



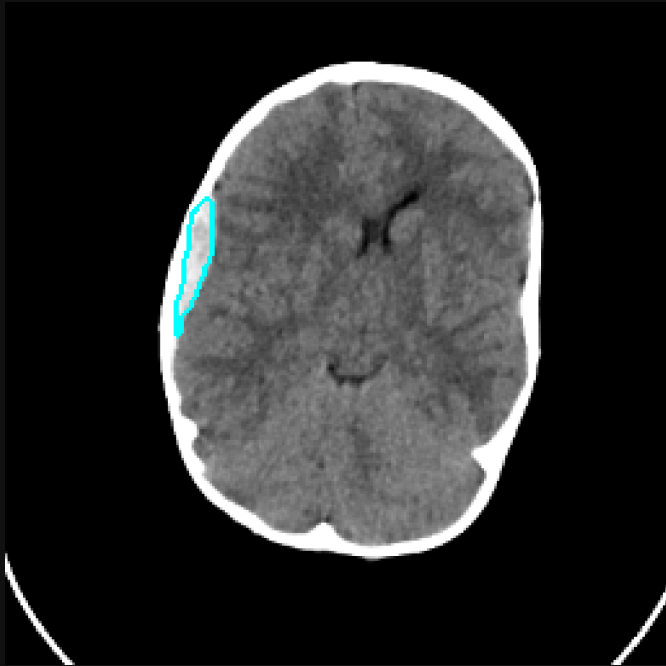

Axial (-3) Eval Composite

