

SCANNED

OP CASE SHEET

42847282

UHID : RMHP.162859  
Patient Name :   
Age / Sex : 55 Year(s) /   
Address :   
Mobile :   
Bill No/Date time : RHOCR249486 / 18-02-2026 12:59  
Validity Till : 04/03/2026  
Referred By : Dr. NAVIN KUMAR UPADHYAY  
Referral Doctor Add. :   
Corporate : ECHS(NABH)

Visit type/Token No. : Initial Visit /  
Department : MEDICINE  
Doctor :   
Registration No. :   
Qualification : MBBS, DIP.AV.MED, MD



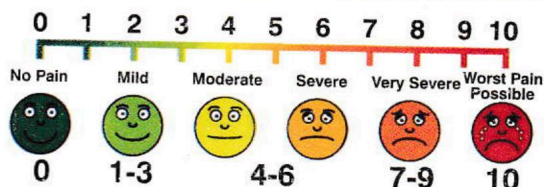

ALLERGIES

O<sub>2</sub> Sat. 97%  
BP 100/120 mmHg  
PULSE 83 bpm  
RR  
TEMP  
HEIGHT 162.5cm  
WEIGHT 56kg  
BMI 21.5  
PHQ4

Dyslipidemia  
on homeopathic  
medscales  
Raised BP  
Arthralgia of knee

RFT - N  
mild raised TBH.

Echocardiogram - Mild concentric  
Left Ventricle Hypertrophy

- ① Life style modification
- ② Cilacar T (10+40) Haddi
- ③ Toracet 16 20 Haddi
- ④ Ecosprin 75mg daily
- ⑤ A-2 1+0 daily

Review

Follow-up In