

OP CASE SHEET

UHID : RMHP.217852

Patient Name : [REDACTED]

Age / Sex : 63 Year(s) / [REDACTED]

Address : [REDACTED]

Mobile : [REDACTED]

Bill No/Date time : RHOC303008 / 12-01-2026 13:18

Validity Till : 26/01/2026

Referred By : WALK-IN

Referral Doctor Add. : [REDACTED]

Visit type/Token No. : Initial Visit /

Department : GASTROENTEROLOGY

Doctor : [REDACTED]

Registration No. : [REDACTED]

Qualification : MBBS,MD,DM (GASTRO)



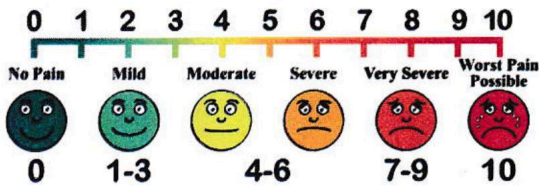

ALLERGIES

O₂ Sat. 95%

BP 140/70 mmHg

PULSE 80 BPM

RR

TEMP

HEIGHT 147 cm

WEIGHT 66.5 kg

BMI 30.5

PHQ4

Orals

Atagut 500 mg

Levofloxacin 500 mg

Levofloxacin 500 mg

Insulin 20

Thyroxine 125

①. Hypothyroidism

②. T2DM / DM on Insulin

③. Anthesis of liver

✓ A1c + MCH related → 2021

✓ p/w varicose bleed

✓ Past bleed er.

✓ Anthesis - onset → 2024

✓ No past h/o HG

Follow-up In

198/25

Cr=1.2

uric=54

Alb=2.9

TLC=3000

~~Q3~~

(Q) Rebound chest pain $\rightarrow$ Scurvy

- aggravates on few steps
- radiates to back & (L) hand & nerve
- q/w SOB⁺
- q/w chest heaves
- no wheezing/pre-syncope⁺

(Q)

diff abd

(A)

- US abdomen - LPO
C/O/HCC/arteries
- CBC/ABP/ALP
- WBC/ABO/PP
- SpA une ACL
- ECG
- CXR P/A

(Imp) likely ischemic chest pain

Cardiology consult