■ BCMID Medical AI — Diagnostic Report

Multimodal Breast Cancer Imaging Diagnostic · ACR BI-RADS Official Report (Box 7)

■ NEGATIVE SCREENING — Standard Annual Routine Screening

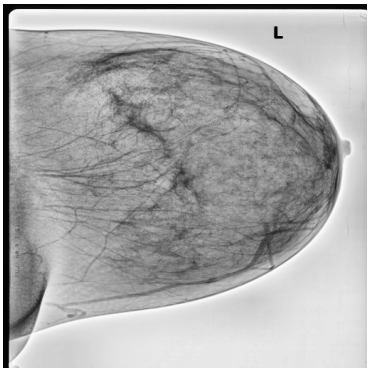
Patient Pseudo-ID	**Paacb1ec57b**	Patient Age	**51 years**
Exam Date	**October 22, 2026**	Diagnostic System	**BCMID Multimodal AI v2.0**

BI-RADS 1 Confidence: 94% Priority: ROUTINE Recommended Action: ROUTINE ANNUAL SCREENING

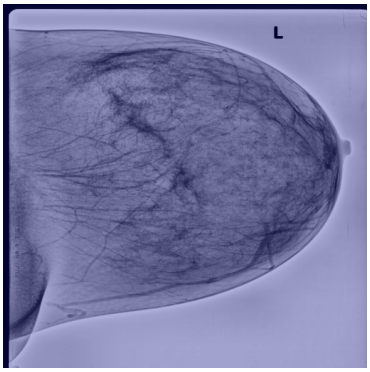
CLINICAL INTERPRETATION (REASONING AGENT)

Bilateral breast screening for patient Paacb1ec57b shows no discrete masses, architectural distortion, or suspicious microcalcifications. Malignancy probability is minimal (0.02).

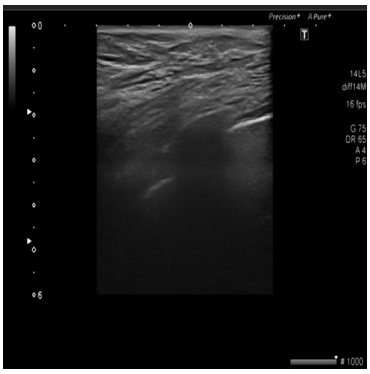
MULTIMODAL IMAGING & XAI ATTENTION MAPS



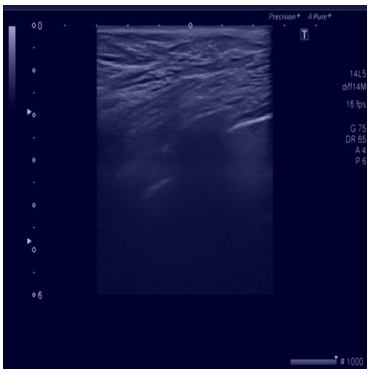
Input Mammogram (Uploaded Scan)



Mammography · Grad-CAM Attention Map



Input Ultrasound (Uploaded Scan)



Ultrasound · Grad-CAM Attention Map

■ This diagnostic report was generated by the BCMID Multimodal AI system for clinical assistance. Licensed radiologist verification is mandatory before any clinical decision. Confidential medical communication.