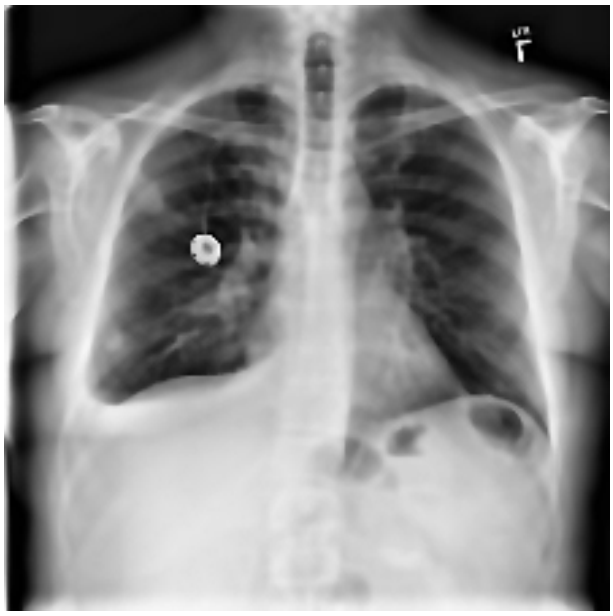
Thoracic Disease Classification - Diagnostic Report

AI-assisted analysis - not a clinical diagnosis. For decision support only.

Patient ID: 148

Image: 00000148_001.png

Enhanced X-ray Image:

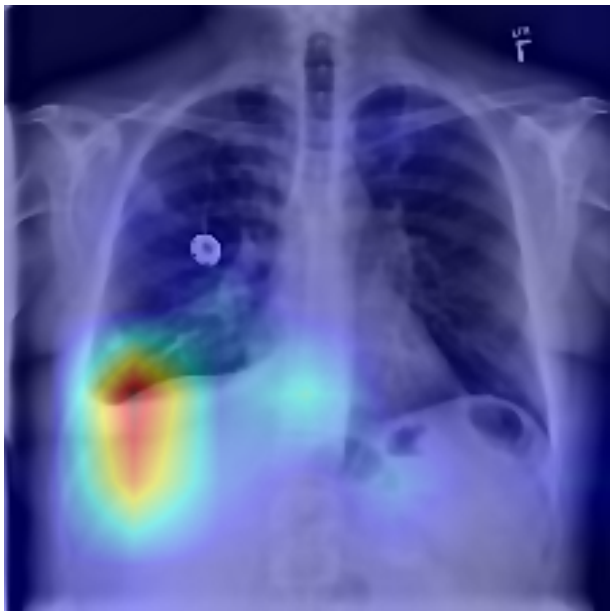


Detected Diseases:

Disease	Probability	Confidence	Location	Recommendation
Effusion	57.28%	High	Right Lower, Right Mid	Findings suggest Pleural Effusion in the Right Lowe

Grad-CAM++ Heatmap Overlays:

Effusion - Region: Right Lower, Right Mid



Thoracic Disease Classification - Diagnostic Report

AI-assisted analysis - not a clinical diagnosis. For decision support only.

DISCLAIMER: This report is generated by an AI system for decision support purposes only. It is NOT a clinical diagnosis. All findings should be reviewed and confirmed by a qualified radiologist or physician before any clinical action is taken.