Thoracic Disease Classification - Diagnostic Report

AI-assisted analysis - not a clinical diagnosis. For decision support only.

Patient ID: 2300

Image: 00002300_029.png

Enhanced X-ray Image:



Detected Diseases:

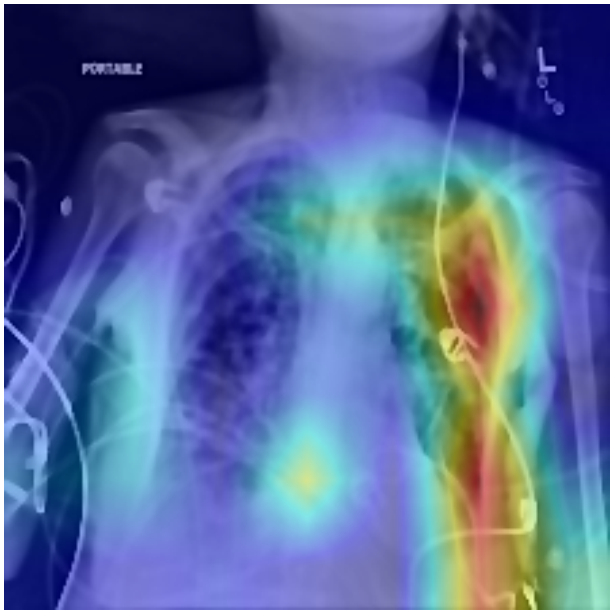
Disease	Probability	Confidence	Location	Recommendation
Atelectasis	72.79%	Medium	Left Lower, Left Mid	Findings suggest Atelectasis in the Left Lower, Left
Infiltration	56.48%	Medium	Left Mid, Left Lower	Findings suggest Infiltration in the Left Mid, Left Low

Grad-CAM++ Heatmap Overlays:

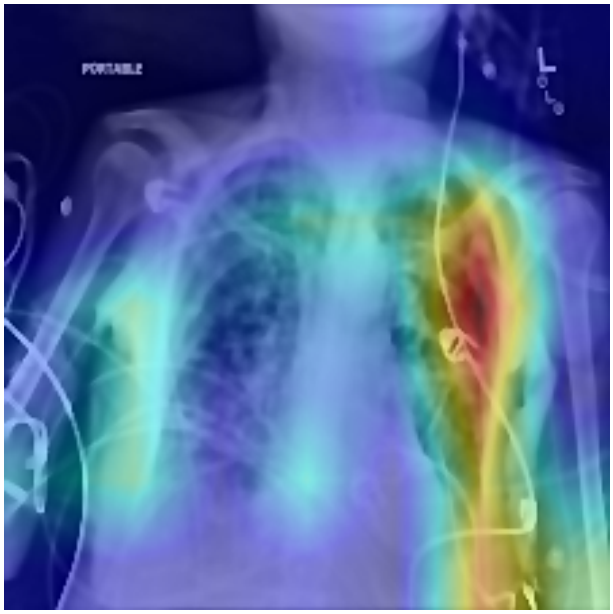
Atelectasis - Region: Left Lower, Left Mid

Thoracic Disease Classification - Diagnostic Report

AI-assisted analysis - not a clinical diagnosis. For decision support only.



Infiltration - Region: Left Mid, Left Lower



DISCLAIMER: This report is generated by an AI system for decision support purposes only. It is NOT a clinical diagnosis. All findings should be reviewed and confirmed by a qualified radiologist or physician before any clinical action is taken.