# Thoracic Disease Classification - Diagnostic Report

*AI-assisted analysis - not a clinical diagnosis. For decision support only.*

---

**Patient ID: 23097**

**Image: 00023097_002.png**

## Enhanced X-ray Image:



## Detected Diseases:

| Disease | Probability | Confidence | Location | Recommendation |
|---|---|---|---|---|
| Effusion | 78.48% | High | Left Mid, Right Lower | Findings suggest Pleural Effusion in the Left Mid, R |
| Atelectasis | 63.90% | High | Left Mid, Left Lower | Findings suggest Atelectasis in the Left Mid, Left Lo |

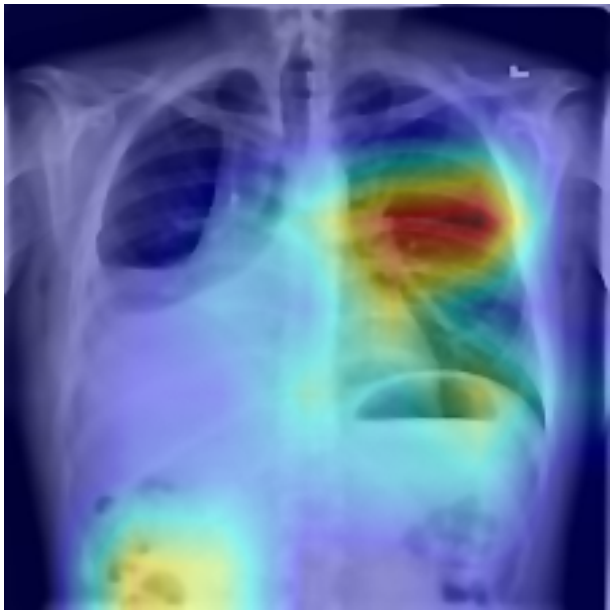
## Grad-CAM++ Heatmap Overlays:

**Effusion - Region: Left Mid, Right Lower**

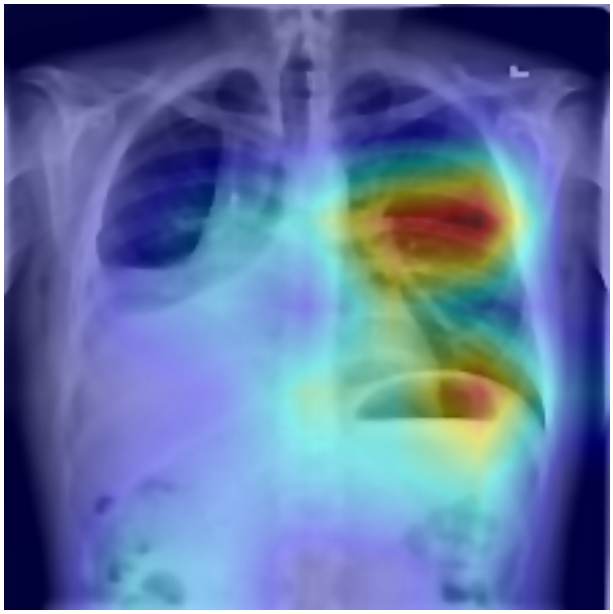
# Thoracic Disease Classification - Diagnostic Report

*AI-assisted analysis - not a clinical diagnosis. For decision support only.*

---



**Atelectasis - Region: Left Mid, Left Lower**



*DISCLAIMER: This report is generated by an AI system for decision support purposes only. It is NOT a clinical diagnosis. All findings should be reviewed and confirmed by a qualified radiologist or physician before any clinical action is taken.*