Thoracic Disease Classification - Diagnostic Report

AI-assisted analysis - not a clinical diagnosis. For decision support only.

Patient ID: 28572

Image: 00028572_003.png

Enhanced X-ray Image:



Detected Diseases:

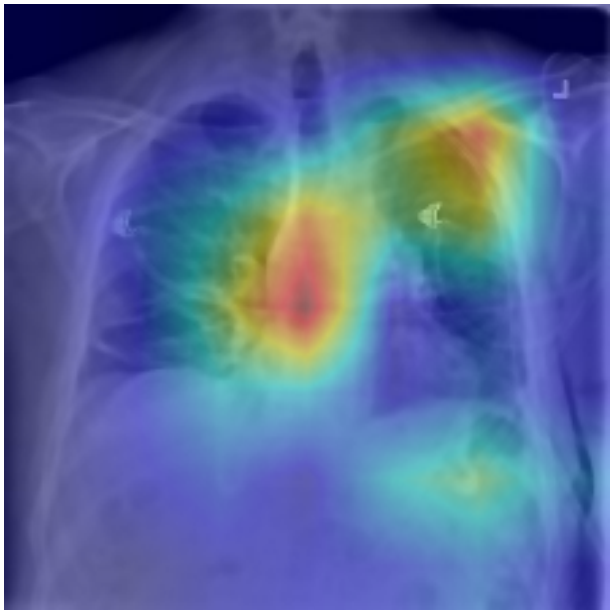
Disease	Probability	Confidence	Location	Recommendation
Atelectasis	68.25%	High	Left Upper, Right Mid	Findings suggest Atelectasis in the Left Upper, Righ
Infiltration	56.33%	Medium	Left Upper, Left Mid	Findings suggest Infiltration in the Left Upper, Left M
Effusion	53.27%	Medium	Left Upper, Left Mid	Findings suggest Pleural Effusion in the Left Upper,

Grad-CAM++ Heatmap Overlays:

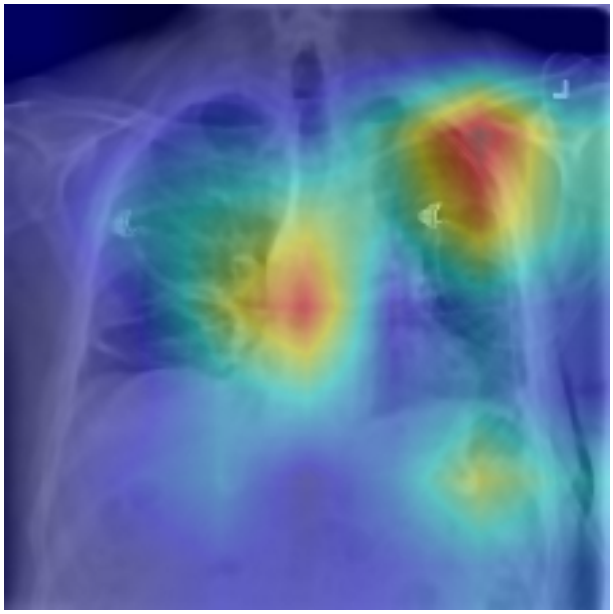
Atelectasis - Region: Left Upper, Right Mid

Thoracic Disease Classification - Diagnostic Report

AI-assisted analysis - not a clinical diagnosis. For decision support only.



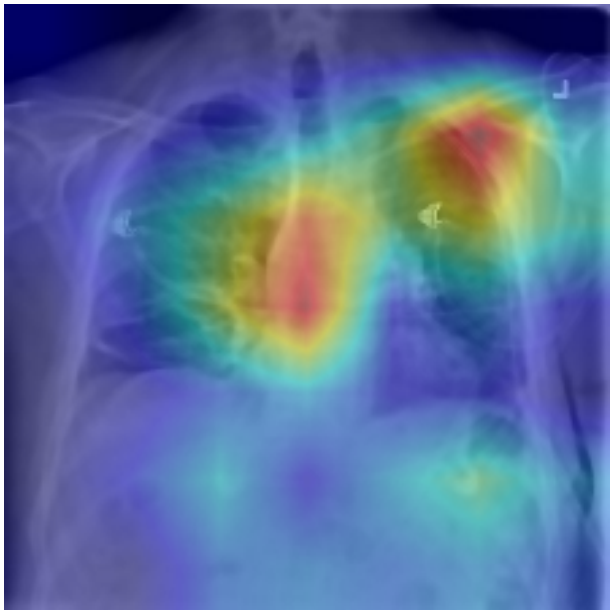
Infiltration - Region: Left Upper, Left Mid



Effusion - Region: Left Upper, Left Mid

Thoracic Disease Classification - Diagnostic Report

AI-assisted analysis - not a clinical diagnosis. For decision support only.



DISCLAIMER: This report is generated by an AI system for decision support purposes only. It is NOT a clinical diagnosis. All findings should be reviewed and confirmed by a qualified radiologist or physician before any clinical action is taken.