

True Data

Generated Data (Diseased)

Generated Data (Normal)

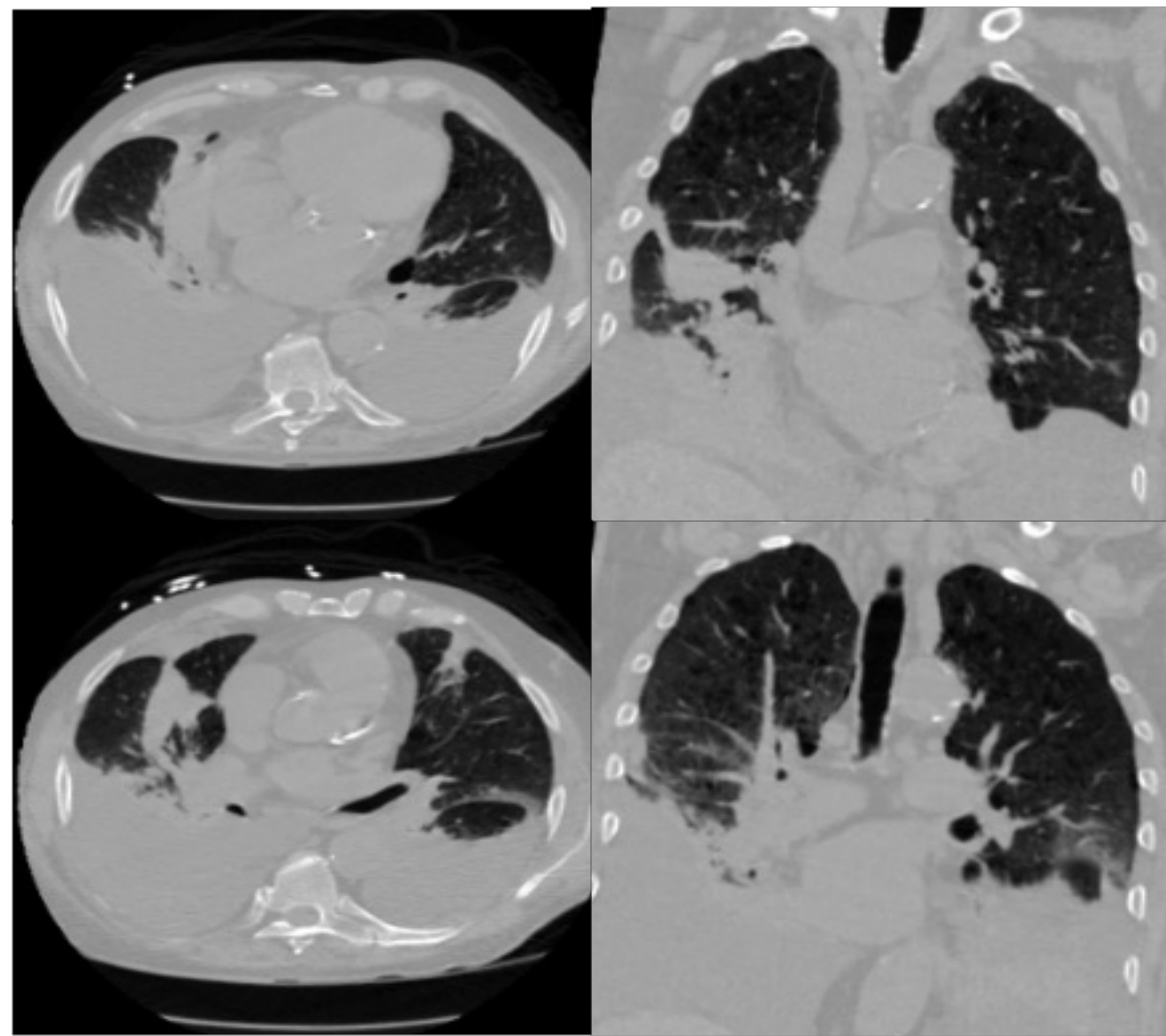

Prompt: **There are large pleural effusions seen.** There is no airspace opacity or pneumothorax. There is no evidence of suspicious pulmonary nodule or mass.

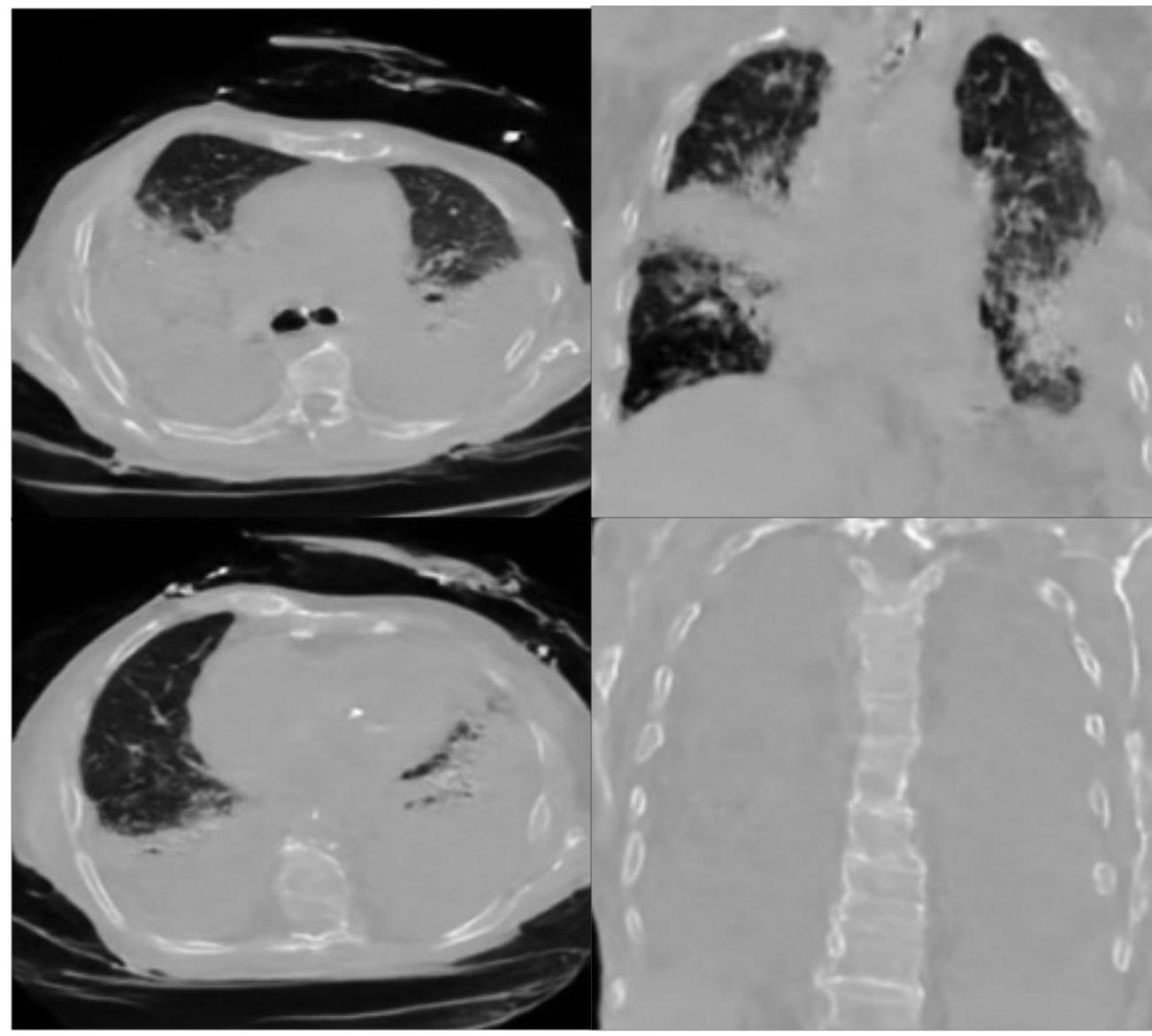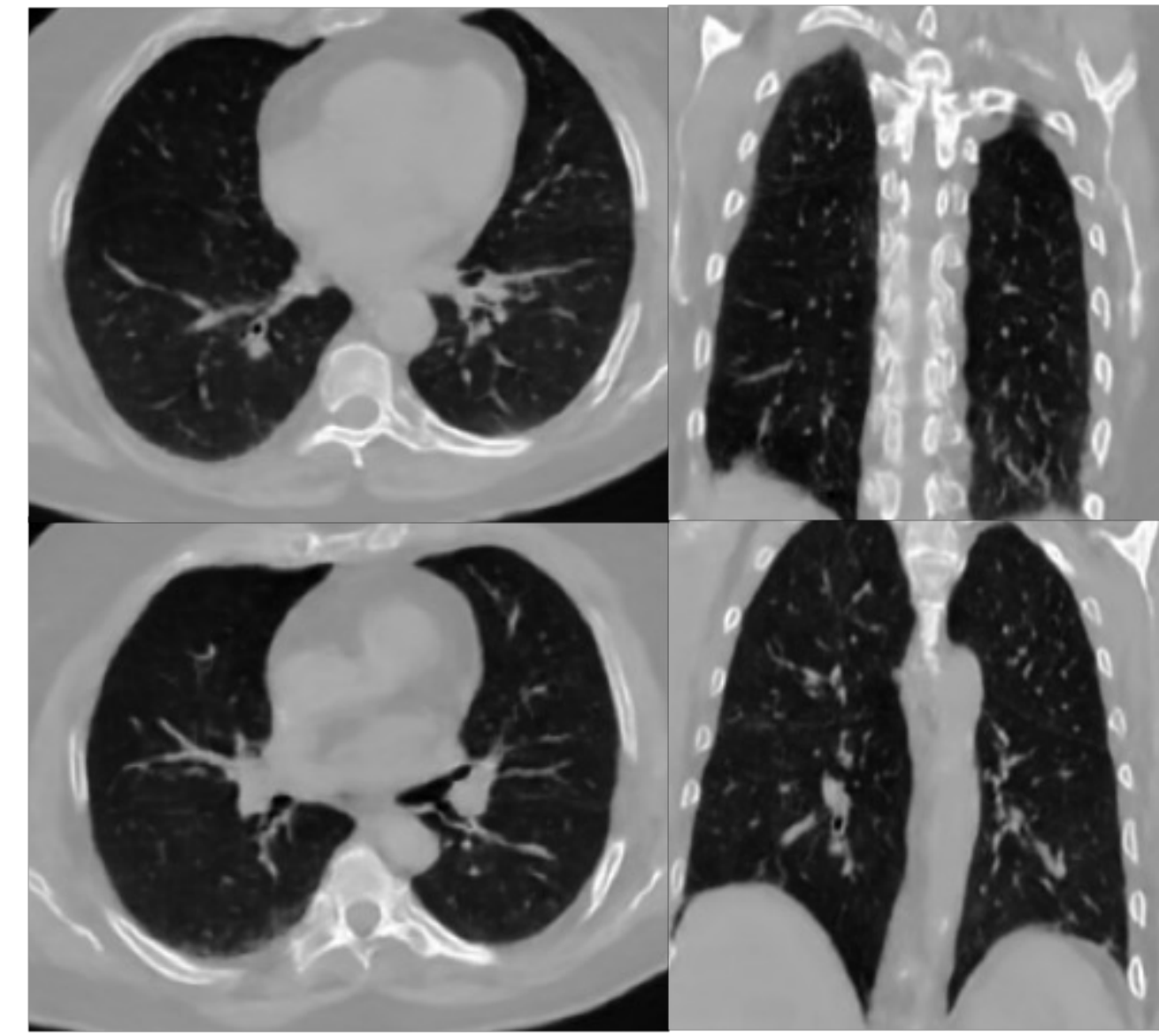

Prompt: **There is no airspace opacity, effusion or pneumothorax.** There is no evidence of suspicious pulmonary nodule or mass.

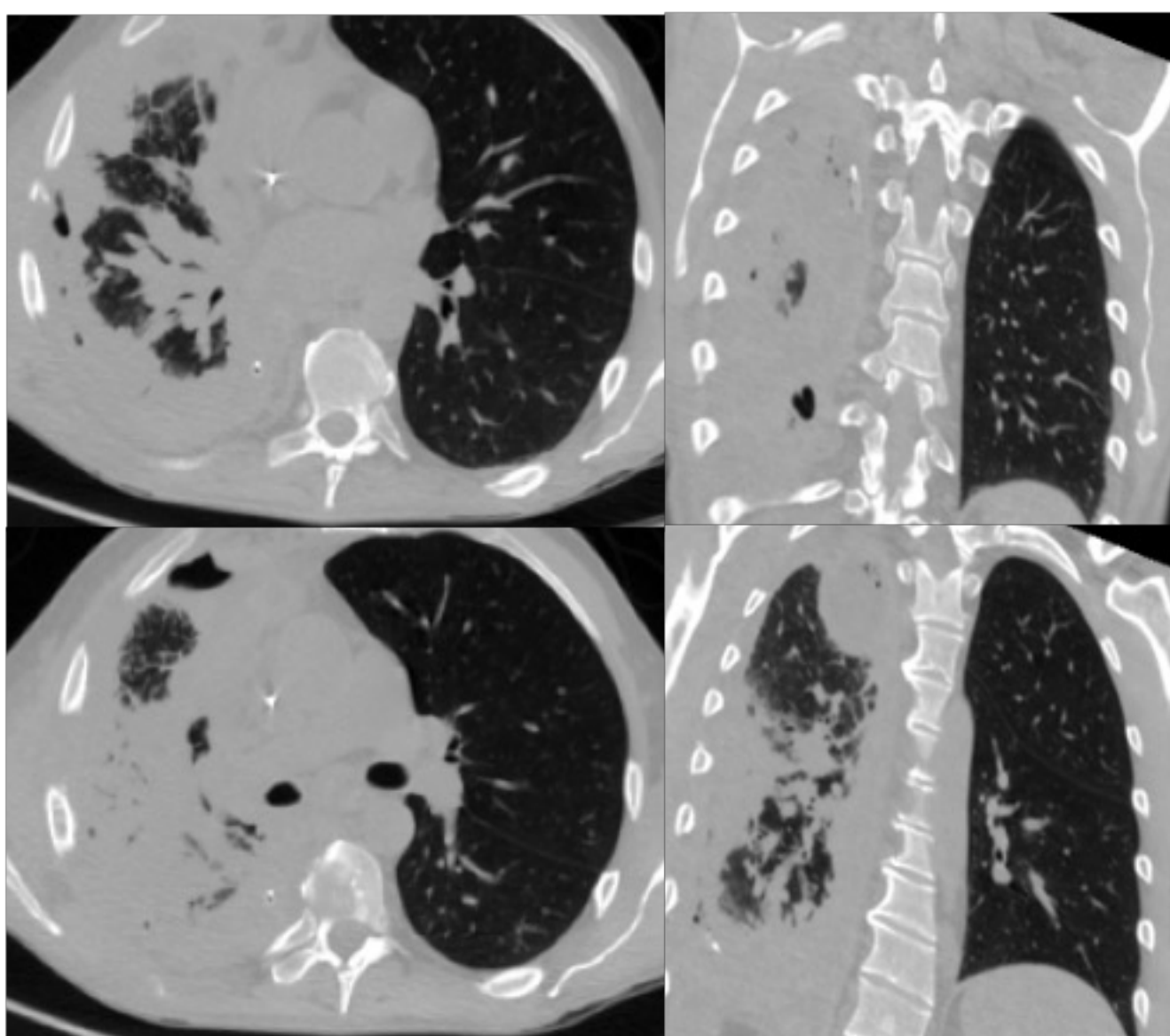

Prompt: **There is extensive consolidation seen.** No pulmonary nodules are noted. Bone windowed images demonstrate no lytic or blastic lesions. No evidence of pulmonary embolus.

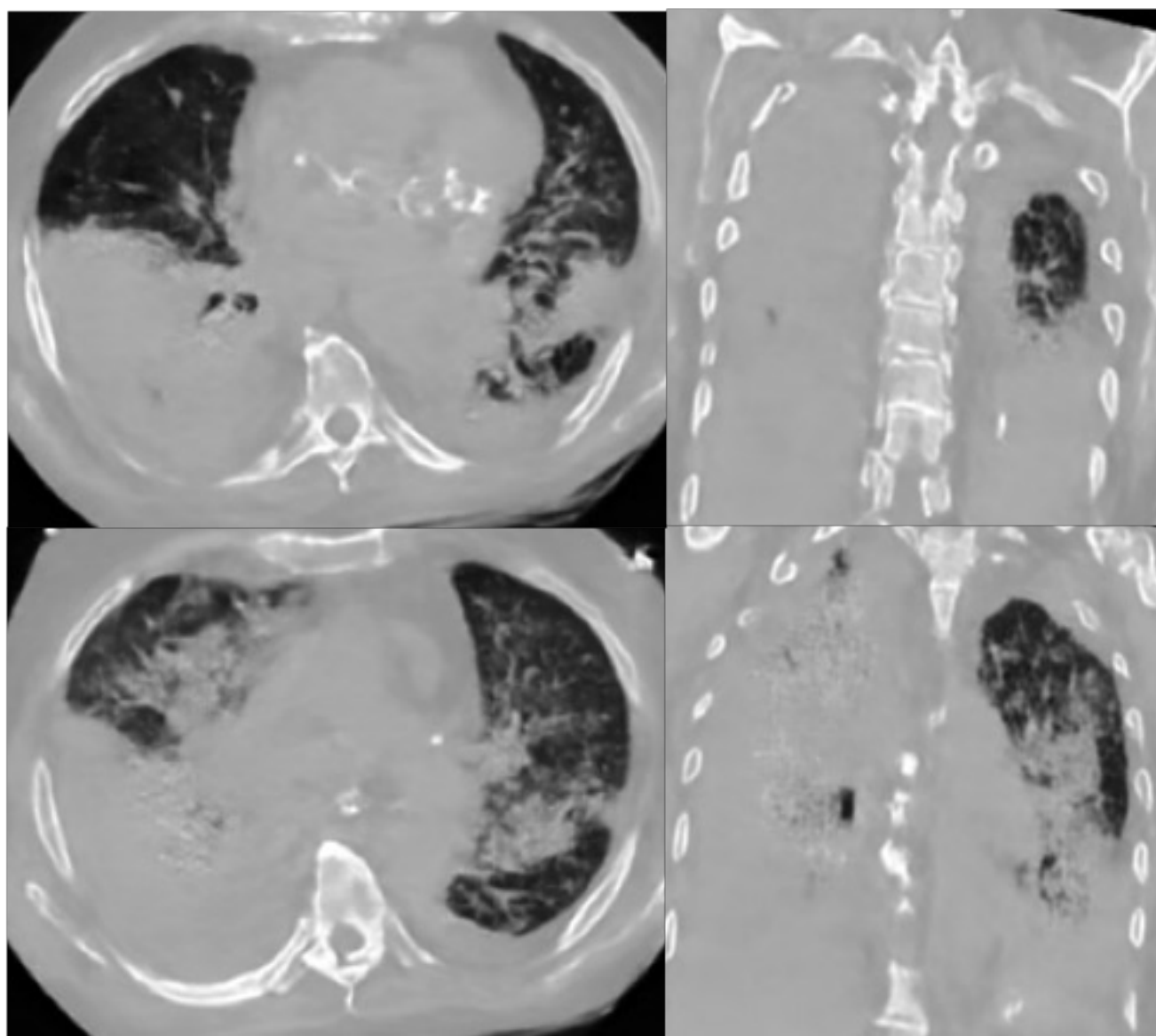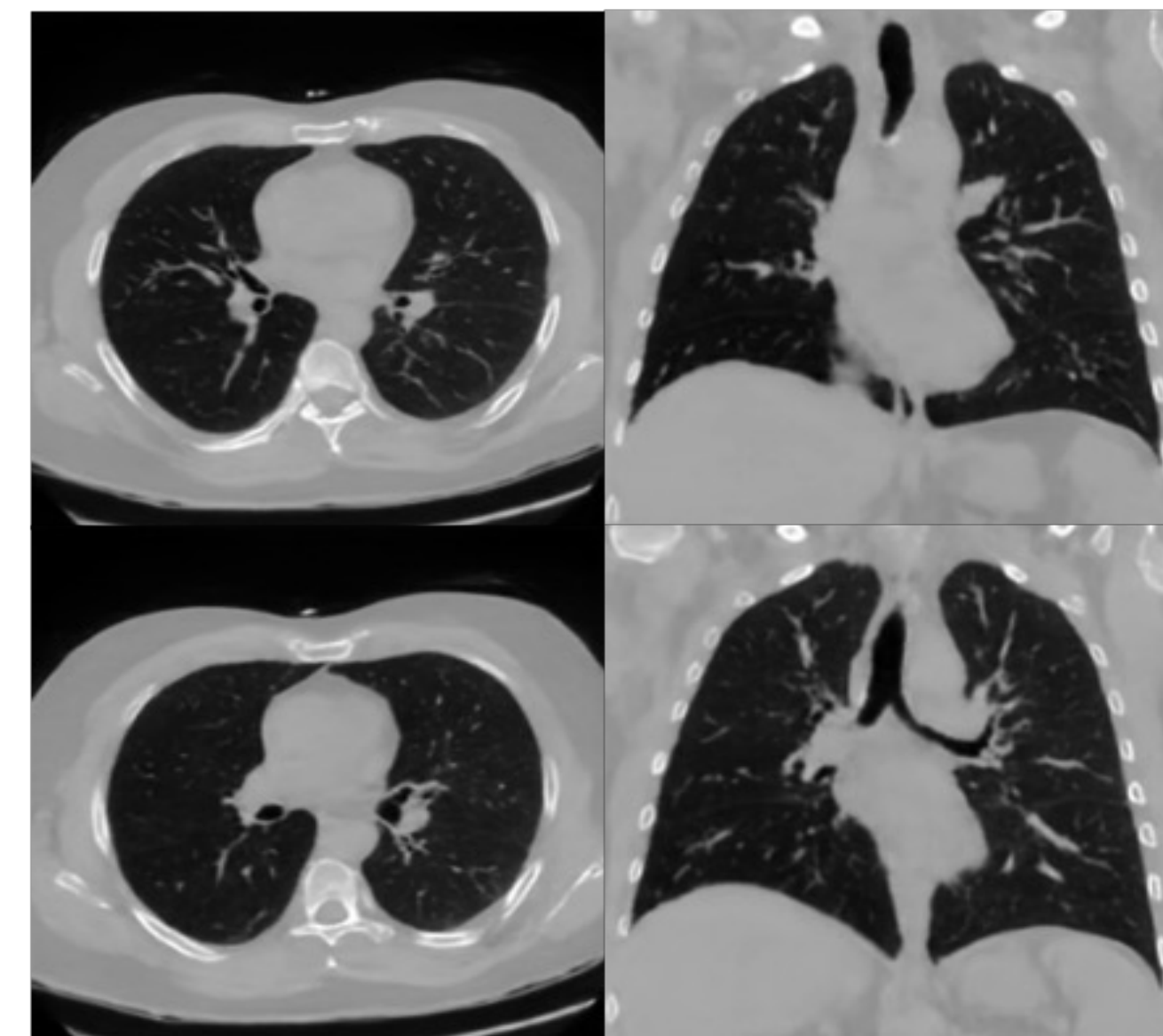

Prompt: **No consolidation is identified.** No pulmonary nodules are noted. Bone windowed images demonstrate no lytic or blastic lesions. No evidence of pulmonary embolus.

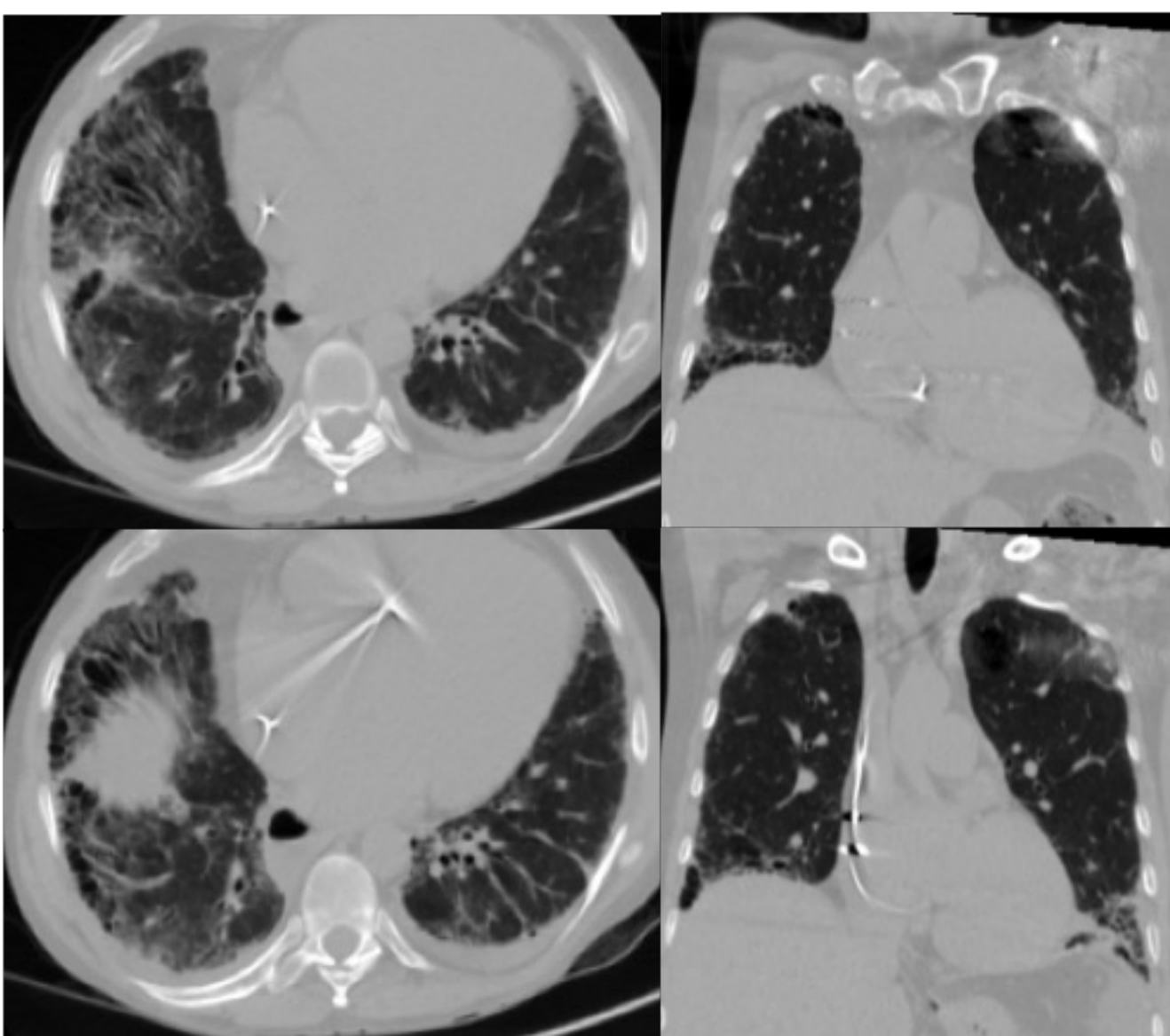

Prompt: There is no significant mediastinal lymphadenopathy. **There is moderate cardiomegaly.** The visualized upper abdominal organs are unremarkable. There is minimal perihepatic free fluid.

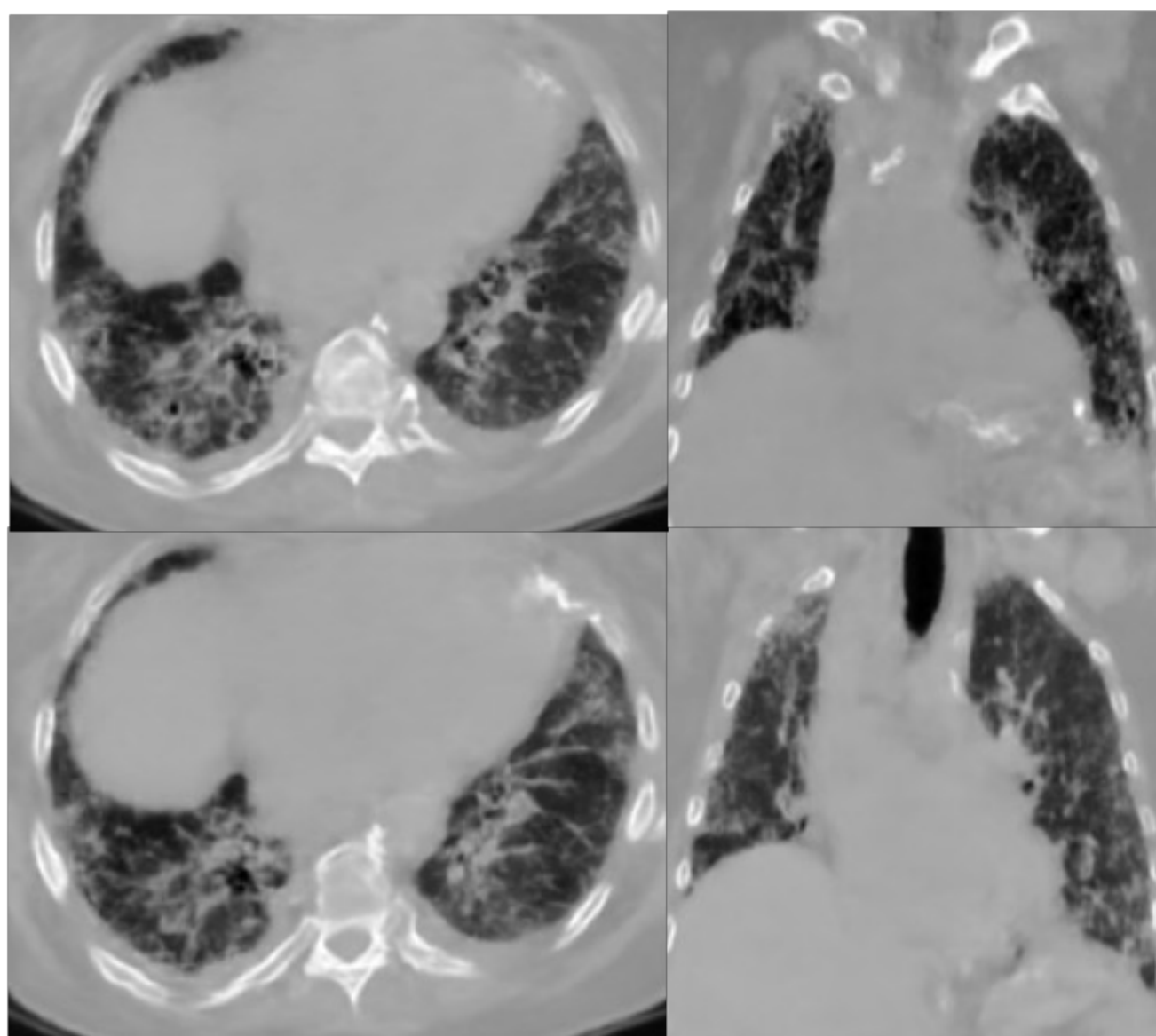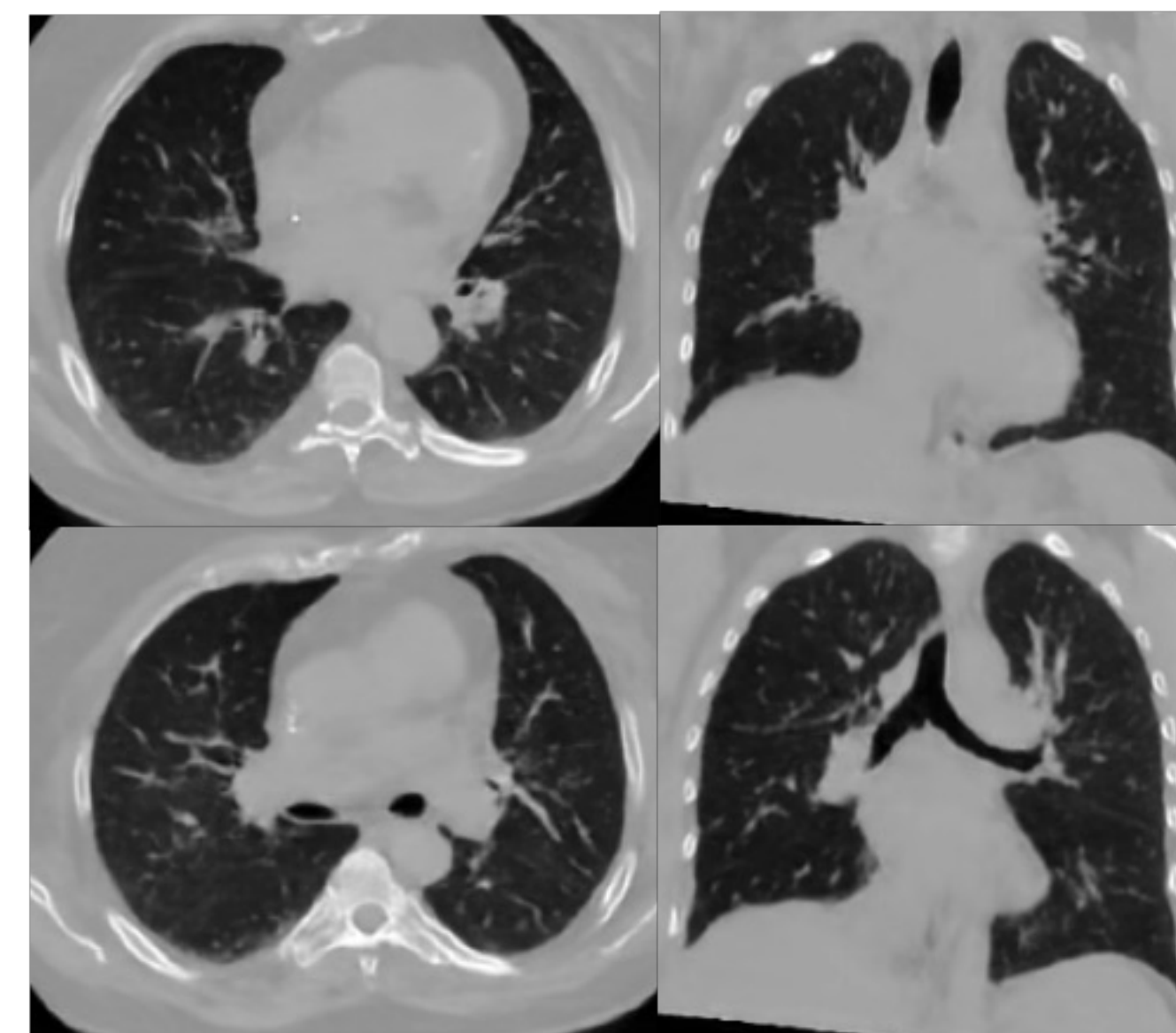

Prompt: There is no significant mediastinal lymphadenopathy. **There is no cardiomegaly.** The visualized upper abdominal organs are unremarkable. There is minimal perihepatic free fluid.