## KALLISTO POLYA LOG



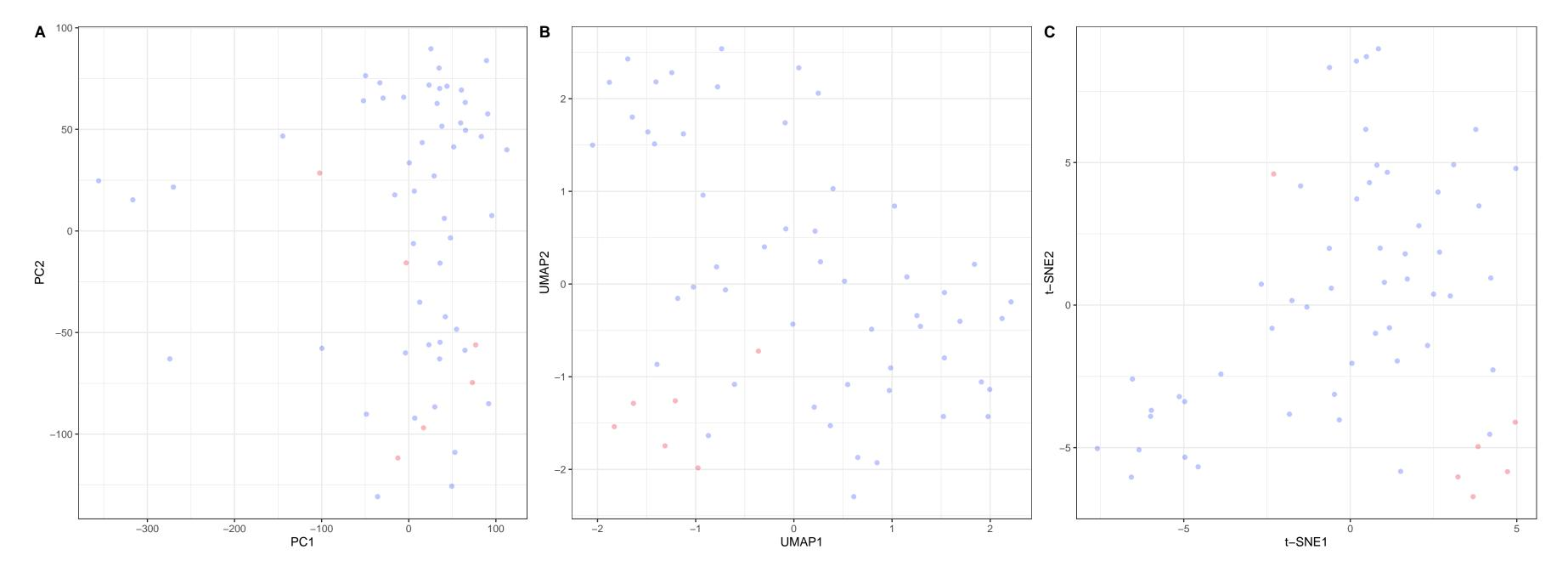

## broad\_histology

- Diffuse astrocytic and oligodendroglial tumor
- Embryonal tumor