t-SNE2



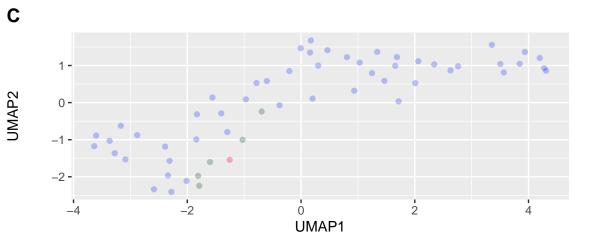

## broad\_histology

- Diffuse astrocytic and oligodendroglial tumor
- Embryonal tumor
- NOS Embryonal tumor