RSEM POLYA NONE



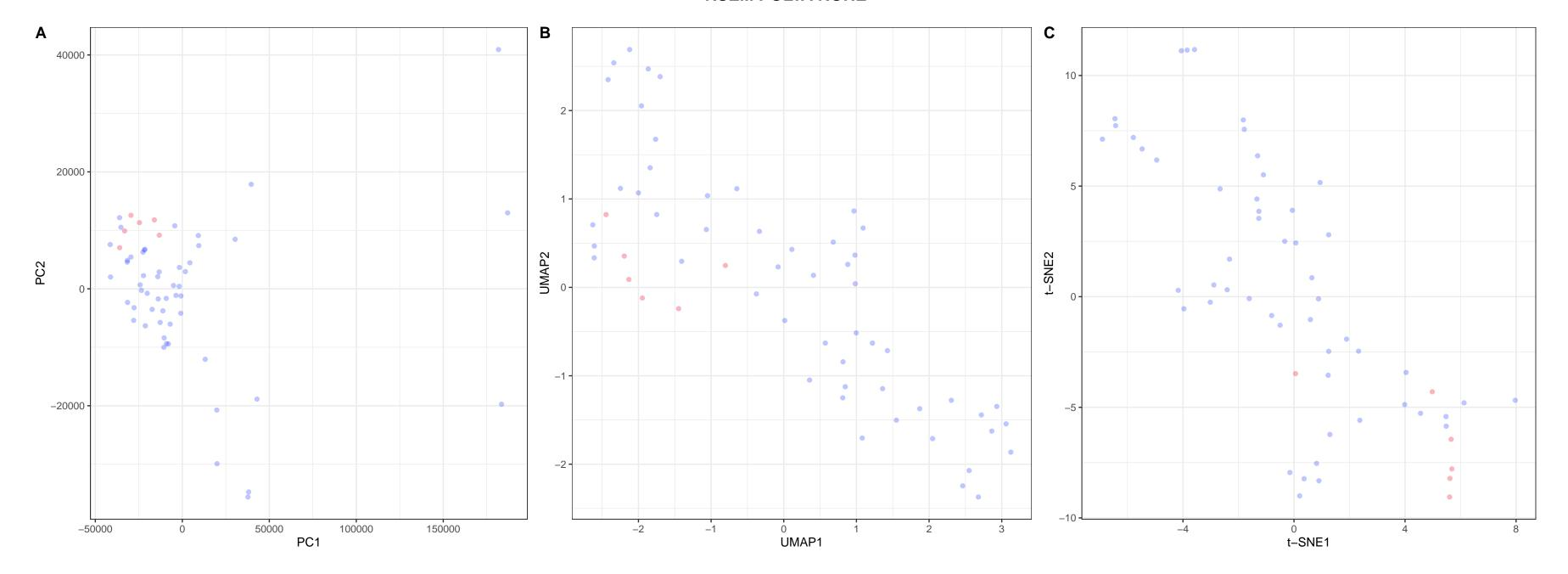

broad_histology

- Diffuse astrocytic and oligodendroglial tumor
- Embryonal tumor