Right Primary_Visual_Cortex_Binocular_Area



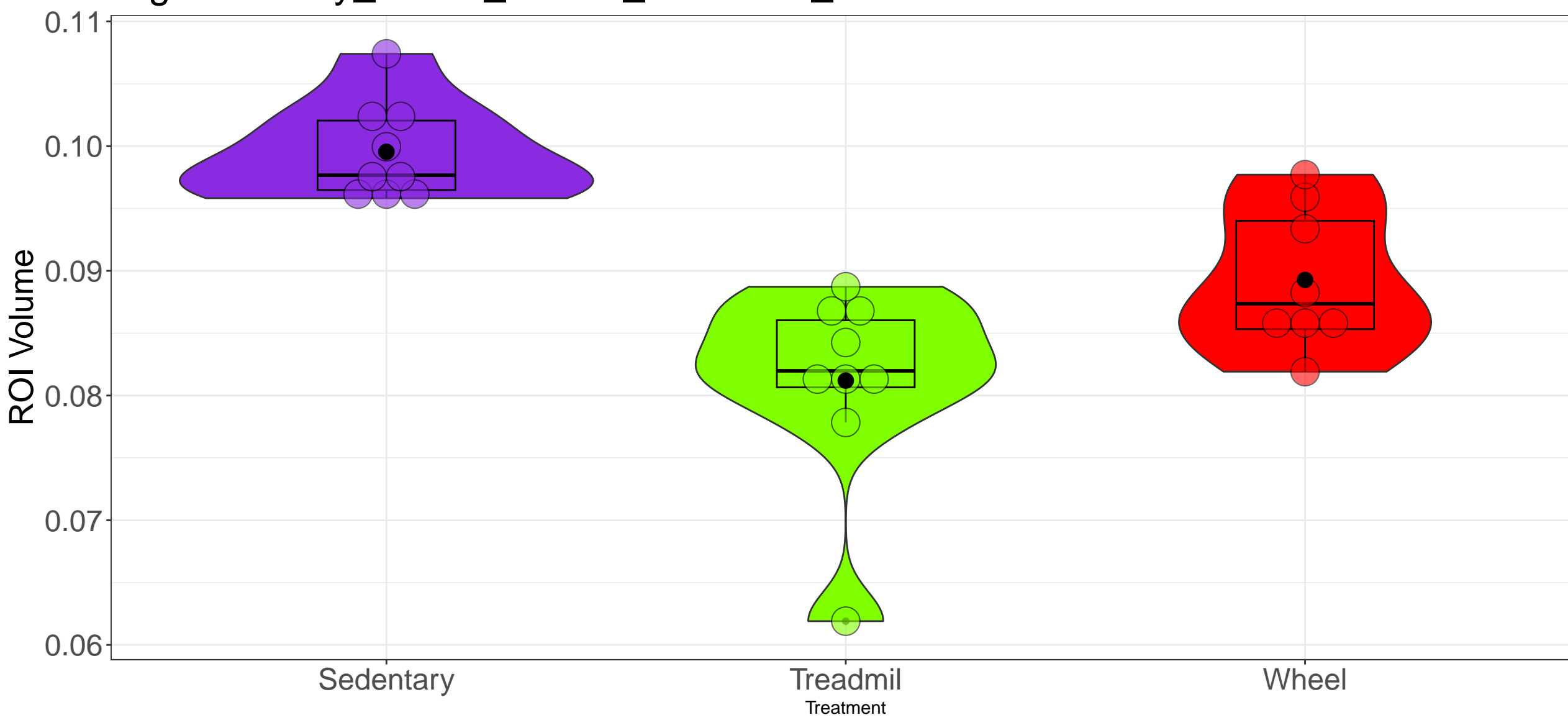

Left Hippocampus



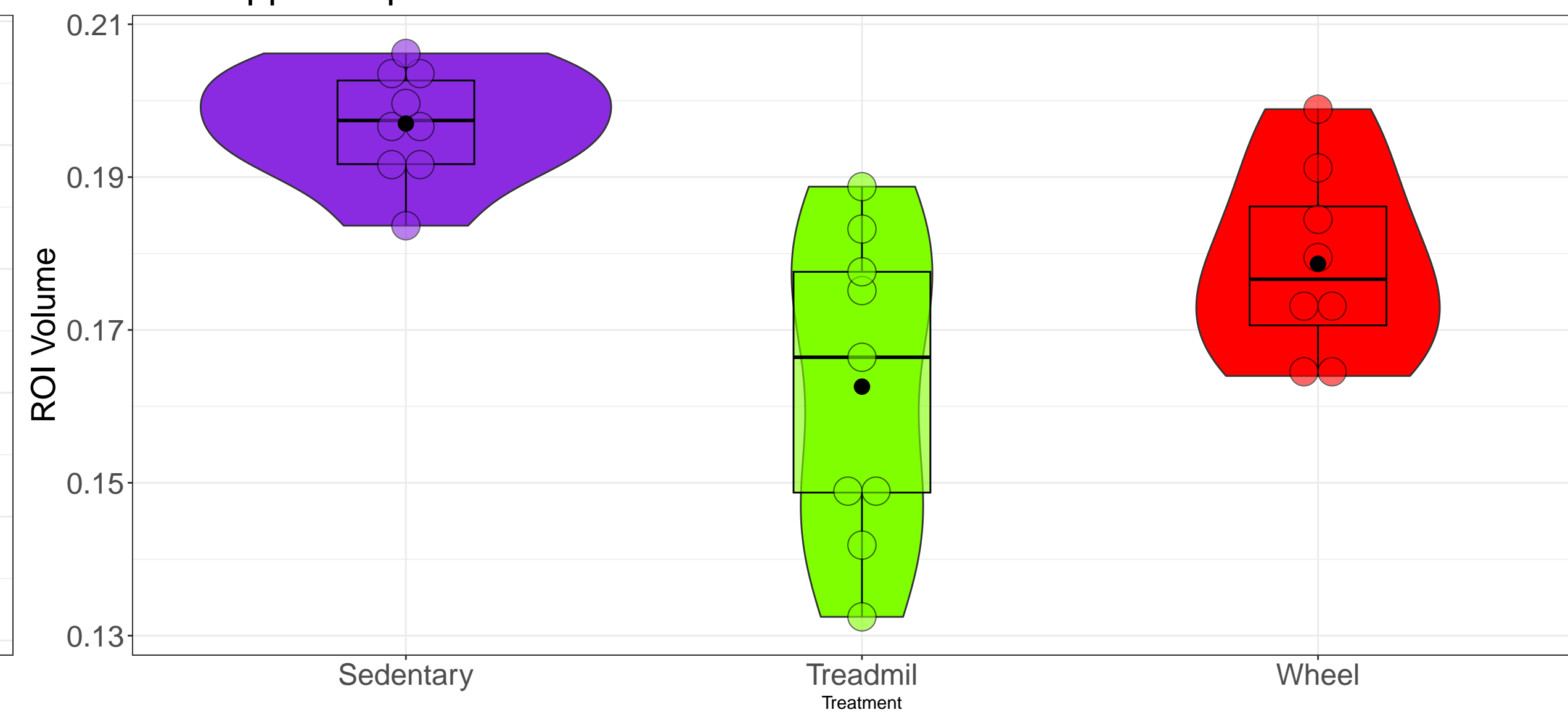

Left Periaqueductal_Grey



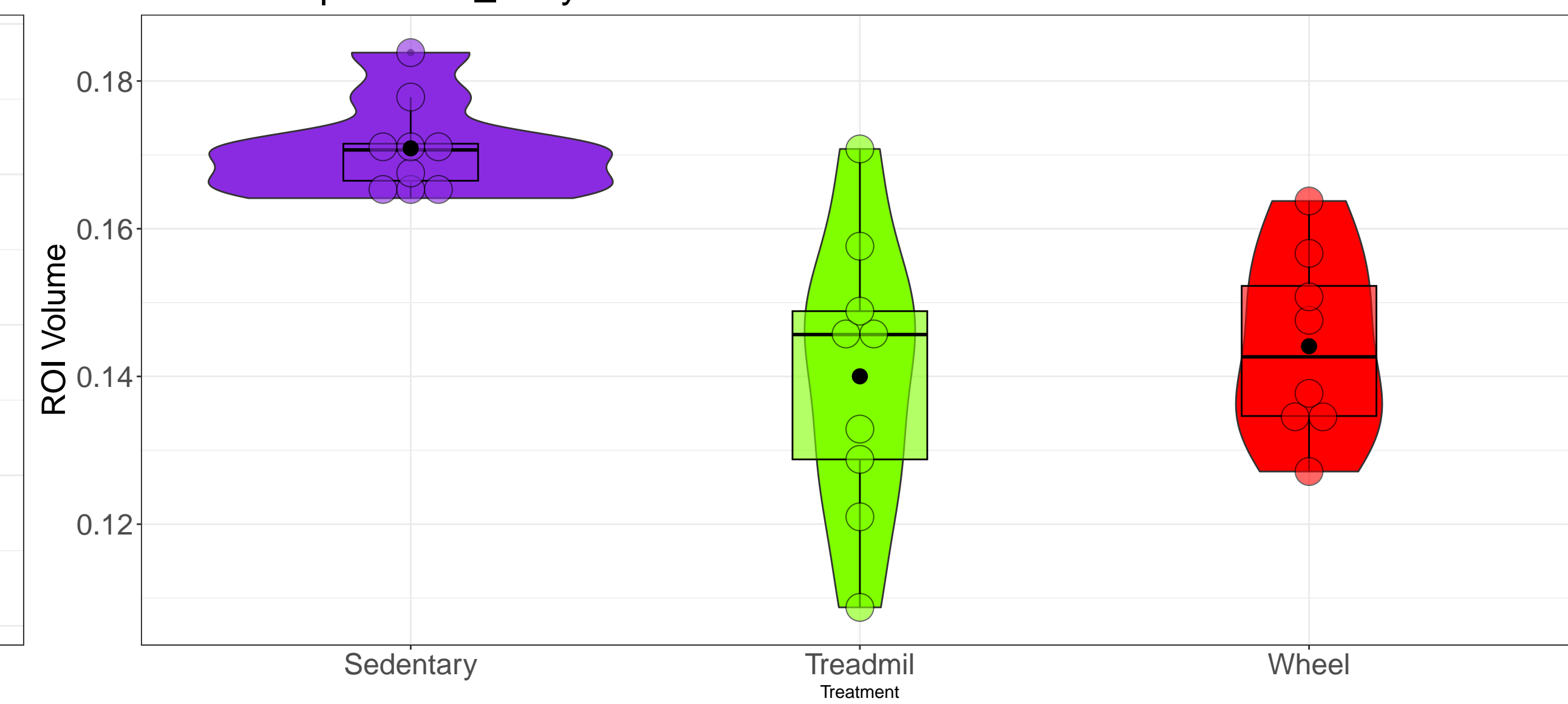

Left Cuneiform_Nucleus



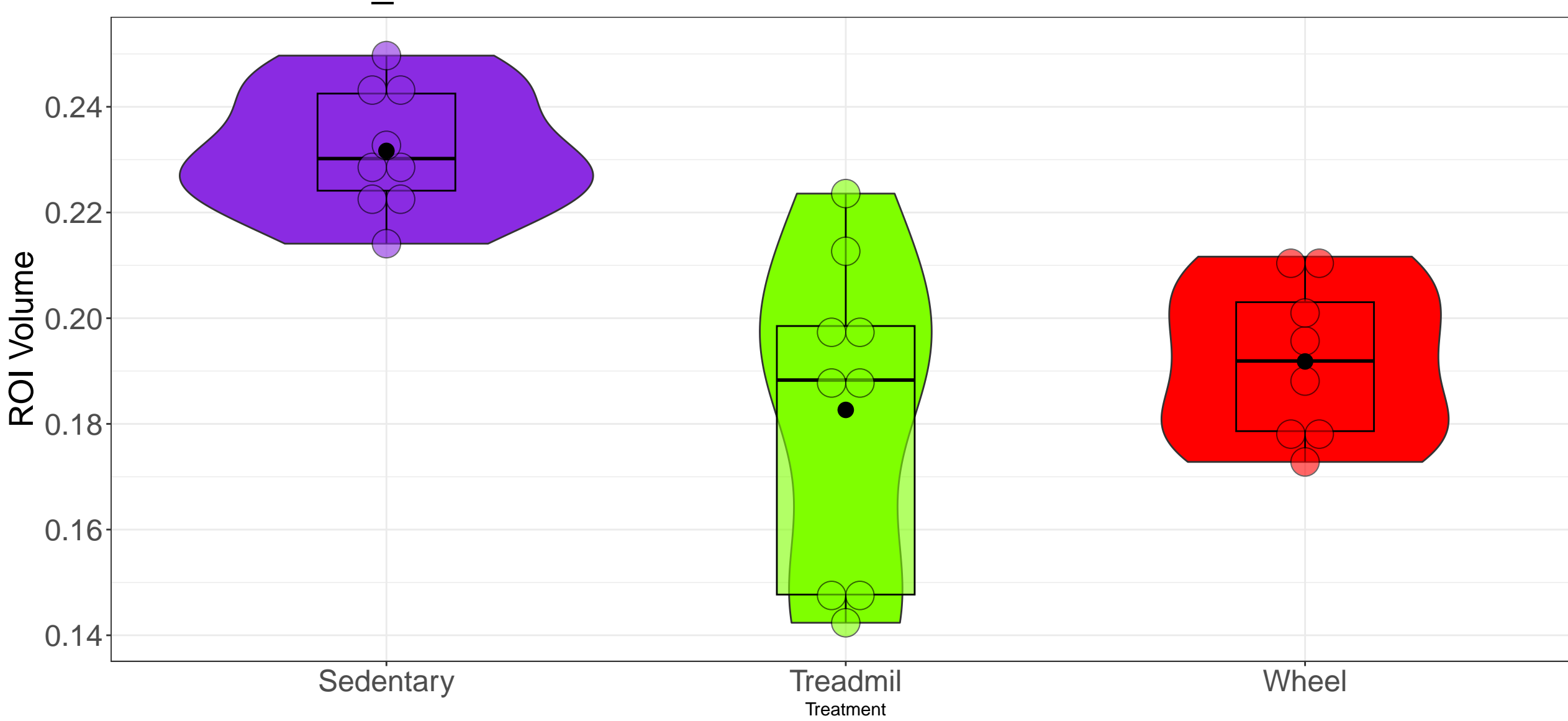

Left Pedunculotegmental_Medial_Paralemniscial_and_Supratrigeminal_Nuclei



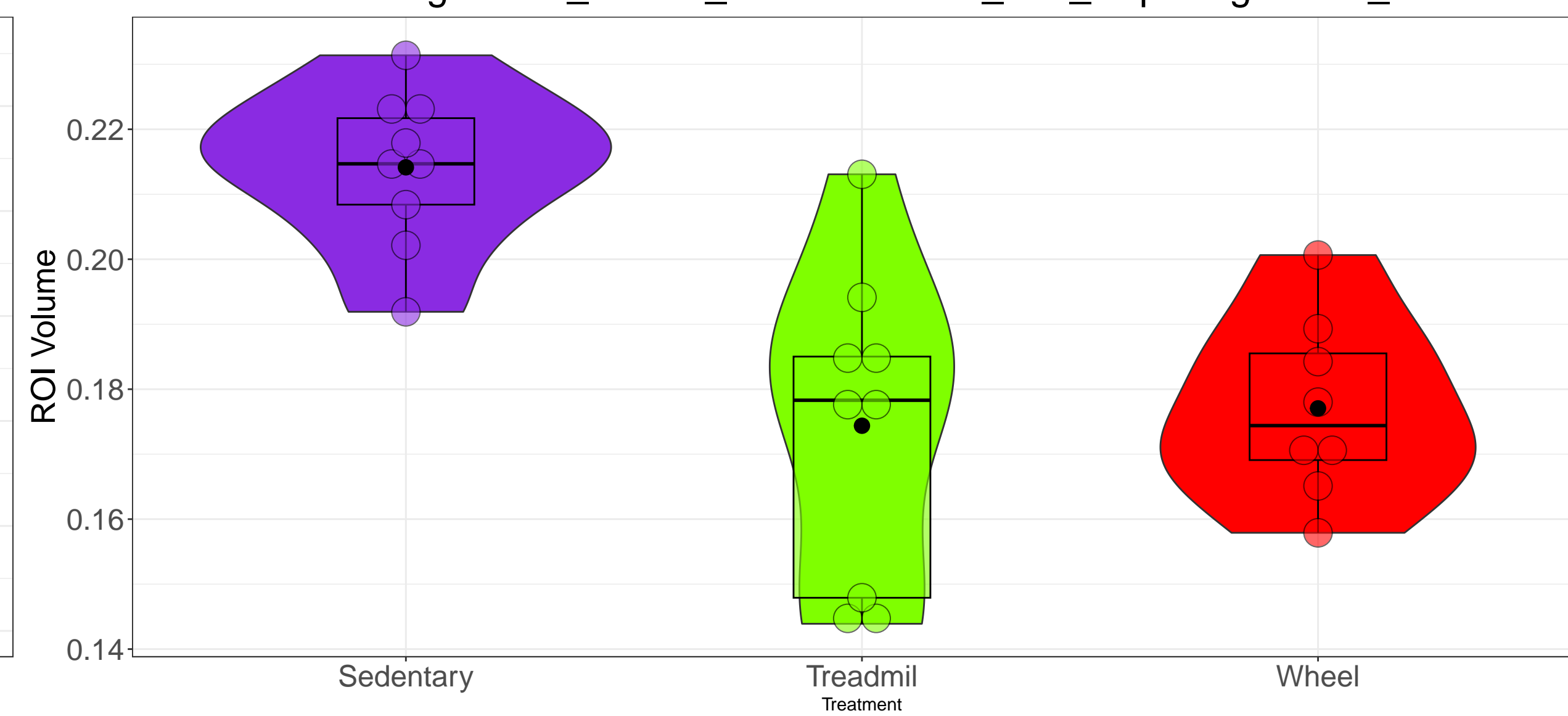

Left Dorsal_Acoustic_Stria



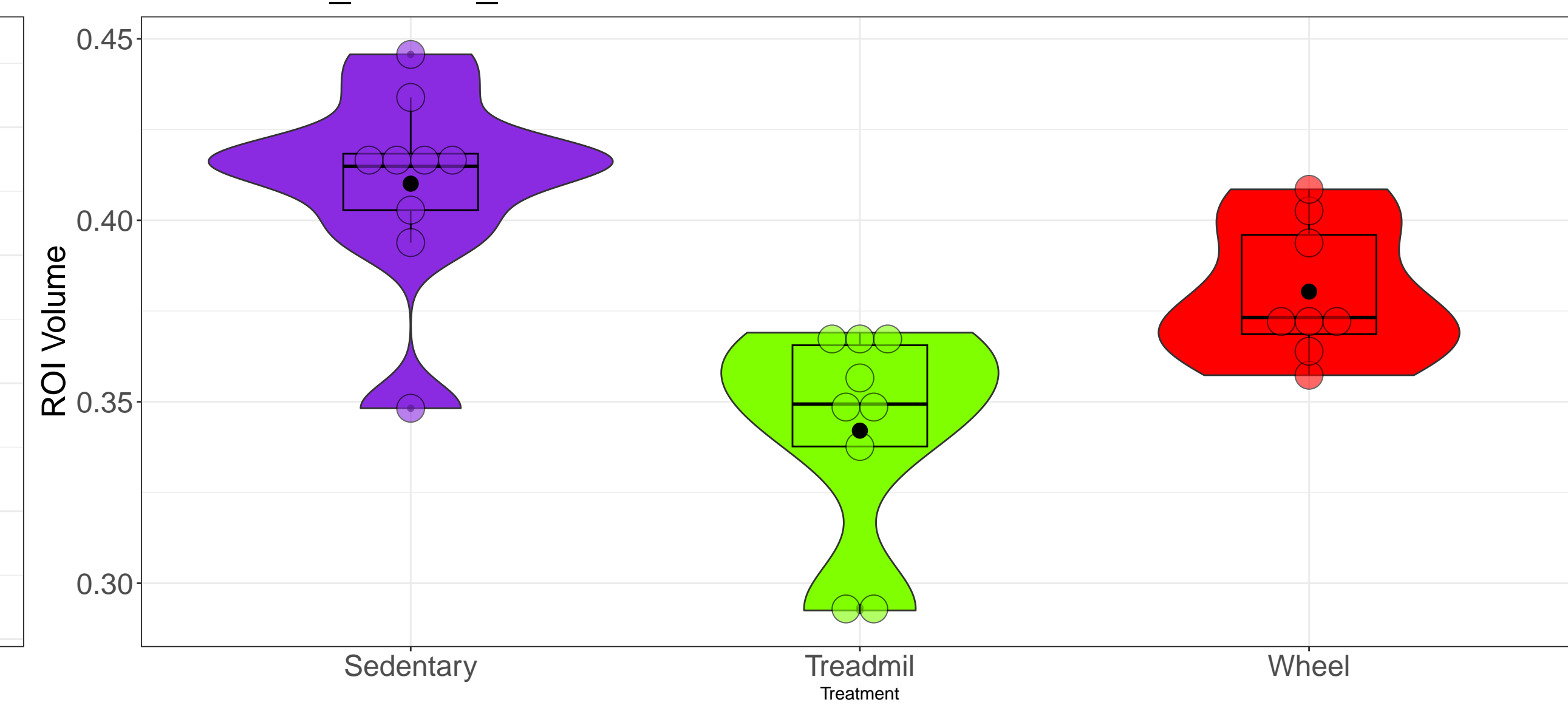

Left Basal Lateral Amygdala



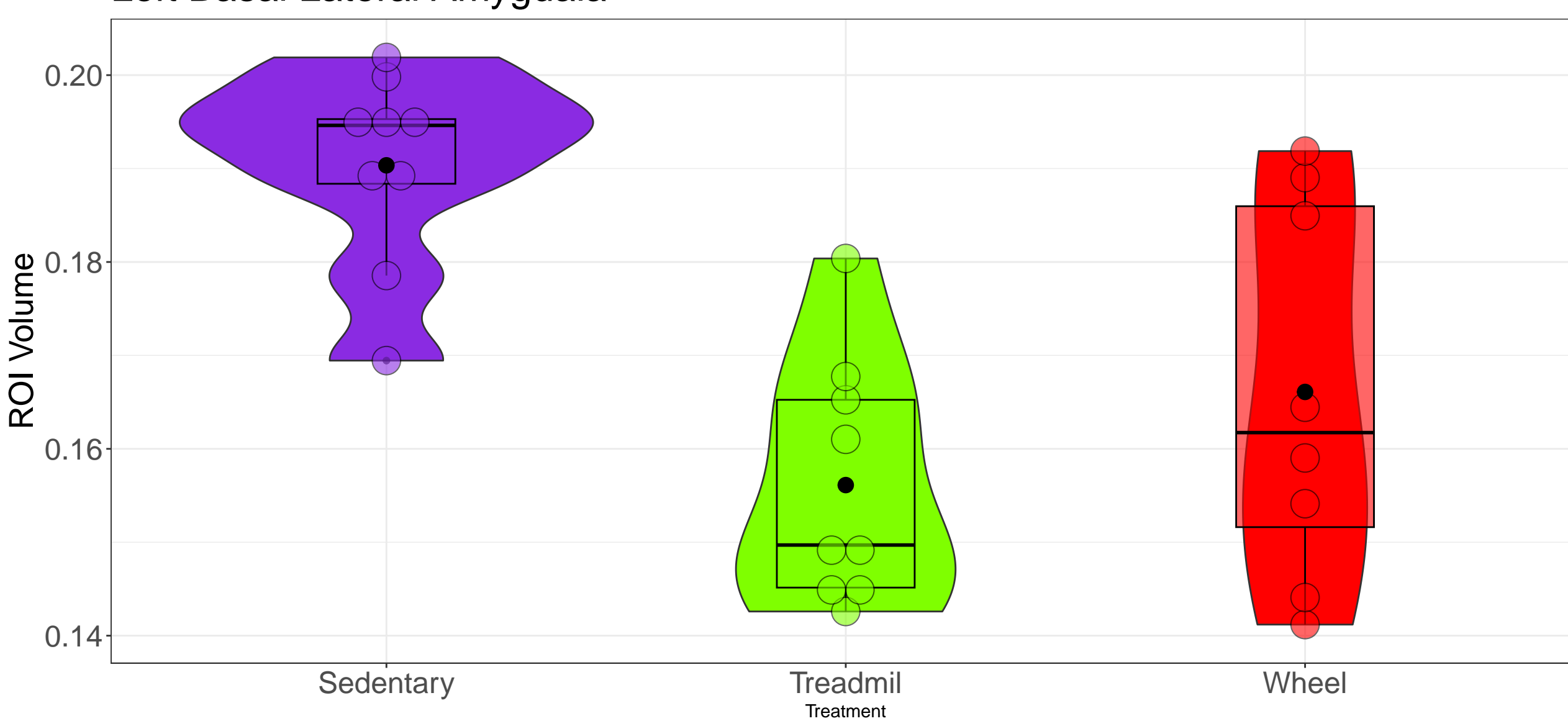

Right Periaqueductal_Grey



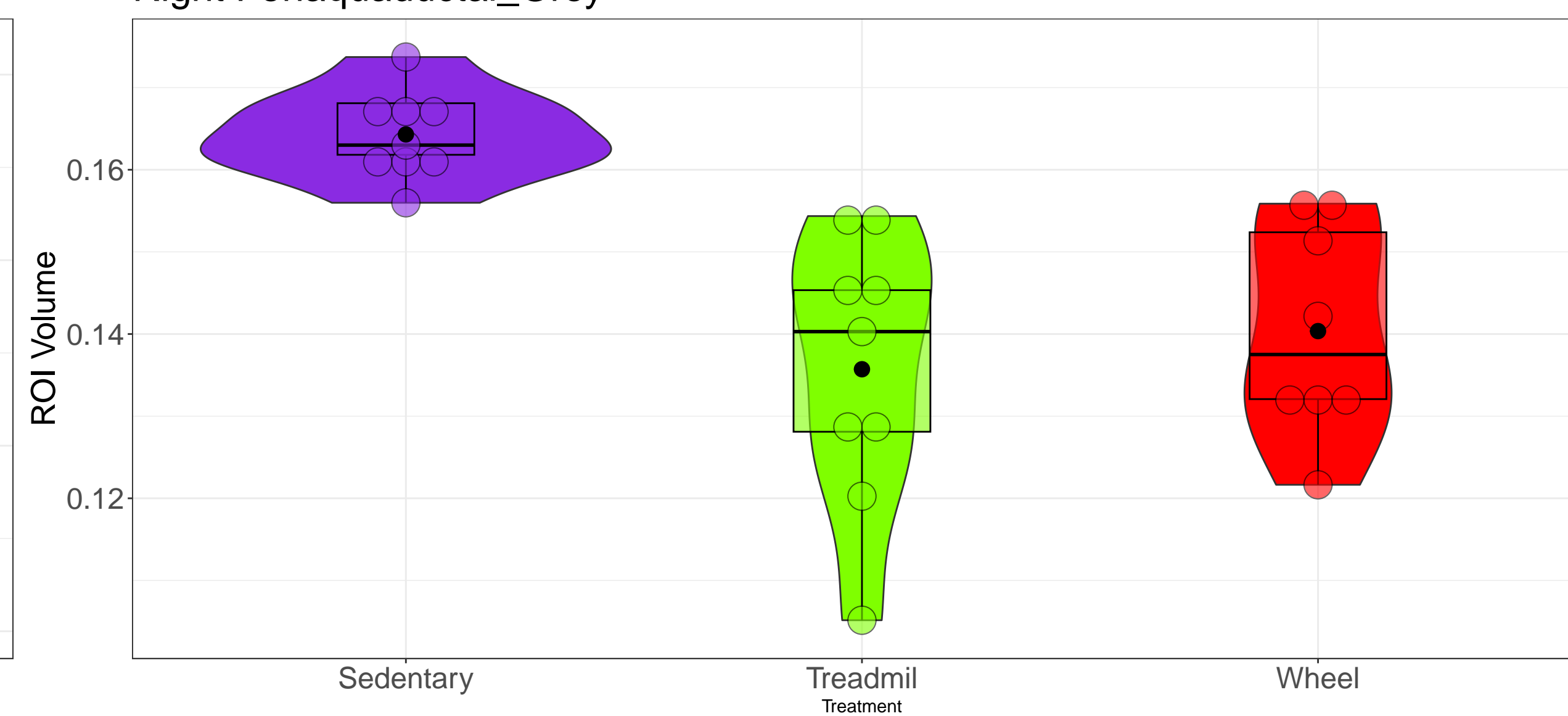

Right Subbrachial_Nucleus_and_Peripeduncular_Nucleus



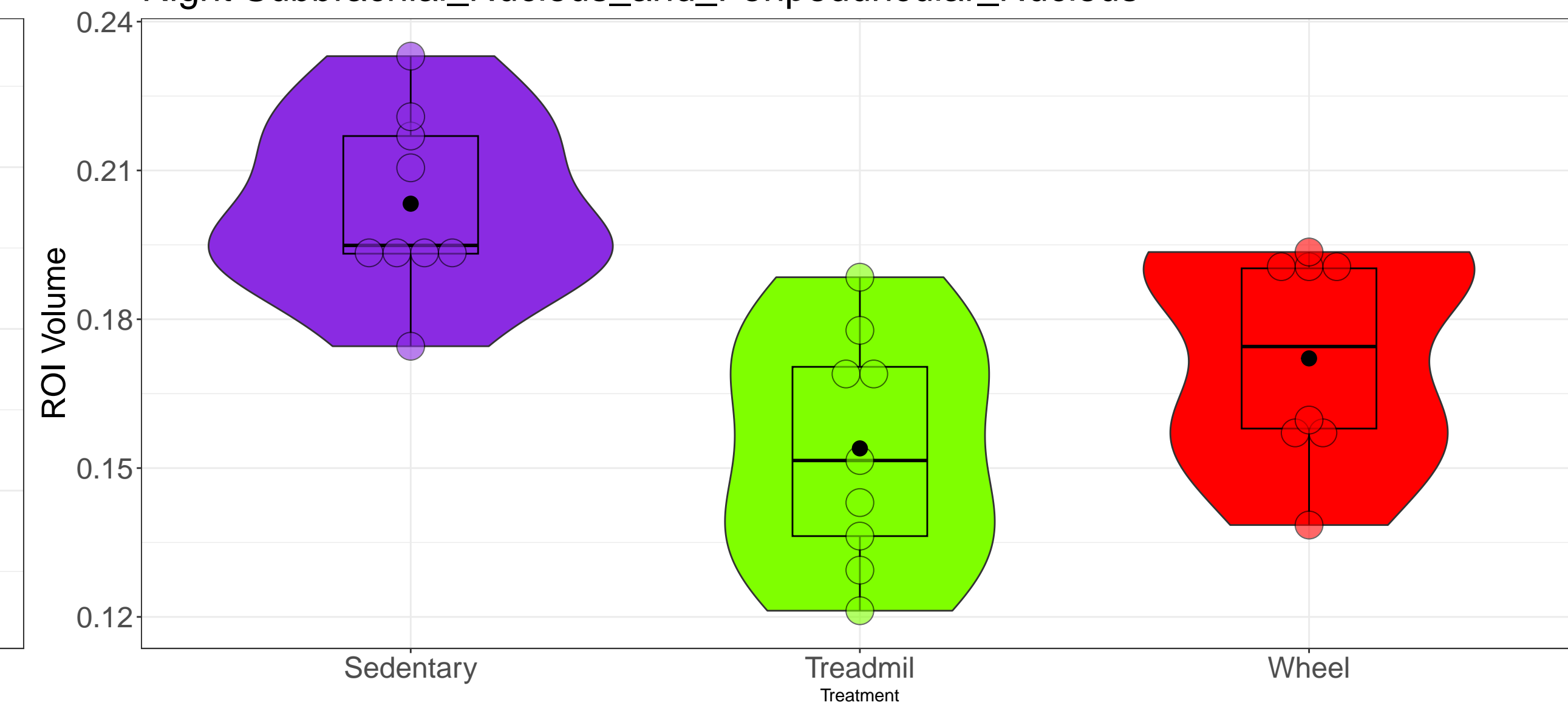

treatment  Sedentary  Treadmil  Wheel