patient002 — ES: watertight LV shells and short-axis cross-sections

CardioSDF reconstruction — cut-away
epicardium sectioned and capped; endocardium inside



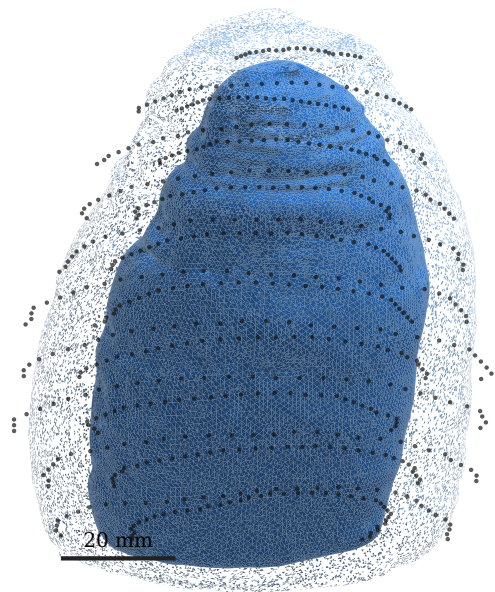

Segmentation surfaces — cut-away
epicardium sectioned and capped; endocardium inside



CardioSDF — basal



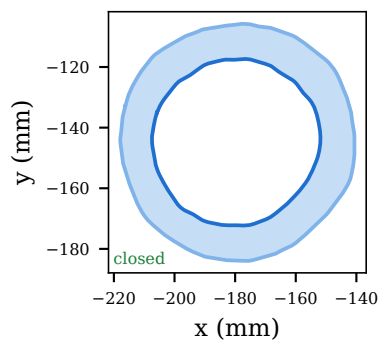

Segmentation — basal



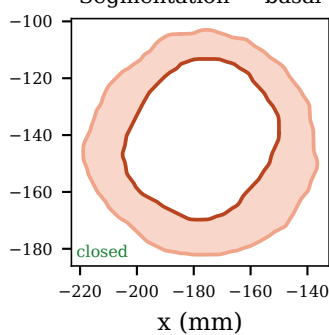

CardioSDF — mid



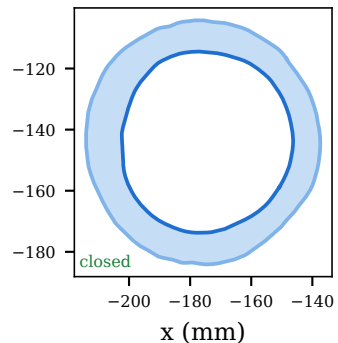

Segmentation — mid



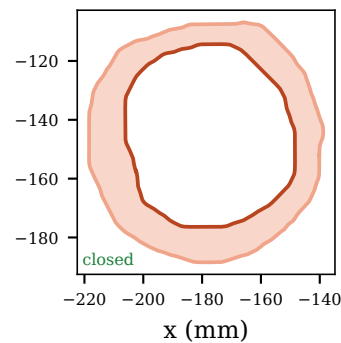

CardioSDF — apical



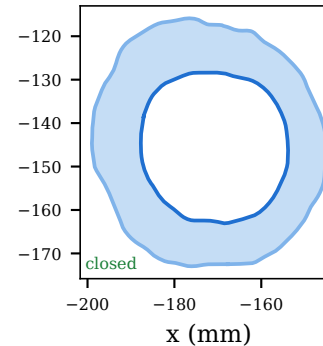

Segmentation — apical



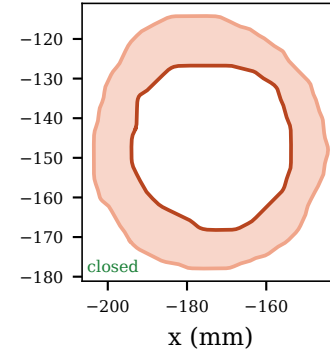

— CardioSDF endocardium — CardioSDF epicardium — Segmentation endocardium — Segmentation epicardium • Input SAX contours