SAX acquisition planes



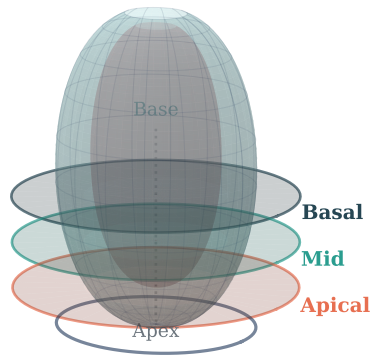

Basal



Mid-cavity



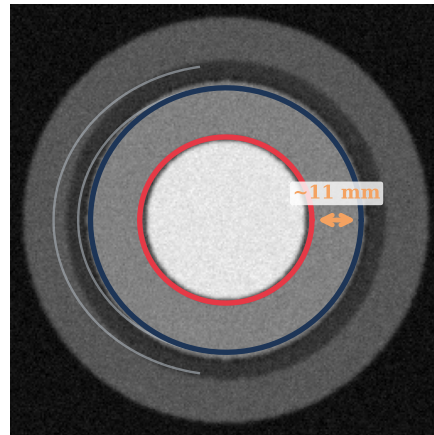

Apical



— Endocardium — Epicardium + Wall thickness