275
Years

Angsuman das
Male

09-Mar-22 6:43:44 PM

Rate	77	. Sinus rhythm.....normal P axis, V-rate 50- 99
PR	136	. Consider right atrial enlargement.....P >0.24mV limb lead
QRSD	85	. ST elev, probable normal early repol pattern.....ST elevation, age<55
QT	378	
QTc	428	

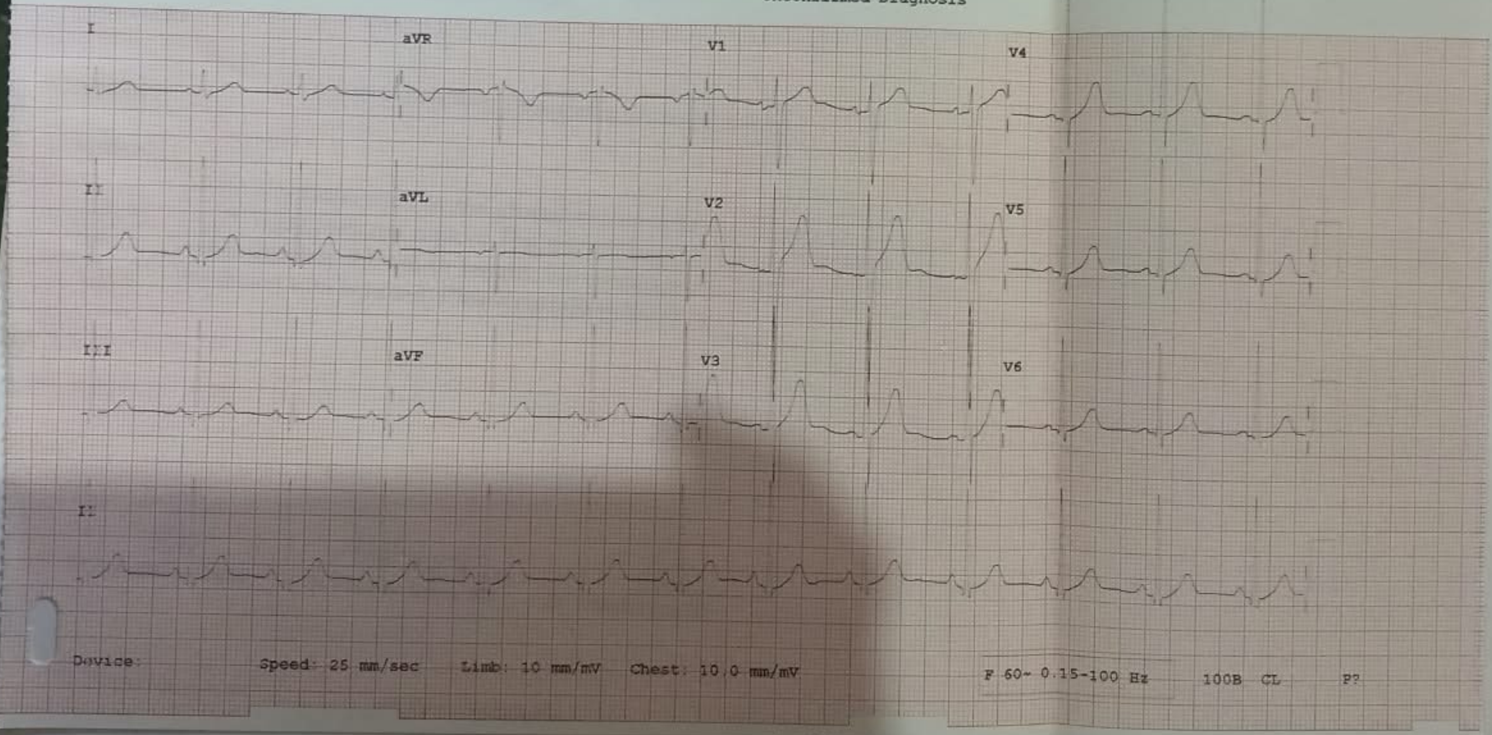
--AXIS--

P	70
QRS	77
T	63

- OTHERWISE NORMAL ECG -

12 Lead: Standard Placement

Unconfirmed Diagnosis



Device:

Speed: 25 mm/sec Limb: 10 mm/mV Chest: 10.0 mm/mV

F 60- 0.15-100 Hz 100B CL P?