Svaly ramenného pletenca

Ing. Bc. Jana Korcová LLm PhD.

2022

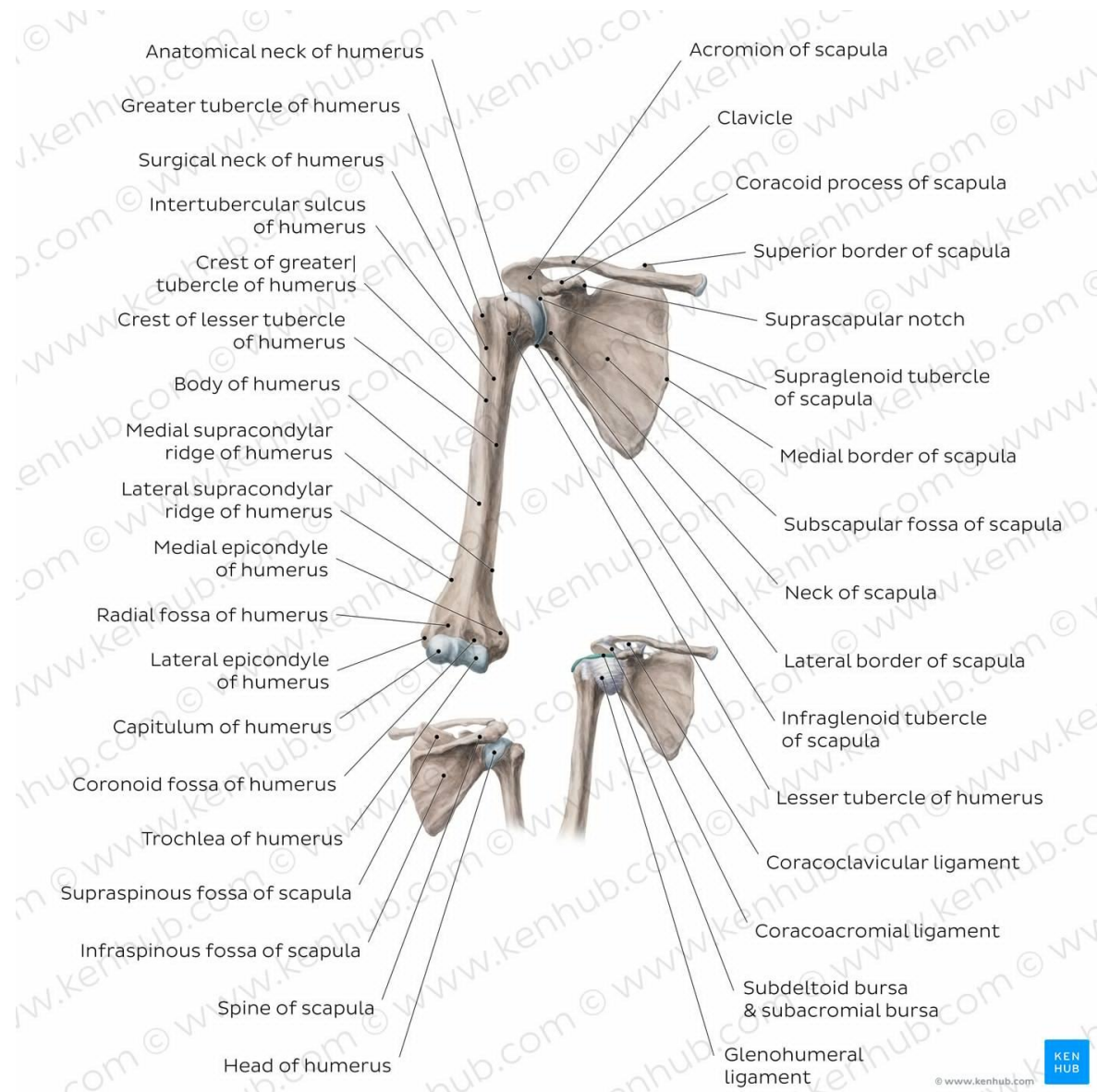

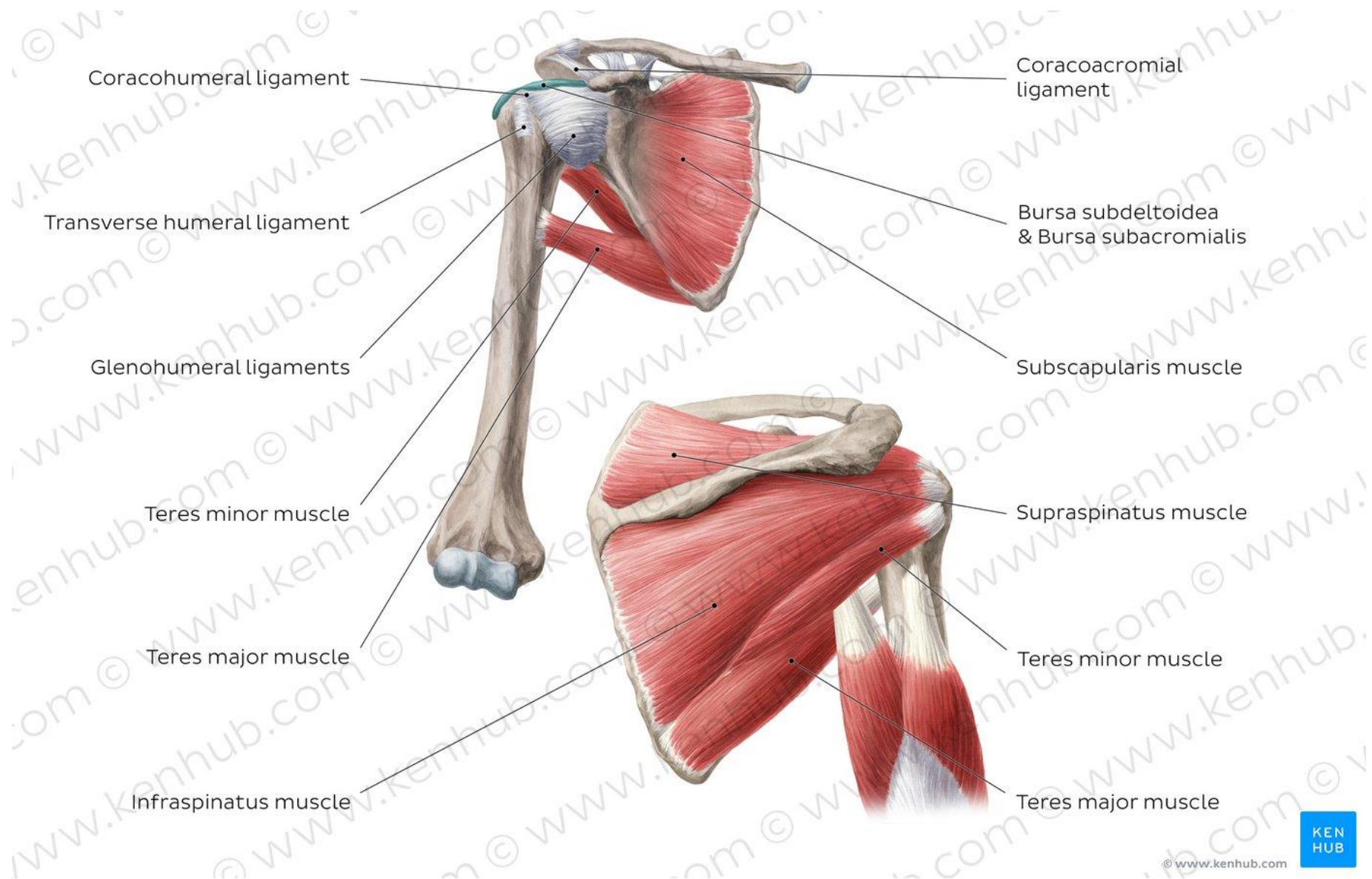

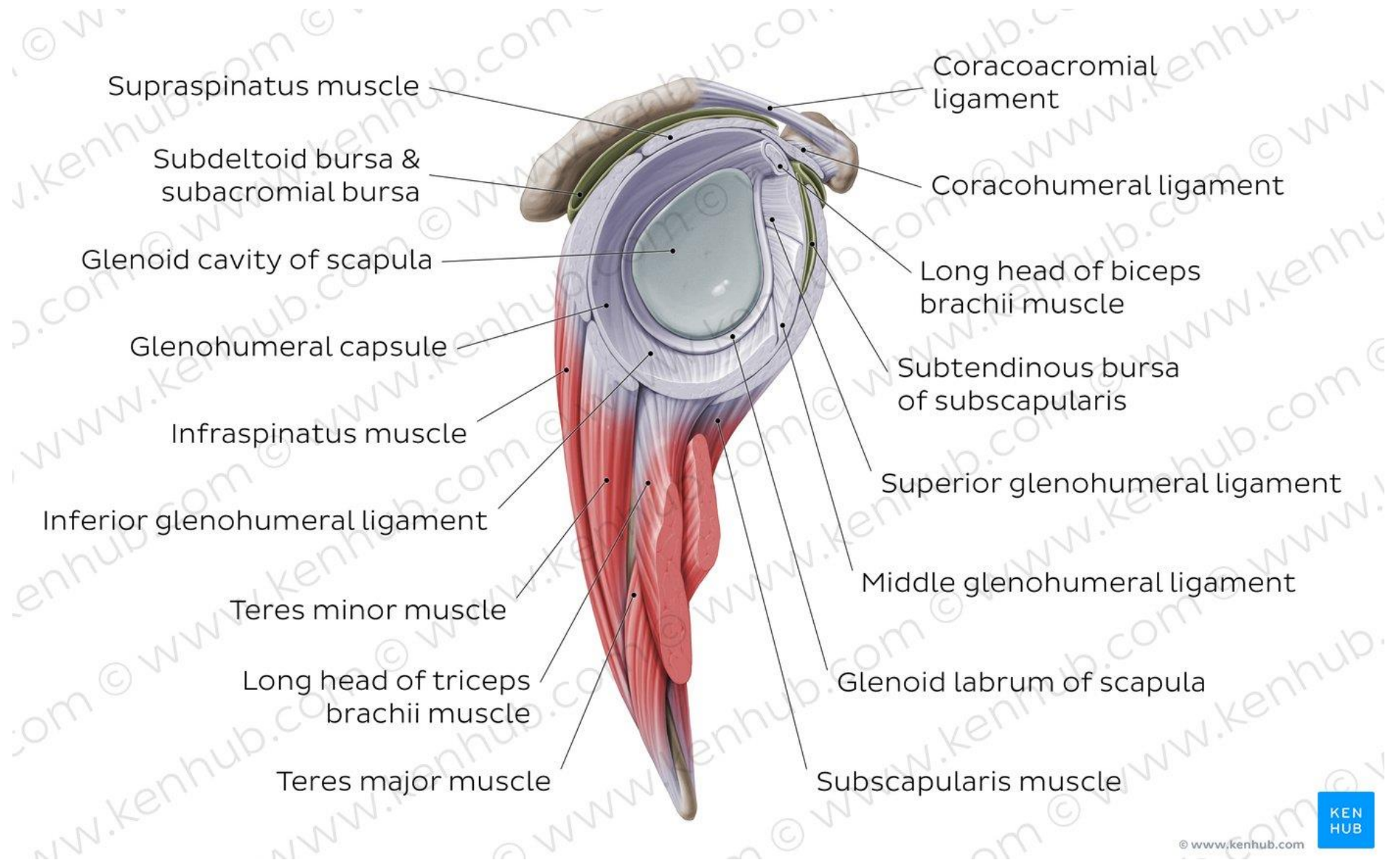

M. Deltoideus

- O: laterálna 1/3 clavicyly, acromion a spina scapulae
- Ú: tuberositas deltoidea humeri
- I: nervus axillaris C5,C6
- F: abdukcia ramena
ventrálna flexia
dorzálna flexia

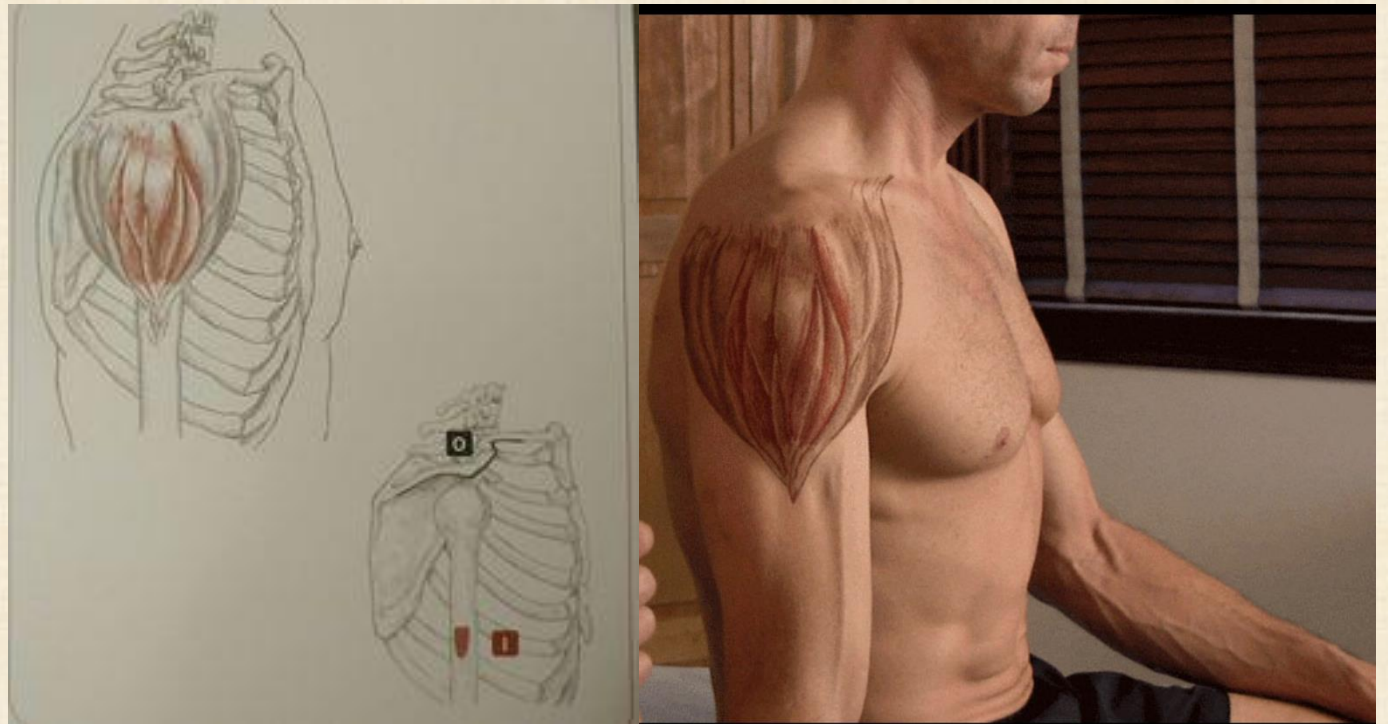

Svaly rotátorovej manžety

- M. Supraspinatus
- M. Infraspinatus
- M. Teres Minor
- M. Subscapularis



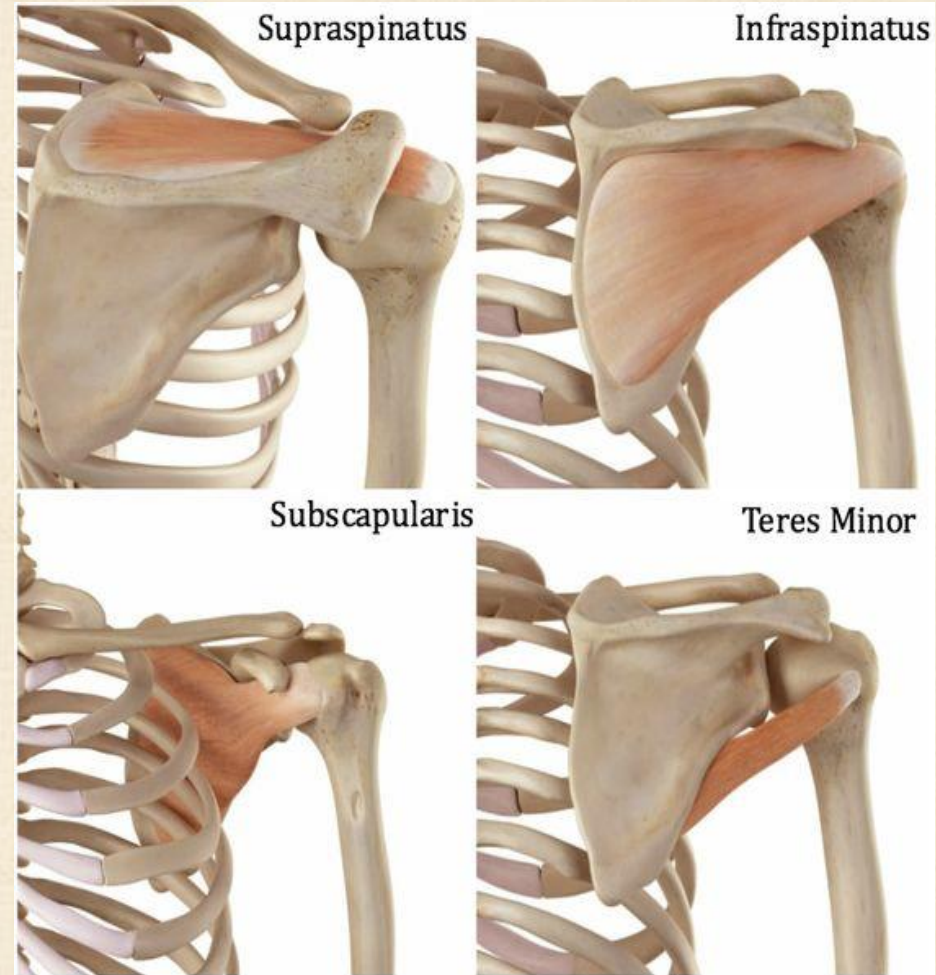

Úpony svalov rotátorovej manžety



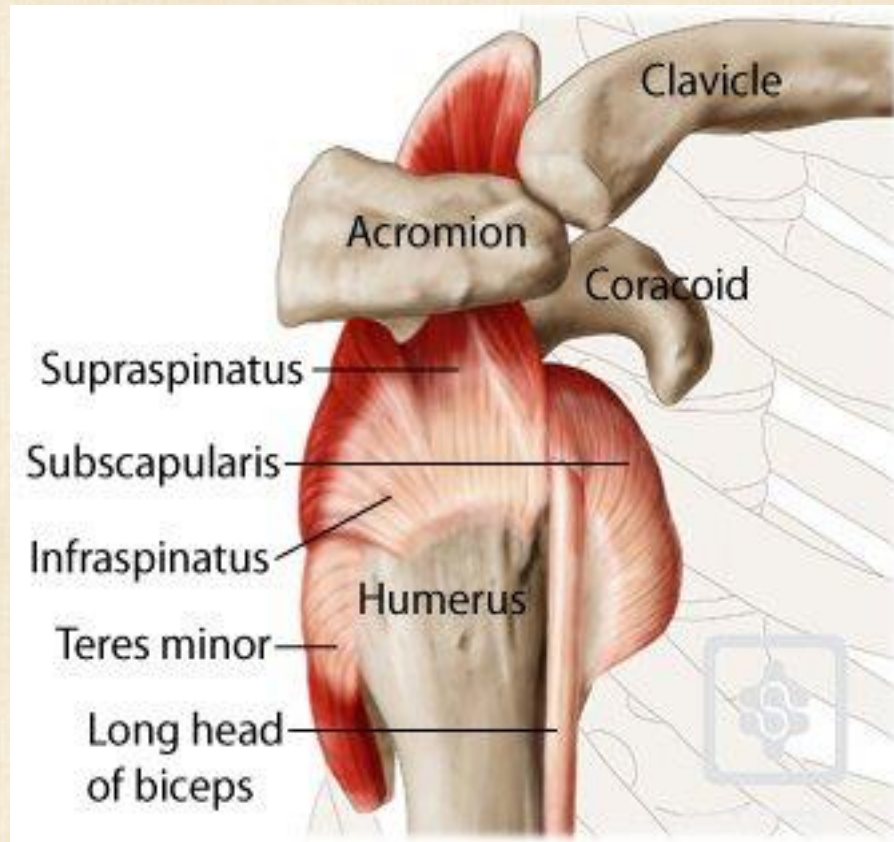

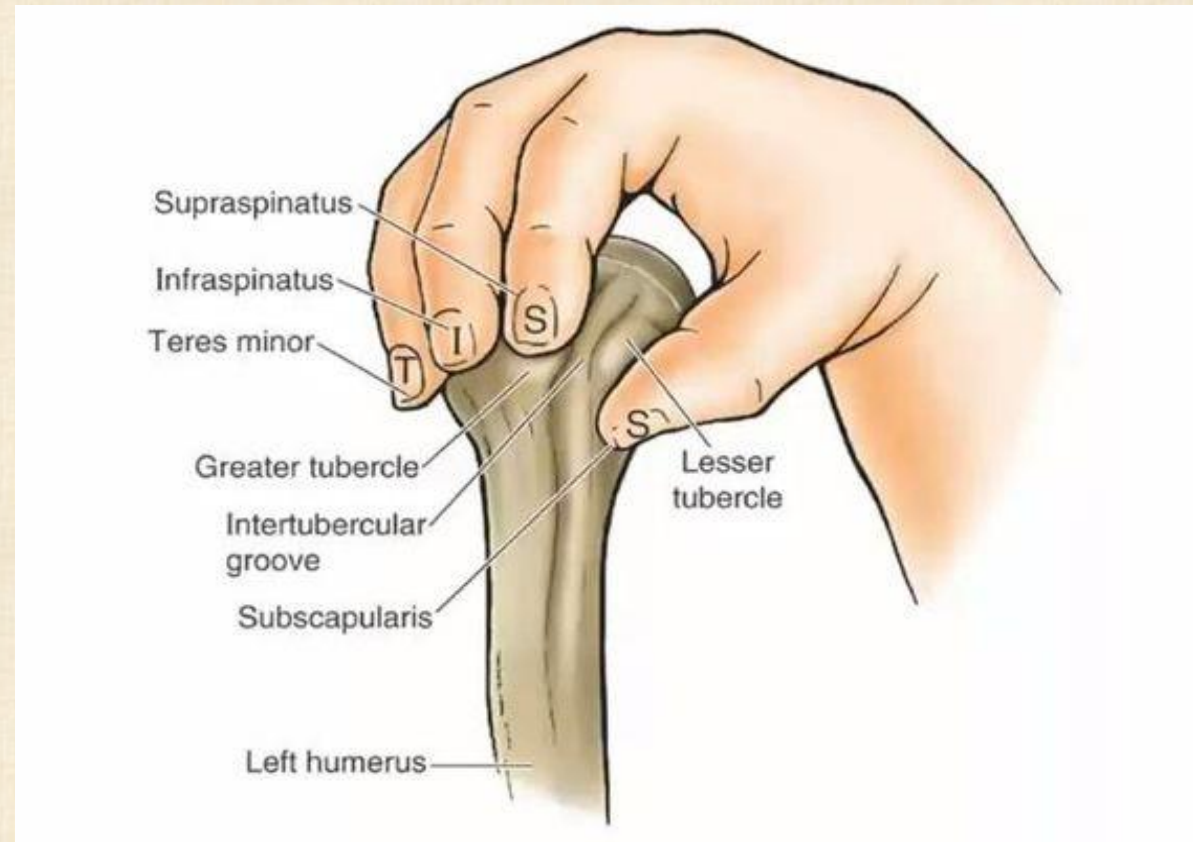

M. Supraspinatus

- O: fossa supraspinata scapulae
- Ú: tuberculum majus humeri
- I: nervus suprascapularis C5
- F: extrarotácia HK,
abdukcia ramena



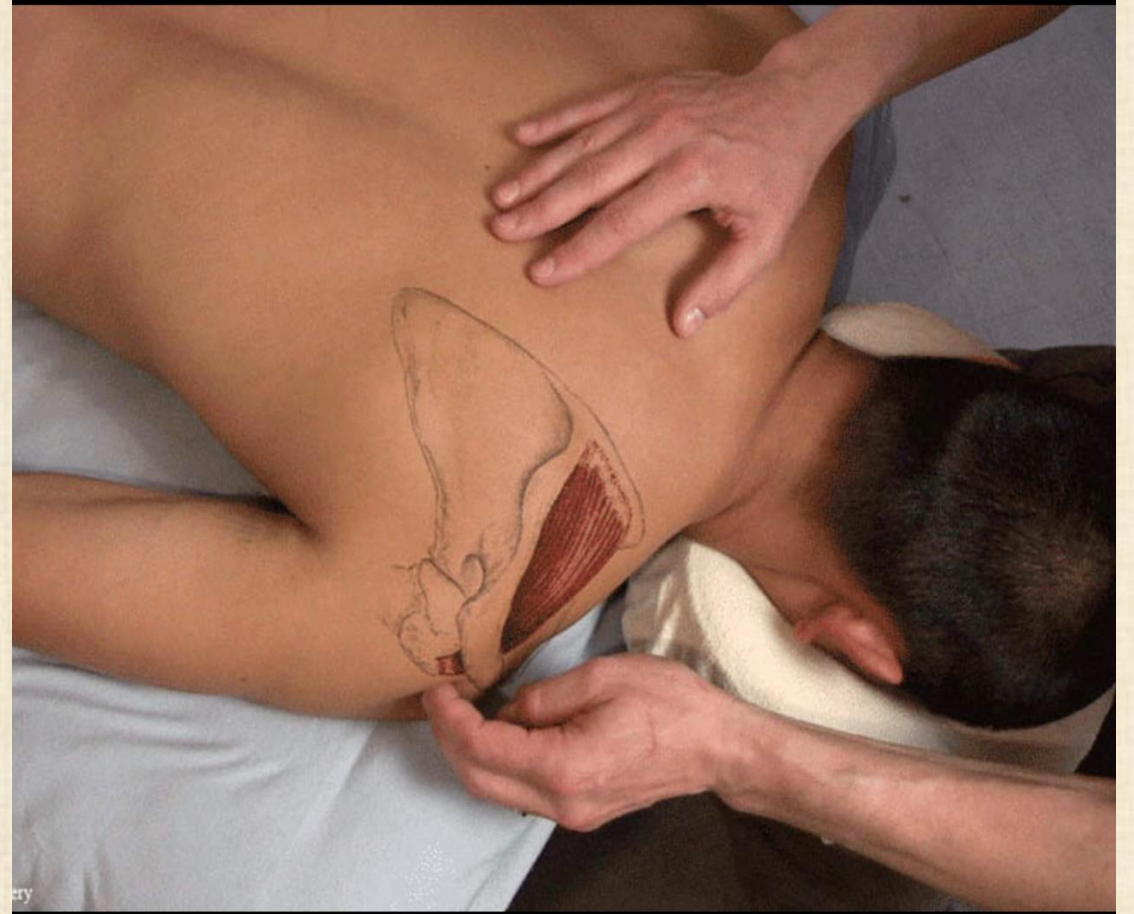

M. Infraspinatus

- O: fossa infraspinata scapulae
- Ú: tuberculum majus humeri
- I: nervus suprascapularis C5, C6
- F: addukcia ramena, extrarotácia, supinácia



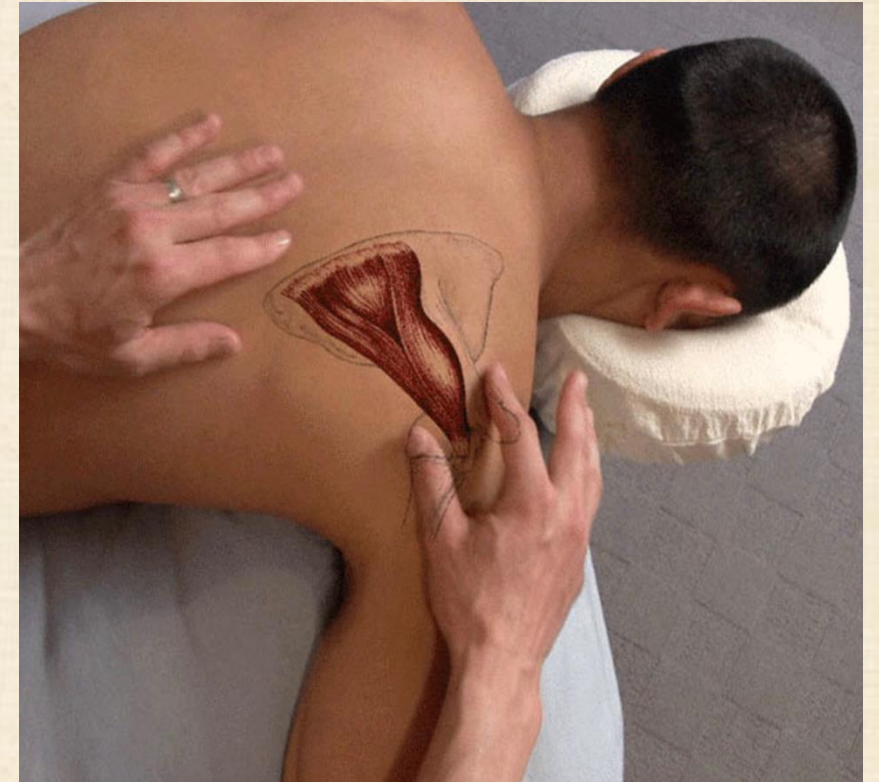

M. Subscapularis

- O: facies anterior scapulae
- Ú: tuberculum minus humeri
- I: nervus subscapularis C5, C6
- F: intrarotácia ramena



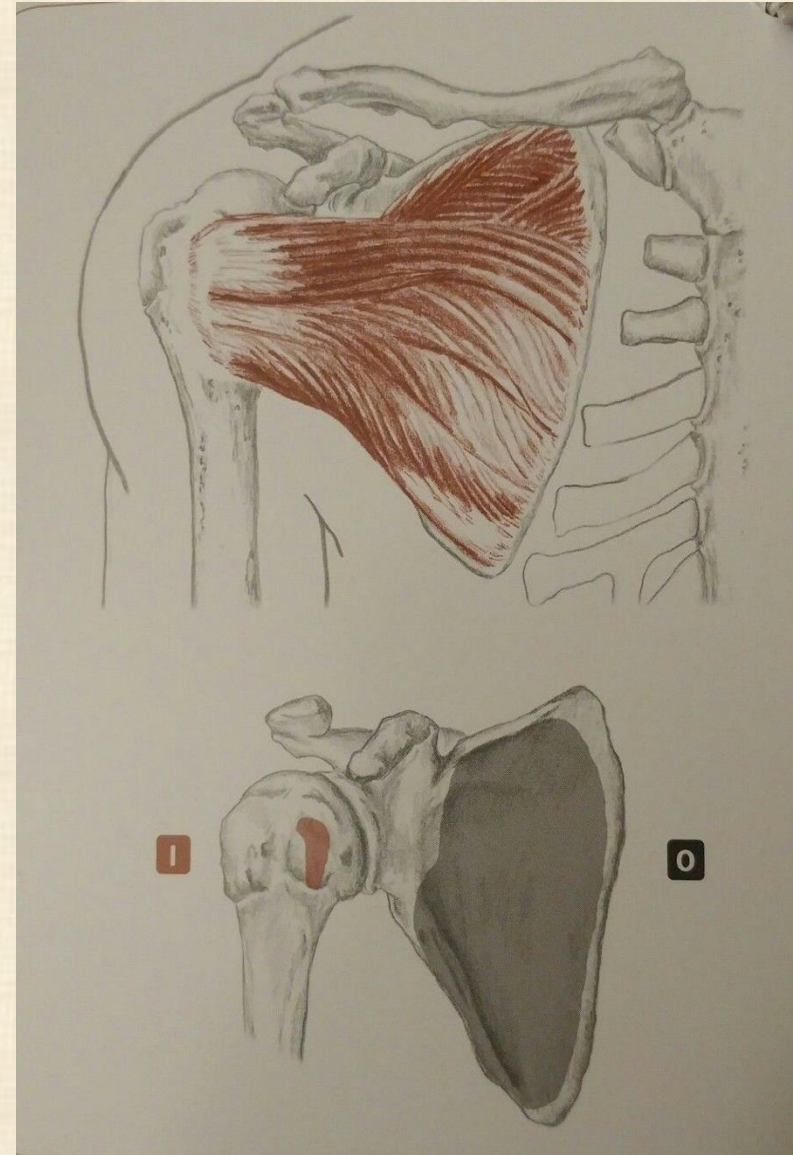

M. Teres minor

- O: margo lateralis scapulae
- Ú: tuberculum majus humeri
- I: nervus axillaris C5
- F: extrarotácia rk



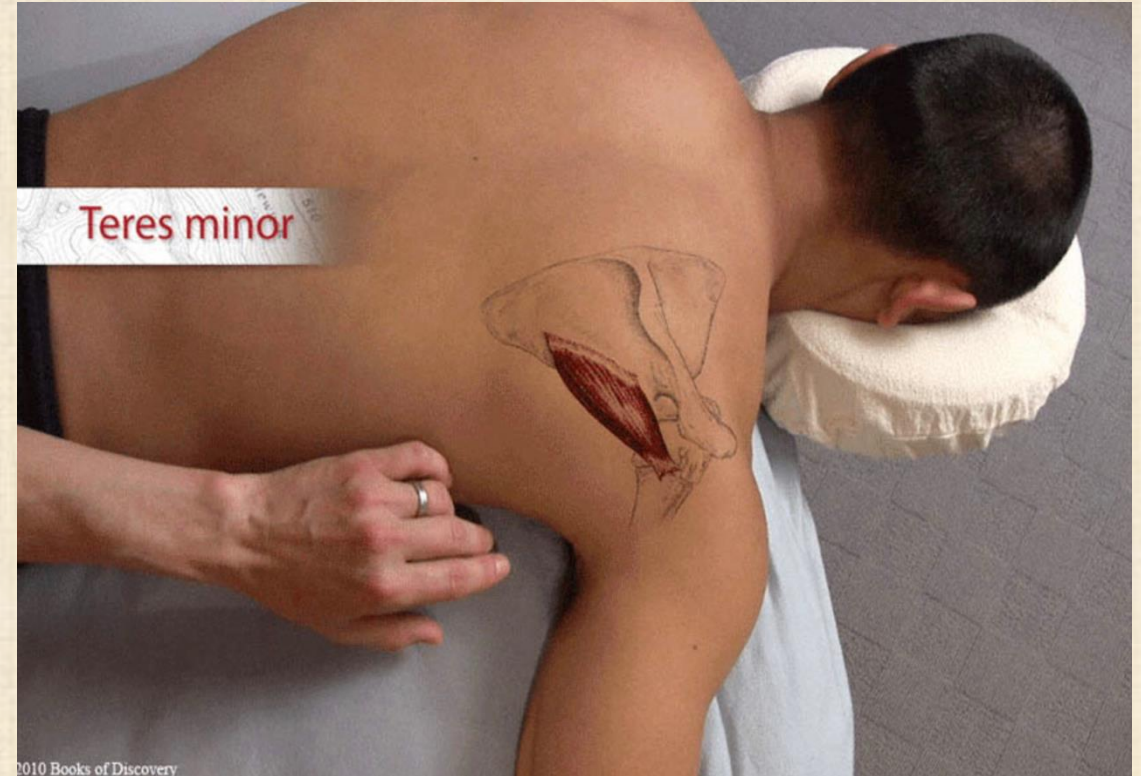

M . Teres major

- O: margo lateralis et angulus inferior scapulae
- Ú: crista tuberculi minoris
- I: nervus subscapularis C6
- F: intrarotácia ramena, addukcia

