Figure 5: Temporal Dynamics - Patient Anne (Age: inconnu)

a) Raw EEG - Channel F3 (patient Anne)



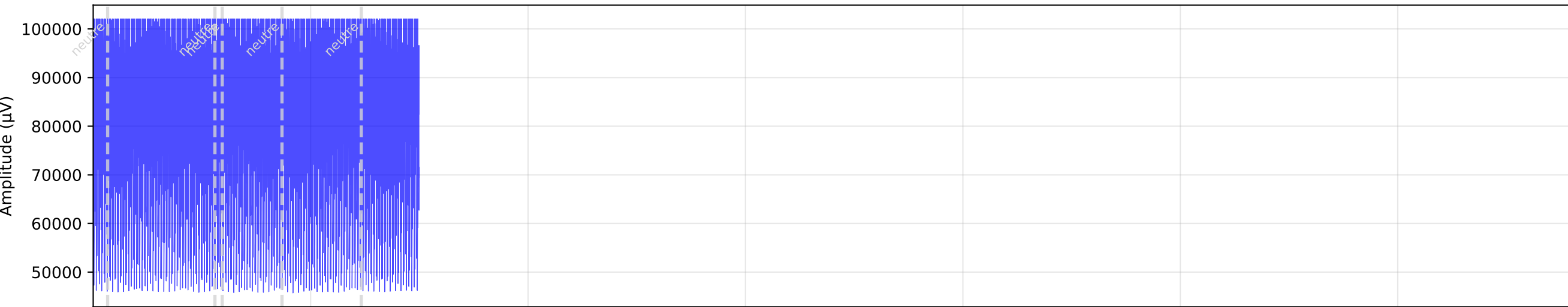

b) Filtered EEG (1-40 Hz)



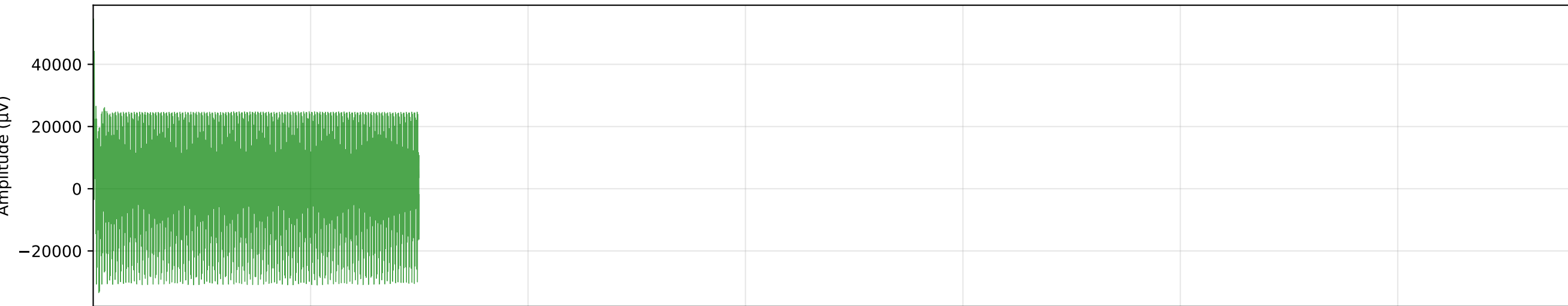

c) Annotation Timeline

