VisionCare Medical Center

AI-Assisted Retinal OCT Analysis Report

Report ID:	VCA-42
Generated:	2026-06-10 23:10:46
Scan Date:	2026-06-10

PATIENT INFORMATION

Patient Name:	rara
Patient ID:	PID-33
Doctor:	Dr. VisionCare AI

1. CHIEF COMPLAINT

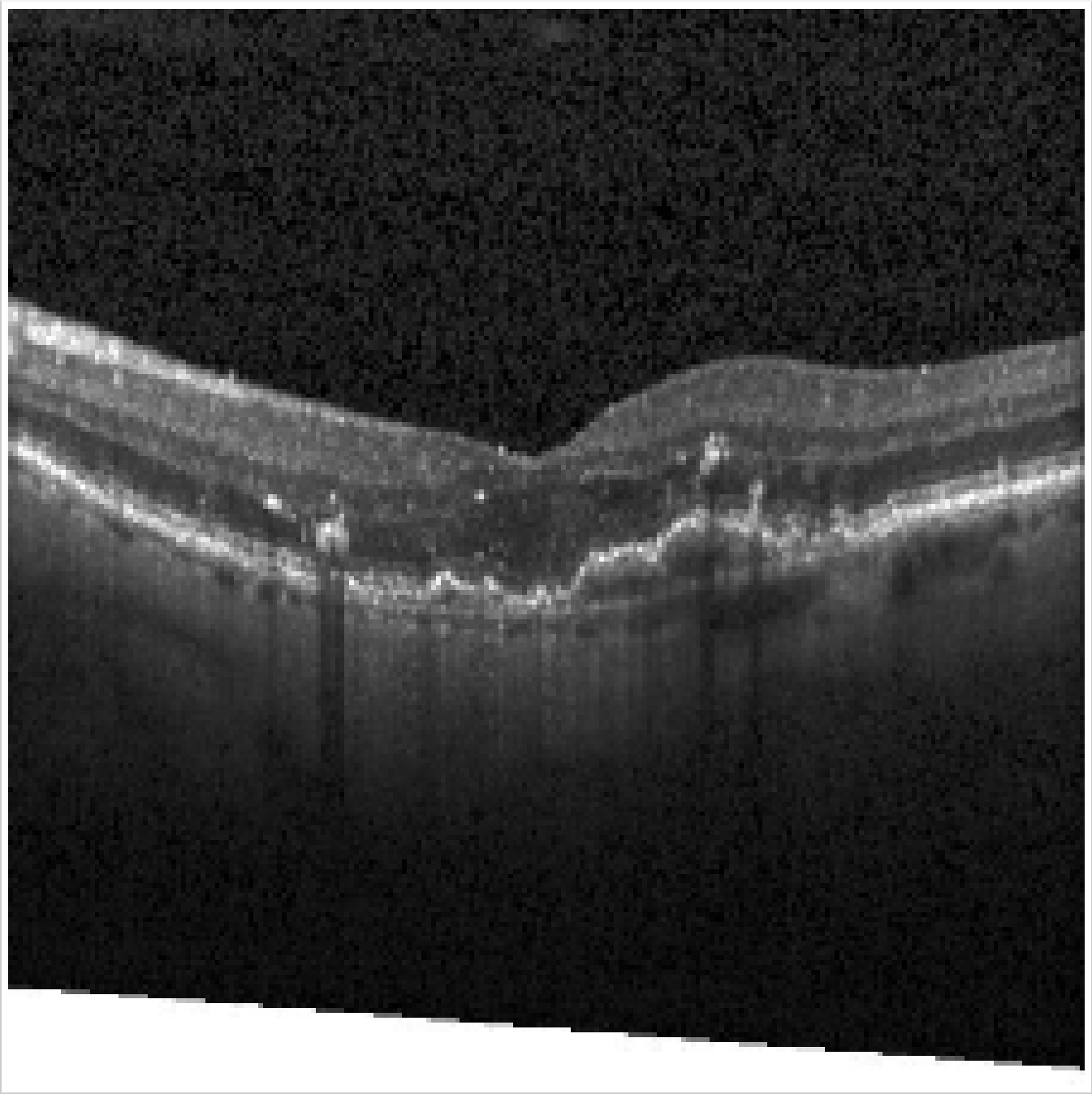
AI-assisted evaluation of retinal OCT scan for detection of Choroidal Neovascularization

2. PATIENT SYMPTOMS & HISTORY

- Visual symptoms to be reported by patient at examination
- Medical history to be reviewed with attending physician
- Current medications: As per medical records

SCAN IMAGES & ANALYSIS VISUALIZATIONS

Original Scan



3. OCT FINDINGS & DIAGNOSIS

Primary Diagnosis: Choroidal Neovascularization
Diagnostic Code: CNV
AI Confidence Level: 79.1%
Disease Stage: Severe

4. RETINAL LAYER ANALYSIS

Retinal Affected Area: 63.7%
Lesion Area: 70.21%
Fluid Accumulation: 29.52%
Abnormality Index: 98.66%

5. THICKNESS MAP & LAYER ANALYSIS

Automated segmentation analysis performed using deep learning:
- Inner Limiting Membrane (ILM): Analyzed
- Retinal Nerve Fiber Layer (RNFL): Analyzed
- Ganglion Cell Layer (GCL): Analyzed
- Inner Plexiform Layer (IPL): Analyzed
- Inner Nuclear Layer (INL): Analyzed
- Outer Plexiform Layer (OPL): Analyzed
- External Limiting Membrane (ELM): Analyzed
- Ellipsoid Zone (EZ): Analyzed
- Retinal Pigment Epithelium (RPE): Analyzed

6. IMPRESSION & DIAGNOSIS

Choroidal Neovascularization with severity grade: **Severe**
The AI analysis indicates choroidal neovascularization affecting approximately 63.7% of the retinal region.

7. SEVERITY GRADE & CLASSIFICATION

Severity Stage: Severe

8. RISK ASSESSMENT

Overall Risk Score: 100/100
Risk Level: **Critical**
Recommendation Priority: Follow physician guidelines based on risk assessment

9. LIFESTYLE RECOMMENDATIONS

- Avoid smoking completely
- Take antioxidant supplements as recommended by physician
- Maintain healthy blood pressure
- Eat dark leafy greens and omega-3 rich foods
- Protect eyes from bright sunlight

10. FOLLOW-UP PLAN & MONITORING

- Next appointment: 1 month
- Required imaging: Bi-weekly OCT and specialist evaluation
- Consult retinal specialist if vision changes occur
- Seek immediate care for sudden vision loss

11. CLINICAL DECISION SUPPORT (CDSS)

Warning: Choroidal Neovascularization (wet AMD) detected. Immediate referral to a vitreoretinal specialist is required. Strongly recommend anti-VEGF intravitreal injection therapy to prevent irreversible vision loss.

QR CODE & REPORT VERIFICATION

Report ID: VCA-42
Verification Code: 20260610 231046

MEDICAL DISCLAIMER

This report is generated through AI-assisted analysis of OCT imaging and is intended for informational purposes only. It should NOT be used as a substitute for professional medical diagnosis and treatment.

AI System: VisionCare | Date: 2026-06-10 23:10:46
Review and approval by licensed physician required