ERBB2 is consistently higher in invasive cancer regions

Patient-level medians; two-sided exact Wilcoxon signed-rank test
n = 8 patients; exact p = 0.0078

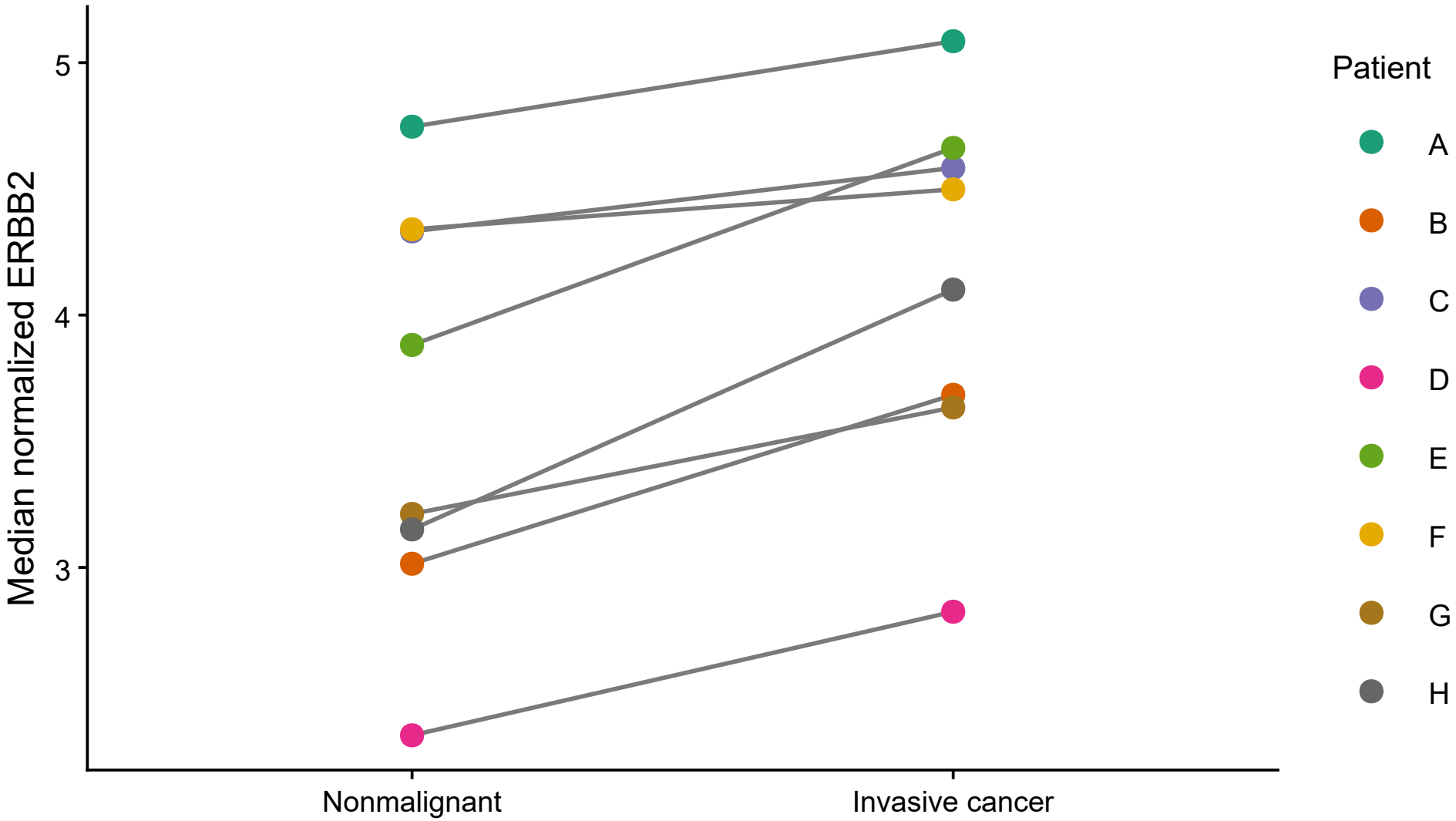

Nonmalignant pools adipose tissue, breast glands, connective tissue and immune infiltrate. Patient is the independent unit.