

Patient Information

Patient Name: Rajeev Malhotra

Date of Report: 2025-11-20

Patient Age: 45

MRI Scan Analysis

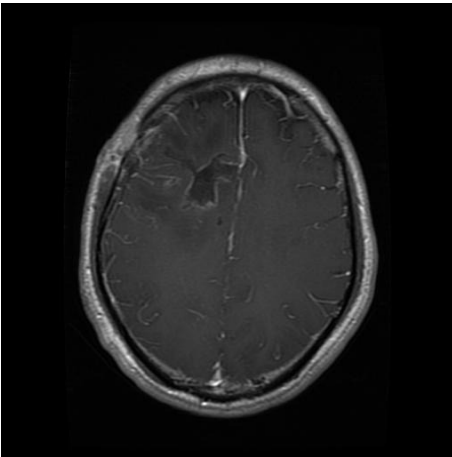

The image on the left represents the original MRI scan provided for analysis.

Preprocessing applied:

- Grayscale Conversion
- Noise Reduction
- Contrast Enhancement

Primary Prediction: GLIOMA

Confidence Score: 100.00%

Algorithm Consensus

