

SYMPWISE Report

Generated on March 14, 2026 at 11:59 AM

Patient Information

Patient Name:	Sympwise
Analysis Type:	Image Analysis
Analysis Date:	March 14, 2026 at 11:59 AM
Report Generated:	March 14, 2026 at 11:59 AM

Analyzed Image



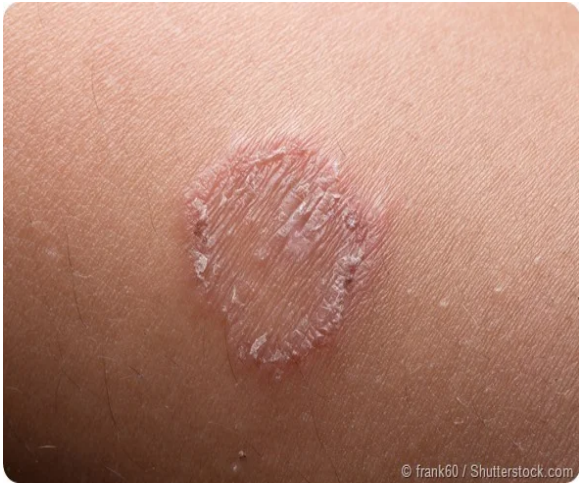

Visual Observations

- The image shows a circular, raised skin lesion with a clear border.
- The lesion appears to be red and inflamed with a scaly texture.
- The surrounding skin appears normal with no other visible lesions.

Possible Conditions

Rank	Condition	Probability	Description
1	Ringworm	80%	The circular shape and scaly texture are characteristic of ringworm, a common fungal infection.
2	Eczema	20%	The lesion's appearance could also suggest eczema, but the circular shape and clear border are less typical for eczema.

Recommended Next Steps

1. Schedule an appointment with a dermatologist.
2. Avoid sharing personal care items to prevent potential spread of infection.

Important Medical Disclaimer

This report is generated by an AI system for informational purposes only and should NOT be used as a substitute for professional medical advice, diagnosis, or treatment. Always seek the advice of qualified healthcare providers with any questions regarding a medical condition. Never disregard professional medical advice or delay seeking it because of information in this report. If you are experiencing a medical emergency, contact emergency services immediately.

Report ID: 2aa3fb4a-da12-47d9-a14c-57086153c85a | Generated: 2026-03-14 11:59:18