

SYMPWISE Report

Generated on February 14, 2026 at 12:54 AM

Patient Information

Patient Name:	pallavi p
Analysis Type:	Image Analysis
Analysis Date:	February 14, 2026 at 12:54 AM
Report Generated:	February 14, 2026 at 12:54 AM

Analyzed Image



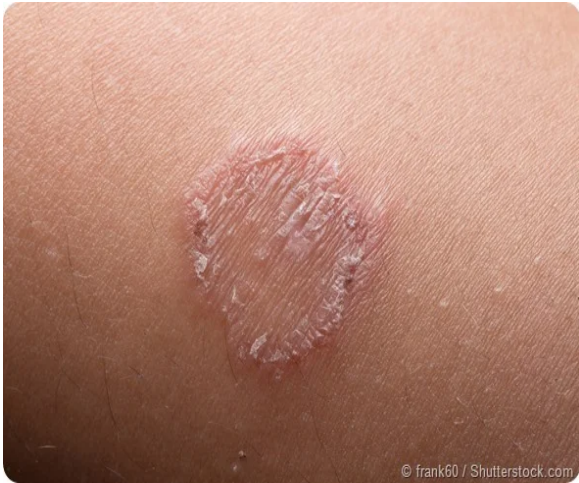

Visual Observations

- The image shows a circular, raised skin lesion with a clear border.
- The lesion appears to be red and inflamed with a scaly texture.
- The surrounding skin appears normal with no other visible lesions.

Possible Conditions

Rank	Condition	Probability	Description
1	Ringworm	80%	The circular shape and clear border of the lesion are characteristic of ringworm, a common fungal infection.
2	Eczema	20%	The lesion's redness and scaly texture could also suggest eczema, but the circular shape is less typical.

Recommended Next Steps

1. Schedule a doctor's appointment
2. Avoid sharing personal care items

Important Medical Disclaimer

This report is generated by an AI system for informational purposes only and should NOT be used as a substitute for professional medical advice, diagnosis, or treatment. Always seek the advice of qualified healthcare providers with any questions regarding a medical condition. Never disregard professional medical advice or delay seeking it because of information in this report. If you are experiencing a medical emergency, contact emergency services immediately.

Report ID: a7b2ccad-7dbb-460a-adaa-911493a9235b | Generated: 2026-02-14 00:54:52