

SYMPWISE Report

Generated on March 14, 2026 at 01:40 PM

Patient Information

Patient Name:	Ayush Saysikmal
Analysis Type:	Image Analysis
Analysis Date:	March 14, 2026 at 01:40 PM
Report Generated:	March 14, 2026 at 01:40 PM

Analyzed Image



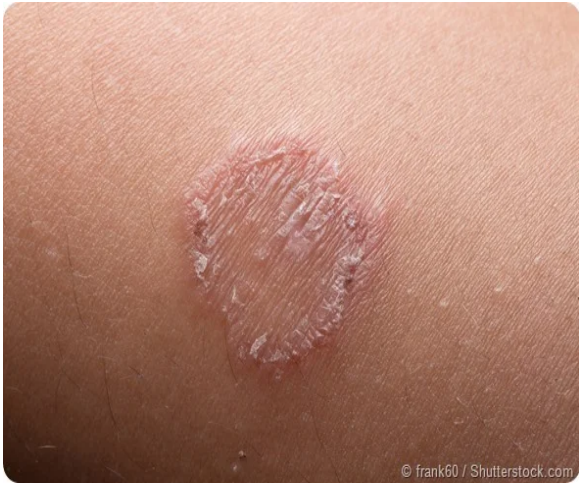

Visual Observations

- The image shows a circular, well-defined skin lesion with a raised border and a lighter center.
- The lesion appears to be approximately 1-2 cm in diameter.
- The skin surrounding the lesion is normal in color and texture.
- The lesion has a scaly appearance, particularly at the edges.

Possible Conditions

Rank	Condition	Probability	Description
1	Ringworm (Tinea corporis)	80%	The circular shape, raised border, and scaly appearance are characteristic of ringworm, a common fungal infection of the skin.

2	Eczema (Atopic dermatitis)	15%	The lesion's appearance could also suggest eczema, but the well-defined circular shape and raised border are less typical for eczema.
3	Psoriasis	5%	While psoriasis can present with scaly lesions, the circular shape and raised border in this image are more suggestive of ringworm.

Recommended Next Steps

1. Schedule an appointment with a dermatologist for further evaluation.
2. Consider over-the-counter antifungal treatments if ringworm is suspected.

Important Medical Disclaimer

This report is generated by an AI system for informational purposes only and should NOT be used as a substitute for professional medical advice, diagnosis, or treatment. Always seek the advice of qualified healthcare providers with any questions regarding a medical condition. Never disregard professional medical advice or delay seeking it because of information in this report. If you are experiencing a medical emergency, contact emergency services immediately.