

Aarogya Sathi Report

Generated on February 13, 2026 at 08:25 PM

Patient Information

Patient Name:	group
Analysis Type:	Image Analysis
Analysis Date:	February 13, 2026 at 02:55 PM
Report Generated:	February 13, 2026 at 08:25 PM

Analyzed Image



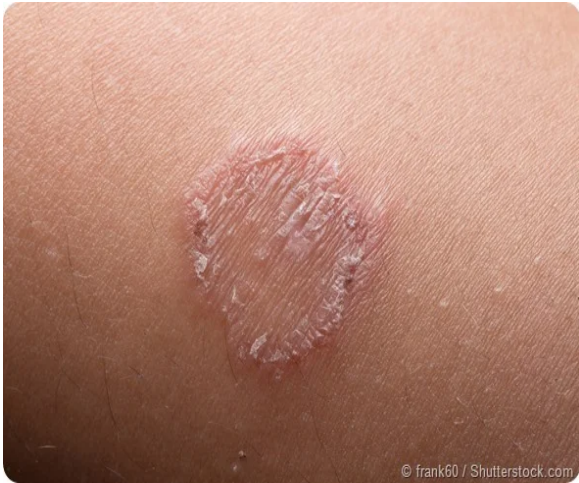

Visual Observations

- The image shows a circular skin lesion with a clear border.
- The lesion appears to be raised and has a scaly texture.
- The surrounding skin appears normal.

Possible Conditions

Rank	Condition	Probability	Description
1	Ringworm	80%	The circular shape and scaly texture are characteristic of ringworm, a common fungal infection.
2	Eczema	20%	The lesion's appearance could also suggest eczema, but the circular shape and clear border are less typical.

Recommended Next Steps

1. Schedule an appointment with a dermatologist.
2. Avoid sharing personal care items to prevent potential spread.

Important Medical Disclaimer

This report is generated by an AI system for informational purposes only and should NOT be used as a substitute for professional medical advice, diagnosis, or treatment. Always seek the advice of qualified healthcare providers with any questions regarding a medical condition. Never disregard professional medical advice or delay seeking it because of information in this report. If you are experiencing a medical emergency, contact emergency services immediately.

Report ID: c7b08a92-a3b2-488d-91b8-5f647d1af296 | Generated: 2026-02-13 20:25:54