32 The electron micrograph shows a longitudinal section through a blood vessel.



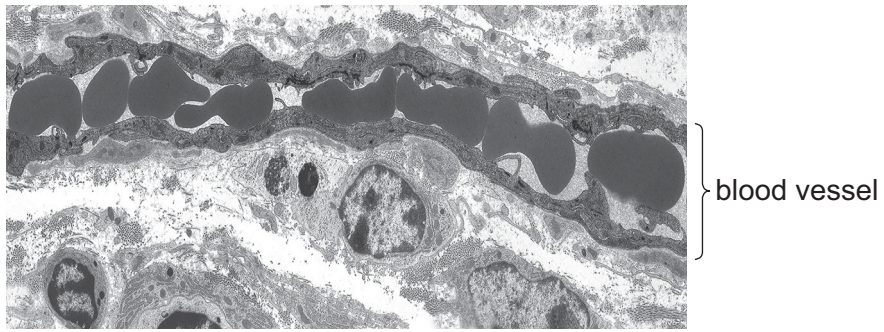

Which type of blood vessel is shown?

- A** arteriole
- B** capillary
- C** vein
- D** venule