29 Plan diagrams of two blood vessels are shown.



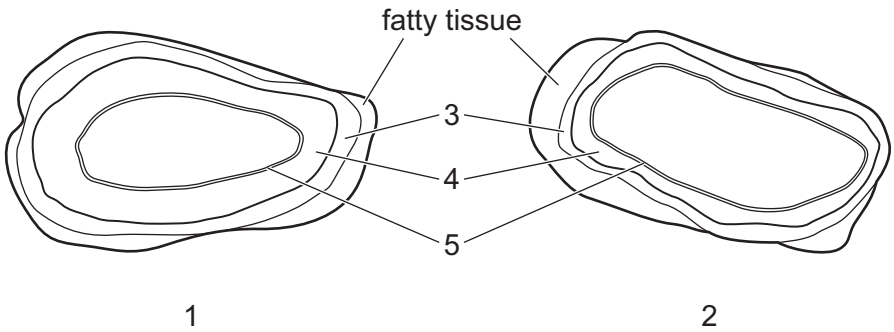

Which labels are correct?

	1	2	3	4	5
A	aorta	vena cava	elastic fibres	smooth muscle	epithelium
B	artery	vein	collagen fibres	smooth muscle and elastic tissue	endothelium
C	vein	artery	collagen fibres	elastic fibres	squamous cells
D	coronary artery	coronary vein	elastic fibres	smooth muscle and elastic tissue	epithelium