- 30** The photomicrograph shows a section through a structure found in mammals viewed using a light microscope.



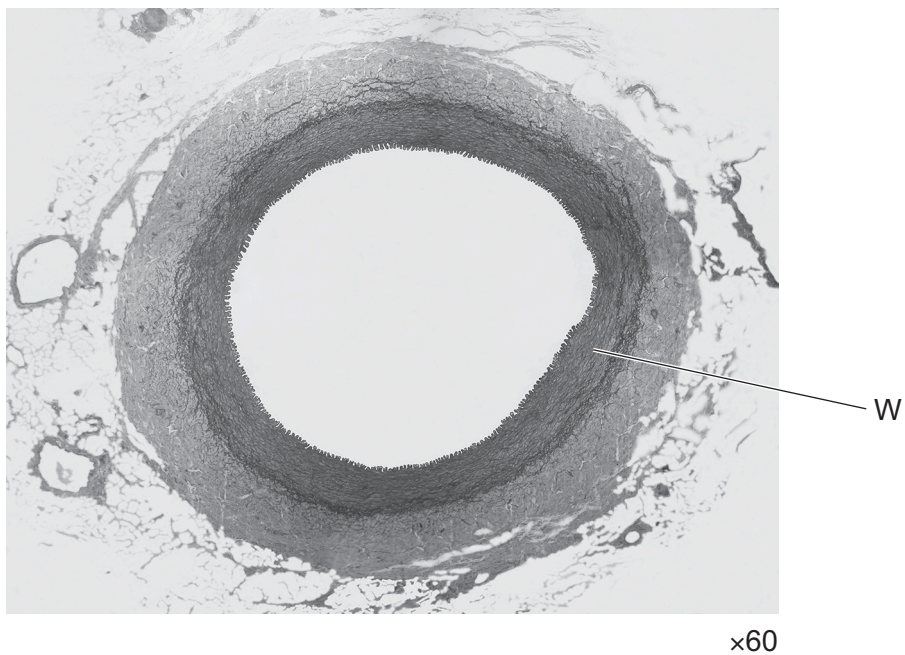

What are the main components of layer W?

- A** collagen fibres only
- B** elastic fibres and collagen fibres
- C** smooth muscle and elastic fibres
- D** squamous epithelial cells forming an endothelium