30 The photograph shows an external view of the front of a mammalian heart.



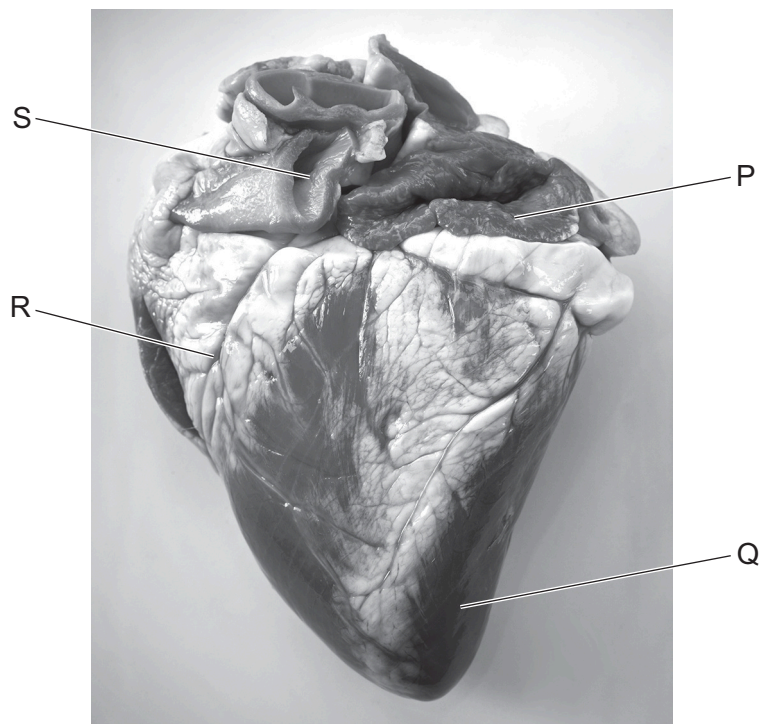

Which row identifies the position of the structures labelled P, Q, R and S?

	P	Q	R	S
A	left atrium	cardiac muscle	Purkyne tissue	pulmonary vein
B	left atrium	left ventricle	coronary artery	vena cava
C	right atrium	cardiac muscle	Purkyne tissue	aorta
D	right atrium	right ventricle	coronary artery	pulmonary artery