

3 Fig. 3.1 is a photomicrograph of a section through lung tissue.

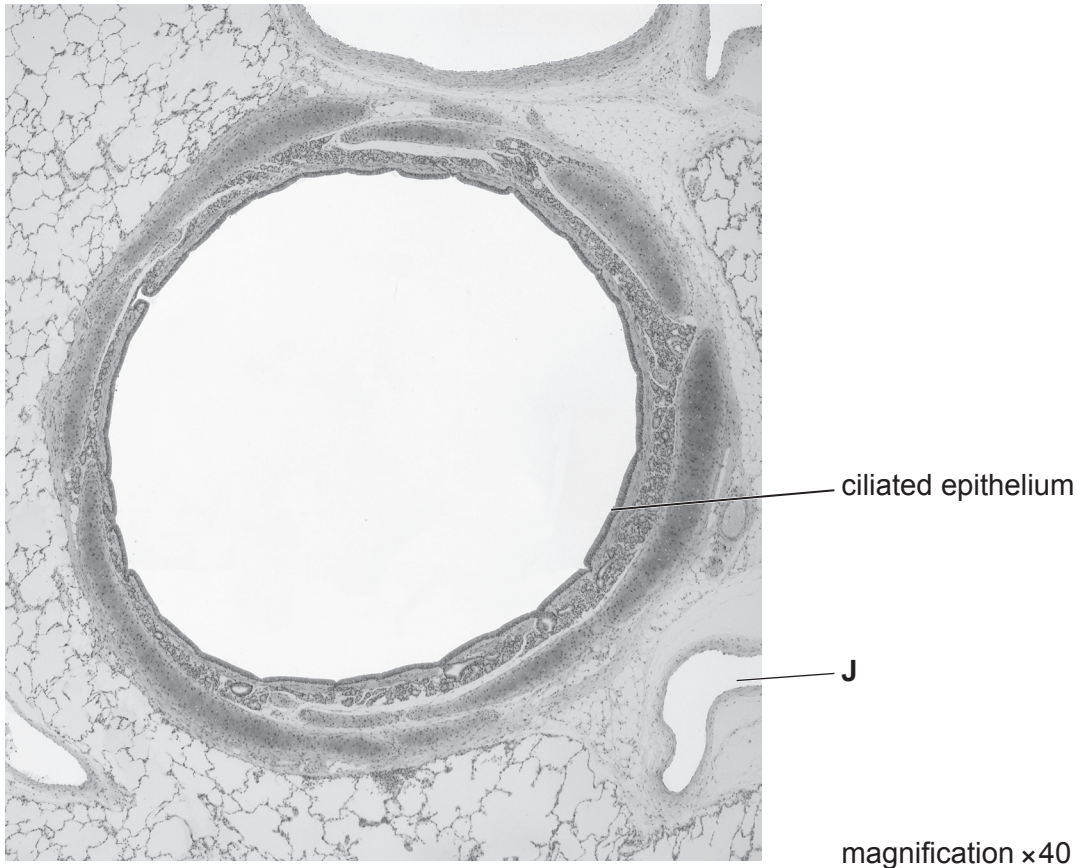

Fig. 3.1

(a) State the feature visible in Fig. 3.1 that identifies the structure in the centre of the image as the bronchus **and** list other visible features that help to confirm this identification.

feature to identify the bronchus

.....

.....

other features

.....

.....

.....

.....

.....

.....

(b) Identify the structure labelled **J** in Fig. 3.1.

State the evidence visible in Fig. 3.1 that supports your answer.

.....

.....

.....

.....

.....

.....

[2]

(c) The ciliated epithelium labelled in Fig. 3.1 consists of goblet cells and ciliated epithelial cells.

Outline how goblet cells and cilia work together to maintain healthy lung tissue.

.....

.....

.....

.....

.....

.....

[2]

[Total: 7]