31 The photomicrograph shows a section through a tissue with an artery.



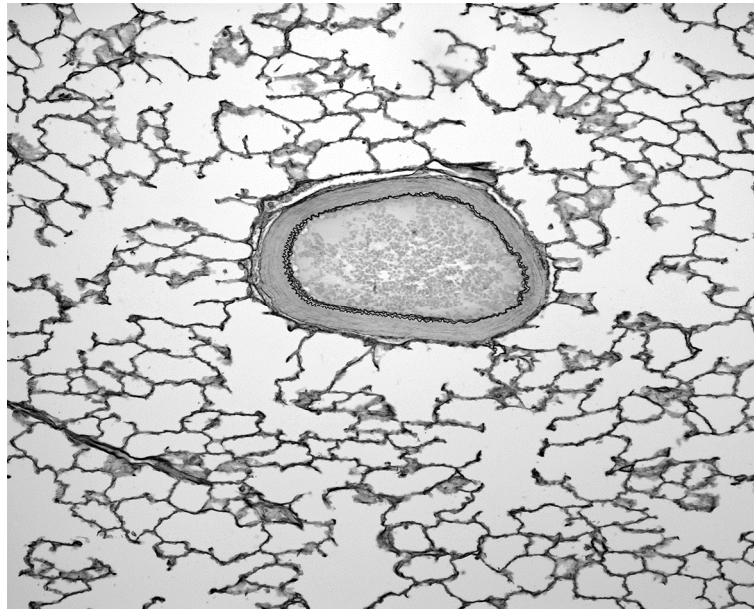

Which row correctly shows the type of artery and whether the blood inside the artery is oxygenated or deoxygenated?

	type of artery	blood
A	muscular	deoxygenated
B	muscular	oxygenated
C	elastic	deoxygenated
D	elastic	oxygenated