Automatic detection in XRay Chest image

Name			
SIP		Session	



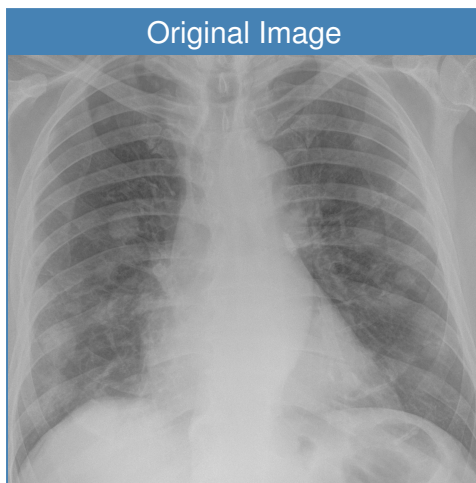

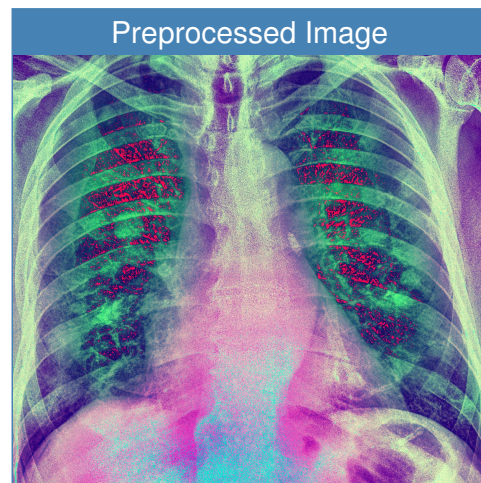

Findings probabilities

Nodule with 74.74%

Pseudonodule with 54.40%

Lung_Metastasis with 57.29%

Bone_Metastasis with 53.24%

Nodule



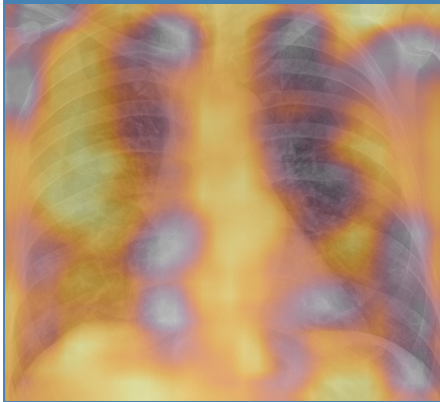

Pseudonodule



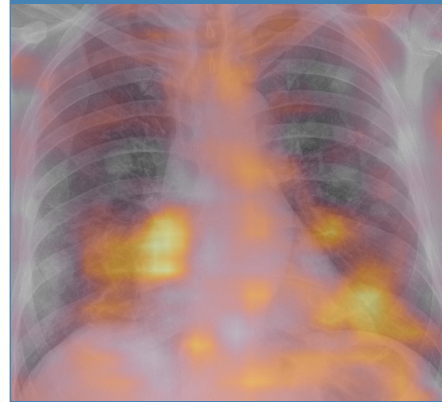

Lung_Metastasis



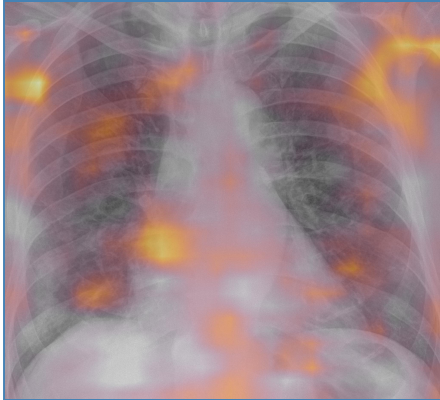

Bone_Metastasis

