

Automatic detection in XRay Chest image

Name			
SIP		Session	

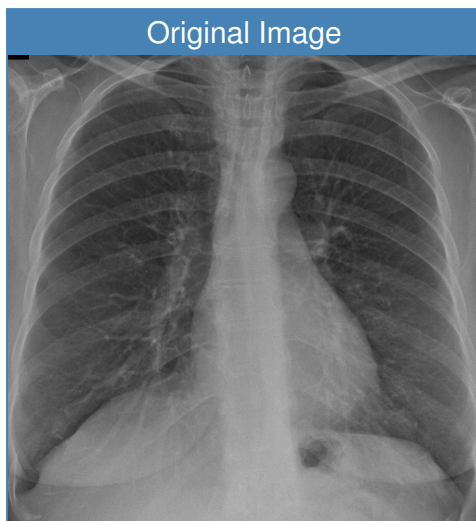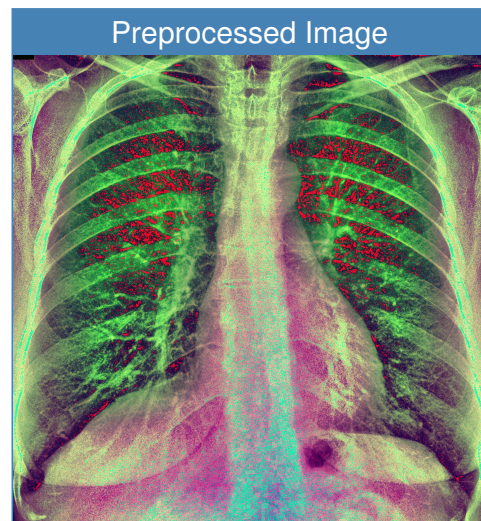

Normal

Abnormal



Findings probabilities

Nodule with 10.58%

Pseudonodule with 41.98%

Lung_Metastasis with 10.35%

Bone_Metastasis with 49.81%

Nodule

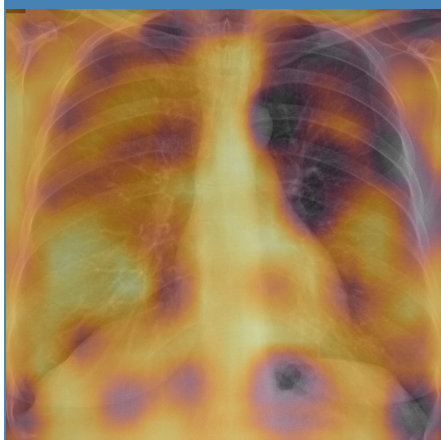

Pseudonodule

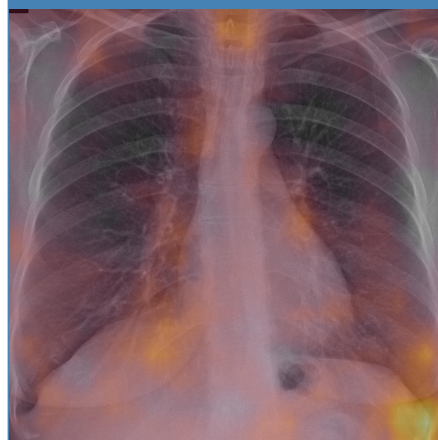

Lung_Metastasis

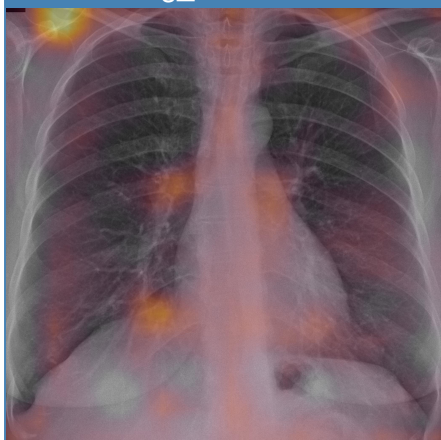

Bone_Metastasis

