(a) Client 0's specialty — actinic, basal, benign keratosis, nevi



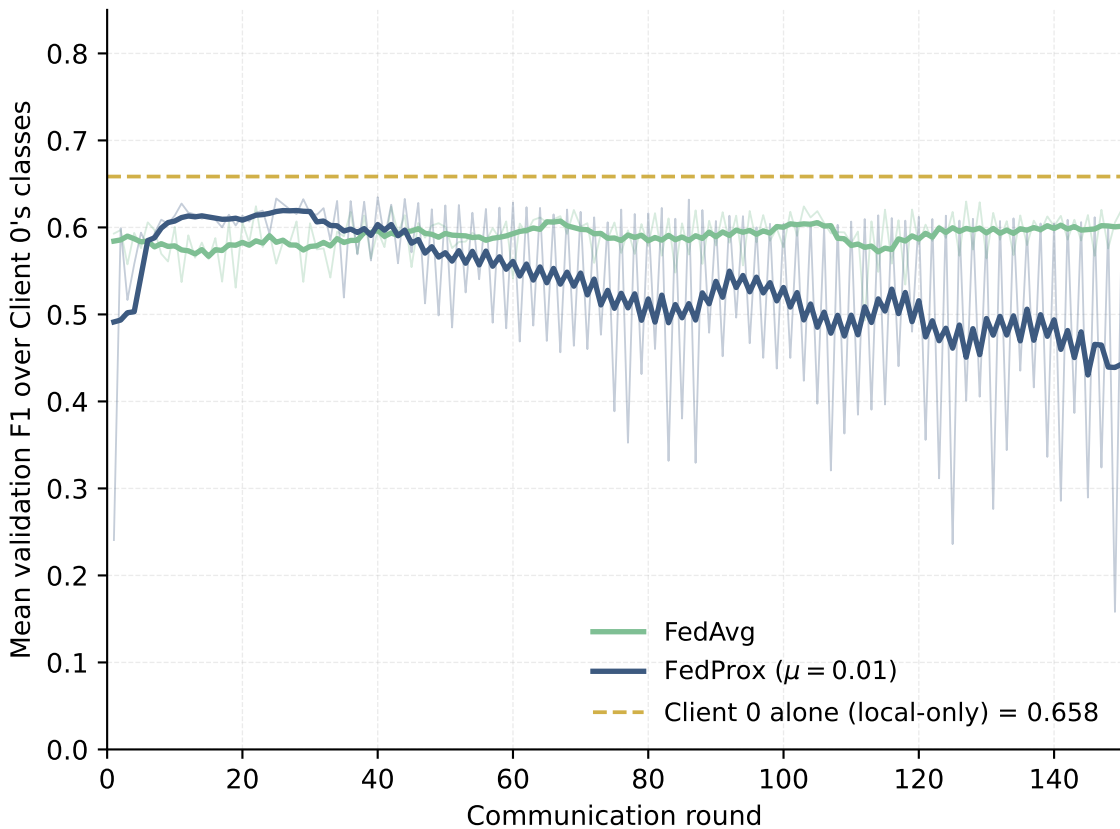

(b) Client 1's specialty (rare) — dermatofibroma, melanoma, vascular

