Actinic
keratoses



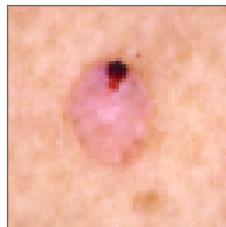

Basal cell
carcinoma



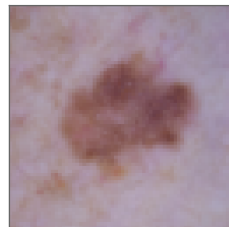

Benign
keratosis



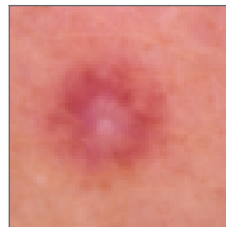

Dermato-
fibroma



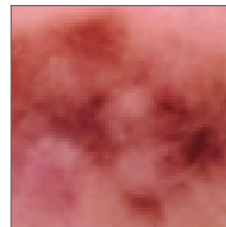

Melanoma



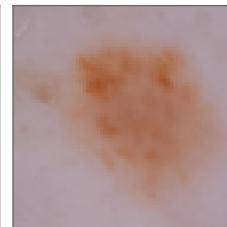

Melanocytic
nevi



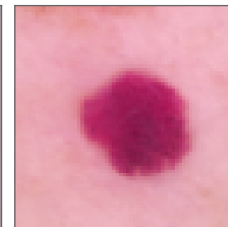

Vascular
lesions

