Radial artery

Bicep muscle

Ultrasound



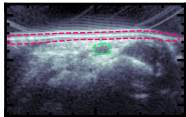

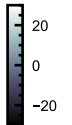

Photoacoustic



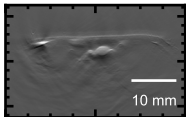

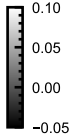

Artery

Skin surface

Subcutaneous fat

Muscle