

Aspiration of squames

n

Aspiration of meconium

n

Bronchopneumonia

n

Pneumonitis

n



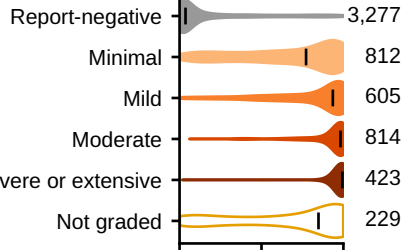

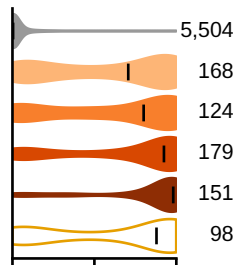

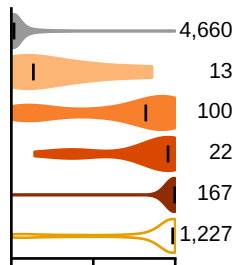

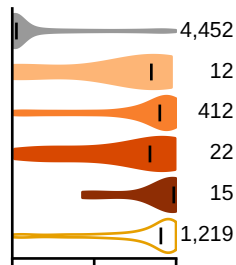

Hyaline membranes

n

Steatosis

n

Hemozoin pigment

n



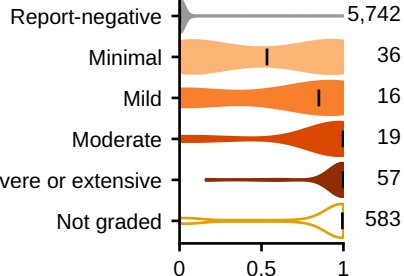

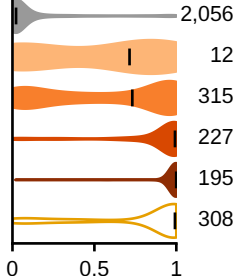

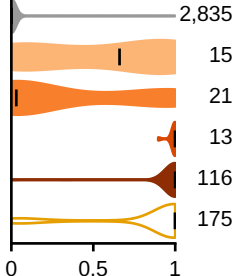

Model score

Model score

Model score